

ISSN 1220-8841 (Print)
ISSN 2344-4959 (Online)

ROMANIAN
NEUROSURGERY

Vol. XXXVIII | No. 1

March 2024

Neurofibroma of C2 root.
A series of cases

Marcel Sincari,
André Fernando Nunes,
Gabriel Pina,
Mark-Daniel Sincari

DOI: 10.33962/roneuro-2024-005



Neurofibroma of C2 root. A series of cases

Marcel Sincari¹, André Fernando Nunes², Gabriel Pina³,
Mark-Daniel Sincari⁴

¹ Neurosurgery Department, Centro Hospitalar Tondela-Viseu,
PORTUGAL

² Neurosurgery Department, Hospital Prenda, Luanda, ANGOLA

³ Orthopaedics Department, Centro Hospitalar Tondela Viseu,
PORTUGAL

⁴ Faculty of Medicine of University of Coimbra, PORTUGAL

ABSTRACT

Background: Intra and extradural neurofibromas of C2 root is a challenging pathology, usually with indolent evolution, that is why the onset symptoms are neurologic deficit just like upper cervical myelopathy symptoms and explains the late diagnosis of giant tumours with severe spinal cord compression with involvement and distortion of great vessels anatomy. These facts make surgeries more difficult. The follow-up of this type of surgery must be very close because CSF fistula can often occur.

Case description: The present article reports a series of three cases of neurofibromas, two of them are giant dumbbell-shaped C2 neurofibromas and the third one is a case of neurofibromatosis type 1 of C2 roots bilaterally, C3 root unilateral with unusual postoperative course. Dural reconstruction was necessary in all cases.

Conclusions: The patients in this series were very symptomatic with good recovery. The surgical procedures were challenging, total tumour removal was possible, and the reconstruction of dural defects was needed in all cases. In the case of NF1, the postoperative period was practically just the follow-up of complications and addressing them. This fact stresses the importance of meticulous preoperative planning and close follow-up. Postoperative quality of life was better than preoperative in all the cases. The purpose of the surgical treatment is the decompression of the spinal cord, tumour removal and prophylaxis of CSF fistula by closing the dural defects. Overall, the surgical C2 root neurofibromas resection is a safe procedure and is associated with good clinical outcomes.

INTRODUCTION

Neurofibromas arise mainly from the C2 root [5,3]. C2 neurofibromas can grow to a large size while remaining asymptomatic and extend via the intervertebral foramina to achieve a dumbbell shape [5,3]. C2 neurofibroma has specific characteristics, such as multiplicity, a dumbbell shape, a relationship with the vertebral artery and particular associated surgical problems [5,3,8,13]. Peripheral nerve sheath

Keywords
neurofibroma,
C2 root,
dumbbell-shaped tumour



Corresponding author:
Marcel Sincari

Centro Hospitalar Tondela-Viseu.,
Portugal

sincari1973@gmail.com

Copyright and usage. This is an Open Access article, distributed under the terms of the Creative Commons Attribution Non-Commercial No Derivatives License (<https://creativecommons.org/licenses/by-nc-nd/4.0/>) which permits non-commercial re-use, distribution, and reproduction in any medium, provided the original work is unaltered and is properly cited.

The written permission of the Romanian Society of Neurosurgery must be obtained for commercial re-use or in order to create a derivative work.

ISSN online 2344-4959
© Romanian Society of
Neurosurgery



First published
March 2024 by
London Academic Publishing
www.lapub.co.uk

tumors arising from the second cervical nerve root are relatively common and constitute approximately 15% of all spinal peripheral nerve sheath tumors [5]. Neurofibromas account for about 2-5% of all primary spinal tumors [9,10,2], including neurofibromatosis type 1 (NF1, Von Recklinghausen's disease) [11]. Neurofibromas have a high prevalence at the C2 level in patients with and without NF1. [5,1,4,7,12].

SURGICAL PROCEDURE

The posterior approach was selected in all patients, using a midline incision, exposing occiput, C1, C2, C3 posterior elements. A C1 laminectomy and C2 hemilaminectomy was performed and extended laterally to expose the tumor and the dural tube. The posterior dural wall of the tumor was coagulated and incised, and intra tumoral debulking was performed. The dura was cut in a T shape, longitudinal and the perpendicular incision to the tumor side. The involved C2 root was resected together with the tumor, avoiding vascular structures. The venous bleeding was the main sources of hemorrhage during surgery: careful coagulation and the use of hemostatic foam associated with gentle compression reduces the bleeding. Reconstruction of dural defect was performed if needed. Fixations and fusions were not necessary.

According to Atul Goel, C2 neurinomas arise in the region of the C2 ganglion, and despite the fact that some achieve a large size, they remain confined within the dura. Radical tumor resection can be achieved by working within the layers of the dural cover. Bone removal and opening of spinal dura for tumor exposure and resection can be avoided [6]. Unfortunately, in our cases it was not possible, we considered dural opening safer and we recommend the nuchal ligament as good plastic material for dural reconstruction. Each patient has sufficient size of ligament, it is easy to choose a good layer, and it is strong and resistant, there are no difficulty to suture it.

CASE 1

42 years old man, presented with spastic tetra paresis at the admission time, but still maintaining autonomy (Karnofsky 80). First sign was right hand weakness, rapidly progressing to other limbs. No history of previous diseases, no smoking. MRI revealed severe spinal cord compression by dumbbell-shaped extramedullary, intra, extradural tumor (Figure 1 A). For preoperative planning and in order to study the vascular anatomy, contrast enhanced CT scan was performed, that showed impingement of VA upwards (Figure 1 B). The patient was selected for removal of the tumor through median posterior approach, as described previously. At the end of the surgery, the reconstruction of the dural defect was performed. As material for reconstruction was used the nuchal ligament,

previously harvested during the approach. Postoperative period was uneventful, with excellent neurological and functional recovery. Pathologic anatomy was neurofibroma grade I (WHO), Three-year postoperative MRI confirmed no sign of residual tumor, right C2 root amputation, slight intramedullary T2 hypersignal.



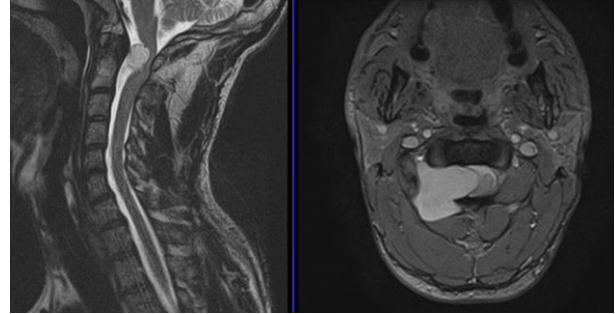

A: Preoperative MRI revealing severe spinal cord compression by dumbbell-shaped extramedullary, intra, extradural tumor.



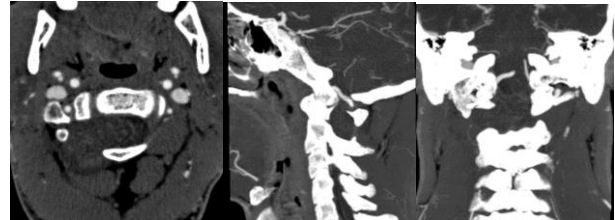

B: Contrast enhanced CT scan, revealing right C1-C2 foramina enlargement and relationship with vertebral artery.



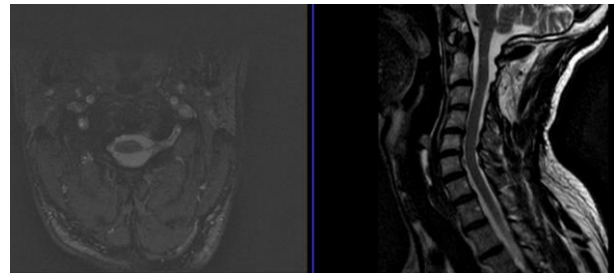

C: Postoperative MRI, identifying good spine cord decompression, right C2 root amputation, slight intramedullary hypersignal.

Figure 1. Right sided dumbbell-shaped neurofibroma of the right C2 root.

CASE 2

31 years old African man with a two-week history of paresthesia of inferior limbs with rapid progression to tetra paresis and subsequent inferior paraplegia (Karnofsky 50). CT scan revealed right-sided, dumbbell-shaped C2 root tumor with severe spine cord compression. He was operated on, the tumor

was removed totally through posterior medial approach as well, the tumor was growing from C2 root, at the end of the surgery also a dural reconstruction was needed. The patient's postoperative recovery was good, the only sequel remained is right hand proximal weakness, still recovering. Postoperative CT scan excluded local complication.

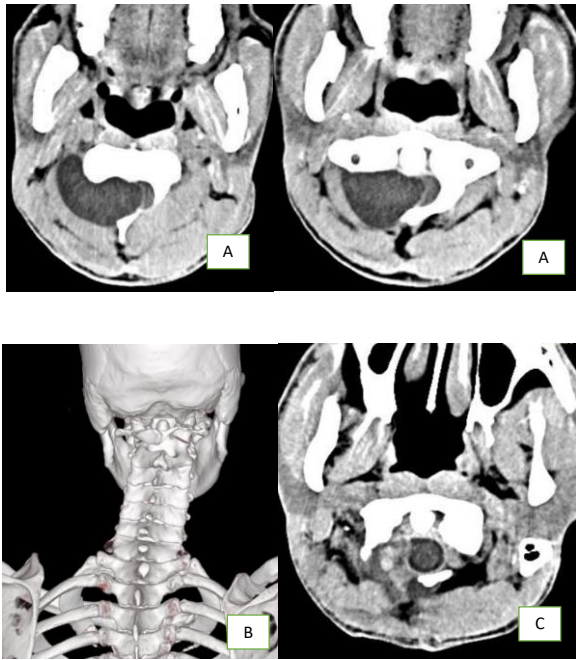

Figure 2. A. Preoperative CT scan; B. CT scan reconstruction revealing C1 and C2 lamina erosion C. Postoperative CT scan.

CASE 3

34 years old lady, with NF1 diagnosed since the age of 18 years, admitted because of unstable gait (Karnofsky 80). MRI revealed bilateral C2 roots tumors with severe bilateral compression of the spinal cord, spinal cord is squeezed in between C2 bilateral tumors and C3 root left sided tumor (Figure 3 A). She was operated, it was performed removal of tumors with extra, intradural growth through posterior approach through C2 laminectomy with subsequent dural reconstruction also with nuchal ligament harvested during the approach. In the postoperative period she developed a huge, tense, subaponeurotic CSF collection (Figure 2 B), solved only after inserting de ventriculoperitoneal shunt with the use of navigation, because of small ventricles (Figure 3 C). Two years after the neurofibroma removal she was bothered by neck pain and fixed position in anterior flexion of the

head. X-Ray, MRI diagnosed post laminectomy regional kyphosis C2-C3 with anterior luxation. She was operated: circumferential arthrodesis (ACDF C3-C4, C4-C5, posterior mass lateral fixation C2-C6 on the right side, C2, C3, C5, C6 on the left side) with good recovery and pain relief (Figure 3 D). Three years after she started to be bothered by upper limb paresthesia and MRI revealed initial cervical syringomyelia. One year later her gait was progressively more unstable and MRI showed significant syringomyelia progression (Figure 3 E) and next surgery was performed: siringopleural shunt insertion trough upper thoracic laminectomy Th1, Th2 and unilateral intralaminar fixation C7-Th3 was performed at the end of the surgery (Figure 3 F). The decision to fix C7-Th3 with intralaminar unilateral screws was dictated by previous experience with cervical instability and weak muscles of the patient. The postoperative period was uneventful, the gait improved significantly.

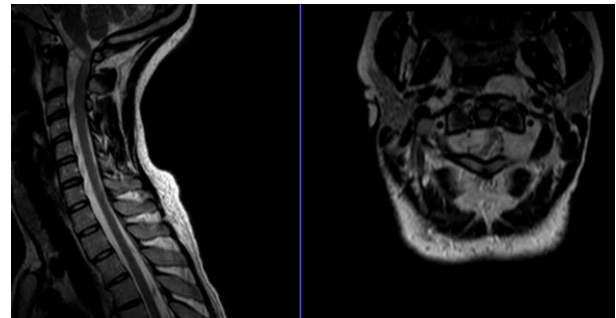

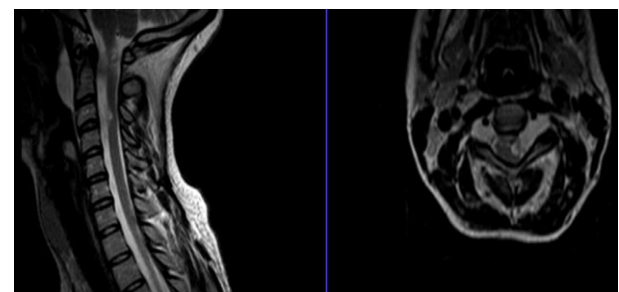

A: MRI revealing bilateral C2 root tumor with severe bilateral spine cord compression and C3 unilateral tumor.

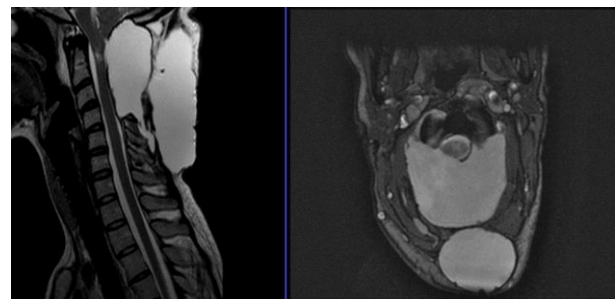

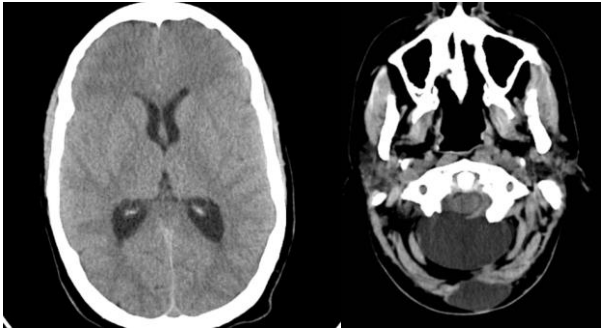

B: MRI and CT scan showing huge, postoperative pseudomeningocele, no signs of hydrocephalus, no signs of residual tumors.



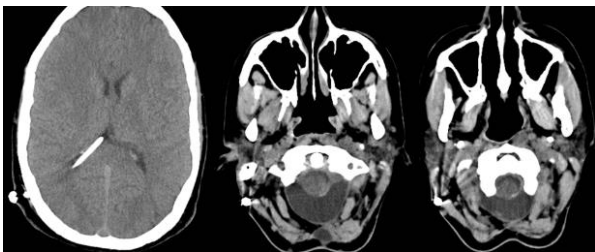

C: Serial CT scan after ventriculoperitoneal shunting, meningocele diminished on serial CT scan.



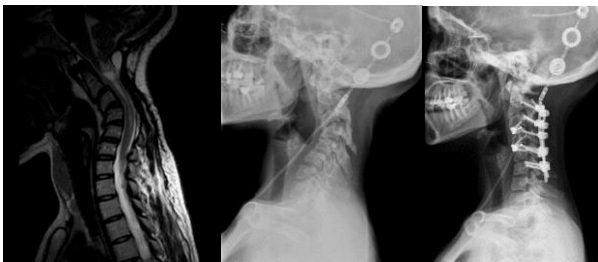

D: MRI revealing upper cervical post laminectomy regional kyphosis, syringomyelia, no signs of meningocele. X-Ray before and after 360-degree arthrodesis.



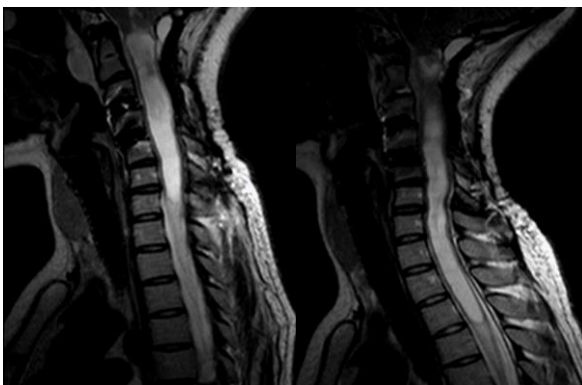

E: Serial MRI with 1-year time difference, showing syringomyelia progression to upper thoracic spine cord.



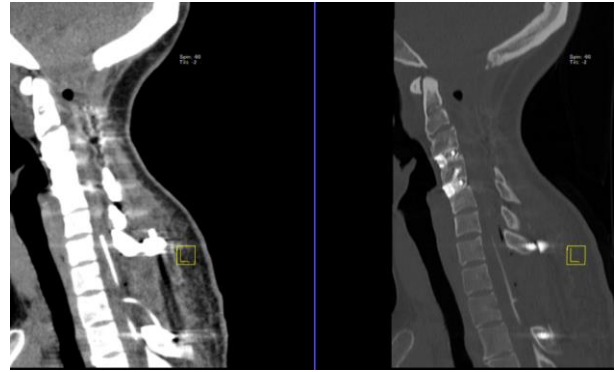

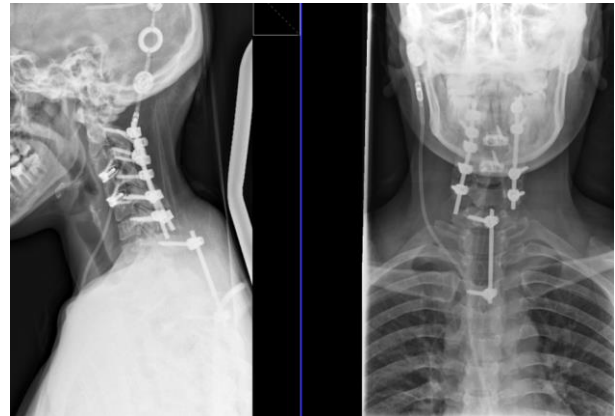

F: CT scan, X-Ray after syringopleural shunting

CONCLUSION

The patients in this series were very symptomatic with good recovery. The surgical procedures were challenging, total tumor removal was possible, the reconstruction of dural defects was needed in all cases. In the case of NF1, the postoperative period was practically just the follow up of complications and addressing them. This fact stresses the importance of meticulous preoperative planning and close follow up. Postoperative quality of life was better than preoperative in all the cases. The purpose of the surgical treatment is the decompression of the spinal cord, tumor removal and prophylaxis of CSF fistula by closing the dural defects. Over all, the surgical C2 root neurofibromas resection is a safe procedure and associated with good clinical outcomes.

Abbreviations

- NF1: neurofibromatosis type 1;
- WHO: World Health Organization;
- VA: vertebral artery;
- CSF: cerebral spinal fluid;
- ACDF: anterior cervical decompression and fusion.

REFERENCES

1. Abe J, Takami T, Naito K, Yamagata T, Arima H, Ohata K: Surgical management of solitary nerve sheath tumors of the cervical spine: a retrospective case analysis based on tumor location and extension. *Neurol Med Chir (Tokyo)* 54:924-929, 2014
2. Campian J, Gutmann DH: CNS tumors in neurofibromatosis. *J Clin Oncol.* 2017, 35:2378-85.10.1200/JCO.2016.71.7199
3. El-Sissy M.H., Mahmoud M., C2 root nerve sheath tumors management, *Acta Neurochir. (Wien)* 155 (5) (2013) 779-784.
4. El-Sissy MH, Mahmoud M: C2 root nerve sheath tumors management. *Acta Neurochir (Wien)* 155:779-784, 2013
5. Goel A., Muzumdar D., Nadkarni T., Desai K., Dange N., Chagla A., Retrospective analysis of peripheral nerve sheath tumors of the second cervical nerve root in 60 surgically treated patients, *J. Neurosurg. Spine* 8 (2) (2008) 129-134.
6. Goel Atul, Kaswa Amol, Shah Abhidha, Rai Survendra, Gore Sandeep, Dharurkar Pralhad. Extraspinal-Interdural Surgical Approach for C2 Neurinomas-Report of an Experience with 50 Cases. *World Neurosurg.* (2018) 110:575-582.
<http://dx.doi.org/10.1016/j.wneu.2017.08.191>
7. Leonard JR, Ferner RE, Thomas N, Gutmann DH: Cervical cord compression from plexiform neurofibromas in neurofibromatosis 1. *J Neurol Neurosurg Psychiatry* 78:1404-1406, 2007
8. Maurya P., Singh K., Sharma V., C1 and C2 nerve sheath tumors: analysis of 32 cases, *Neurol. India* 57 (1) (2009) 31-35.
9. North K: Neurofibromatosis type 1. *Am J Med Gene.* 2000, 97:119-27. 10.1002/1096-8628(200022)97:23C119::AID-AJMG33E3.0.CO;2-3
10. Ruggieri M, Polizzi A, Spalice A, et al.: The natural history of spinal neurofibromatosis: a critical review of clinical and genetic features. *Clin Genet.* 2015, 87:401-10. 10.1111/cge.12498
11. Sadeh M, Farhat H (July 24, 2022) Severe High Cervical Cord Compression Due to Large Bilateral Neurofibromas in a Patient with Neurofibromatosis Type 1: A Case Report and Review of Literature. *Cureus* 14(7): e27211. DOI 10.7759/cureus.27211
12. Taleb FS, Guha A, Arnold PM, Fehlings MG, Massicotte EM: Surgical management of cervical spine manifestations of neurofibromatosis Type 1: long-term clinical and radiological follow-up in 22 cases. *J Neurosurg Spine* 14:356-366, 2011
13. Zuowei Wanga, Xingwen Wanga, Hao Wua, Zan Chena, Qingguo Yuanb, Fengzeng Jian, C2 dumbbell-shaped peripheral nerve sheath tumors: Surgical management and relationship with venous structures. *Clinical Neurology and Neurosurgery*, 151 (2016) 96-101.