eISSN 2279-7483
https://www.pagepressjournals.org/index.php/vl/index

Veins and Lymphatics 2025 [online ahead of print]

To cite this article:
Lorenzo Ciofani, Ilaria Massi, Giulia Baldazzi, et al. Electrochemical sclerotherapy with bleomycin for the treatment of low-flow vascular malformations: a comprehensive review. Veins and Lymphatics. 2025;14:13764. doi:10.4081/vl.2025.13764

Electrochemical sclerotherapy with bleomycin for the treatment of low-flow vascular malformations: a comprehensive review

Lorenzo Ciofani, Ilaria Massi, Giulia Baldazzi, Nunzia Antonacci, Mirko Tessari

Department of Translational Medicine, School of Vascular Surgery, University of Ferrara; Program of Vascular Disease, University Hospital of Ferrara, Italy

Correspondence: Lorenzo Ciofani, Department of Translational Medicine, School of Vascular Surgery, University of Ferrara, Sant'Anna University Hospital, via Aldo Moro 8, 44124 Ferrara, Italy.
E-mail: lorenzociofani95@gmail.com

Key words: vascular malformations, bleomycin, electrochemical sclerotherapy.

Contributions: CL, MI, TM, conception and design; CL, MI, BG, AN, TM, data analysis and interpretation; CL, MI, BG, AN, data collection; CL, MI, manuscript writing; CL, MI, BG, AN, TM critical revision. All the authors have read and approved the final version of the manuscript, and agreed to be held accountable for all aspects of the work.

Conflict of interest: the authors declare no potential conflict of interest.

Funding: none.

Ethics approval and consent to participate: not applicable.

Informed consent: not applicable.

Patient's consent for publication: not applicable.

Availability of data and materials: all data generated or analyzed during this study are included in this published article.

Abstract

Low-Flow Vascular Malformations (LFVMs) are a diverse group of abnormal vascular lesions characterized by slow blood flow that can involve veins, capillaries, or lymphatic vessels. These malformations, often diagnosed in childhood, may present with varying symptoms, including chronic pain, functional impairment, cosmetic deformities, and life-threatening complications. Electrochemical Sclerotherapy With Bleomycin (BEST) has emerged as a promising treatment. This technique combines bleomycin, a chemotherapeutic agent with sclerosing properties, with electrical pulses to enhance the drug's tissue penetration and targeting, thereby improving the efficacy of sclerotherapy. BEST has demonstrated significant success in treating venous, lymphatic, and capillary malformations, offering a minimally invasive option with fewer complications than conventional therapies like ethanol sclerotherapy or surgical excision. Recent studies have shown that BEST results in substantial lesion size reduction and symptom improvement, with reduced treatment duration and fewer side effects.

Furthermore, electroporation allows for a reduction in the bleomycin dose, minimizing the risk of systemic toxicity. The safety and effectiveness of BEST, also certified by its decades of use in oncology, make it a safe and valuable tool in managing challenging LFVM cases.

Given the variability in the extent and location of the pathologies treated the reported results should be interpreted with caution. Ongoing research and clinical trials will further establish BEST's role as a first-line treatment for vascular malformations, potentially revolutionizing the therapeutic landscape for these complex conditions.

Introduction

Vascular anomalies encompass a wide range of clinical and pathological characteristics. In 1982, Mulliken and Glowacki classified these anomalies into two main categories: tumors, which are true vasoproliferative neoplasms, and malformations, which result from defects in vascular development without endothelial cell proliferation.[1]

Building upon this foundational work, the International Society for the Study of Vascular Anomalies (ISSVA) introduced a comprehensive classification system, most recently updated in 2018. This classification is widely recognized and utilized for standardizing the diagnosis and management of vascular anomalies.[2]

Vascular Malformations (VMs) are further categorized based on the types of vessels involved and can also be differentiated by their flow characteristics.[3-7]

Low-Flow Vascular Malformations (LFVMs) are a heterogeneous group of abnormal vascular lesions characterized by slow blood flow, and they can involve veins, capillaries, or lymphatic vessels.[8-11] These malformations often present during childhood and, clinically, can manifest as a range of conditions, from asymptomatic lesions to those causing significant functional impairment, chronic pain, cosmetic deformities, ulcerations, or life-threatening complications (such as recurrent infections, thrombosis, and hemorrhagic complications).[12-14] In addition to the clinical complications,

the psychological impact of such malformations is non-negligible, especially in children and adolescents.

Treatment options for LFVMs have historically been limited and often suboptimal, particularly in cases where traditional surgical interventions are impractical due to the location or size of the malformation.

Electrochemical Sclerotherapy With Bleomycin (BEST) is a recent innovation in the treatment of these malformations. This technique combines the use of bleomycin, a chemotherapeutic agent with sclerosing properties, with electrical current to enhance the efficacy of the sclerosing agent. The synergistic effect of electrosclerosis with bleomycin is believed to improve tissue penetration and provide more specific targeting, leading to more effective obliteration of vascular lesions with reduced treatment duration and complication rates.[15]

Particularly of interest for bleomycin therapy delivered via electroporation are extratruncular malformations. These malformations develop between the first and third month of intrauterine life due to the failure of sectorial resorption of the primitive vascular network before the formation of the definitive circulatory trunks. Their characteristic feature is that, instead of endothelial cells, angioblasts are present, and, with traditional surgical techniques, they tend to recur locally in a manner similar to neoplastic disease.[3]

This review aims to provide a comprehensive overview of BEST, focusing on its mechanism of action, clinical indications, comparative efficacy, and safety outcomes.

Mechanism of action

The underlying principle of electrochemical sclerotherapy lies in the application of an electric current to enhance the delivery and effect of a sclerosant agent. Bleomycin, a chemotherapeutic agent, has been shown to possess sclerosing properties when used in the treatment of vascular malformations. When administered through a catheter or injection into the malformation, bleomycin induces endothelial cell damage and fibrosis, resulting in the obliteration of the malformation over time.

Electrochemical sclerotherapy amplifies this effect by generating localized heating and electrochemical reactions at the site of treatment. This is facilitated by an electrical current applied through electrodes placed near or within the lesion. The current induces chemical reactions at the interface between the sclerosant and vascular endothelium, enhancing tissue penetration and promoting endothelial damage (Figure 1-3).[16,17]

Additionally, the electrochemical reaction may also lead to the production of Reactive Oxygen Species (ROS), which further enhance cellular damage and fibrosis.

Thanks to electroporation, which, as previously mentioned, facilitates the drug's entry into cells, electrochemical sclerotherapy significantly reduces the required dosage of bleomycin compared to traditional sclerotherapy, thereby minimizing the risk of side effects, and enhancing the safety of the treatment.[18] This is particularly useful when treating patients with extensive vascularization or when it is necessary to reduce the risks of systemic toxicity.[19]

Safety of treatment

In terms of safety, we can certainly refer to the experiences with BEST in cutaneous oncology, where it is known as Electrochemotherapy (ECT).[20,21] The technology and the bleomycin agent are the same, and their rationale for use is based on the inhibition of neoangiogenesis to control the tumor, exactly

as the control of angioblasts in the sclerotherapy of low-flow vascular malformations. The safety profile of ECT has been supported by numerous clinical studies that have shown the procedure to be generally safe, with a minimal occurrence of serious adverse events. Notably, severe complications such as nerve damage, skin necrosis, or other life-threatening outcomes have not been reported in significant numbers. For instance, studies by Marty *et al.*[22] and Campana *et al.*[23] have highlighted that the incidence of severe side effects remains exceedingly low, underscoring the relative safety of the procedure in clinical practice. These findings are crucial when considering the use of bleomycin in conjunction with electroporation, as bleomycin itself can sometimes present risks, such as pulmonary toxicity, in other settings. However, in the context of electrochemotherapy, the local application, the reduced dosage, and controlled delivery mitigate the risk of systemic complications, thus improving the overall safety profile.

Moreover, ECT has also shown broad efficacy across various tumor histologies, such as Basal Cell Carcinoma (BCC), melanoma, squamous cell carcinoma, and Kaposi's sarcoma,[24,25] but also in various solid tumors, including vulvar tumors,[26] breast metastases,[27] sarcomas,[28] and mucosal tumors of the head and neck region.[29] In palliative settings, ECT has significantly improved quality of life, with a positive clinical response in patients where other therapeutic options are limited.[26]

Clinical applications and indications

BEST is primarily indicated for the treatment of low-flow vascular malformations, including Venous Malformations (VMs), Lymphatic Malformations (LMs), and Capillary Malformations (CMs), which typically exhibit slow blood or lymph flow.

Ideal candidates for BEST include: i) patients with LFVMs who have not responded to two or more previous invasive treatments; ii) patients with debilitating symptoms such as pain, swelling, or significant aesthetic and functional dysfunctions; iii) both children and adults, as clinical benefits have been observed across all age groups.[19]

Efficacy and clinical outcomes in vascular malformations

Several studies have demonstrated the efficacy of BEST in the treatment of LFVMs. For instance, a prospective observational study conducted by Li JH *et al*. in 2013 showed that, out of a total of 505 patients with venous malformations, 95.4% experienced significant improvements following BEST treatment. Of these, 30.1% had an almost complete response, 46.3% showed a reduction of 50-75% in lesion size, and 19.0% exhibited symptom improvement associated with a 25-50% reduction in lesion extent.[30] Similar results have been reported by other studies. In a retrospective observational study conducted by Wohlgemuth *et al*. in 2021, a total of 17 patients previously treated with at least two ineffective invasive procedures were analyzed. Following

treatment with BEST, 100% of the patients showed improvement, with 8 patients becoming completely asymptomatic and 9 patients demonstrating significant clinical symptom improvement.[31]

In a retrospective study by Bouwman *et al.* (2021) involving 116 children with Lymphatic Malformations (LM) or Venolymphatic Malformations (VLM), bleomycin sclerotherapy resulted in clinical improvement in 91% of the procedures.[32]

In the prospective observational study by Kostusiak *et al.* (2022), involving thirty patients with predominantly low-flow vascular malformations, 57% achieved a complete response and 23% showed significant improvement.[33]

Another recent retrospective study conducted by Brandao showed a lesion volume reduction of at least 50% on Magnetic Resonance Imaging (MRI) over 50 patients treated with Bleomycin, with no major complications during follow-up.[34]

Finally, in the multicenter retrospective study conducted by Schmidt *et al.* in 2024, 325 BEST treatments were performed, with 54.9% reporting significant improvement and 9.7% showing a complete response.[19]

Although the large number of reported patients demonstrates the efficacy of BEST treatment, the great variability in location and extent of the disease, as well as the lack of homogeneous diagnoses in some articles, could represent a limitation of the conclusions and the data should therefore be interpreted with caution; nevertheless, the authors reserved the right to cite the reported data in order to request AIFA (Agenzia Italiana del Farmaco) authorization to use the drug in the cited pathology.

Comparative effectiveness

There are no randomized controlled trials comparing the safety and efficacy of BEST with other therapeutic options. Liquid or foam sclerotherapy remains the most commonly used treatment.[35]

In many cases, patients require repeated treatments, sometimes without achieving significant reductions in lesion size or pain. The most commonly used agent, due to its potency and efficacy, is ethanol; however, it is associated with a high morbidity rate. Notably, in the most qualified literature, the incidence of skin necrosis ranges between 10% and 18%, along with reports of potential peripheral nerve damage and thromboembolic events, despite its effectiveness.[36-39] In this context, BEST offers a significant therapeutic alternative for achieving sclerosis of malformed tissues while maintaining the low invasiveness of sclerotherapy, yet reducing the complications associated with ethano.[19,40,41]

Surgical excision is generally indicated only for localized lesions, as it carries high risks of complications and recurrence, especially for extensive malformations[19,41] and the previously mentioned extratruncular malformations.[3] Moreover, it comes with the risks of scarring, prolonged recovery, and potential functional impairment.

Finally, laser therapy is more limited to superficial capillary malformations, whereas it has limitations in treating deeper or larger malformations, where electrochemical sclerotherapy may prove more effective.

Electrosclerotherapy is capable of treating a wide range of VM patients, including those with lesions that are difficult to treat or resistant to other therapies. These include microcystic and macrocystic lymphatic malformations, as well as trunk vascular malformations, which are often refractory to traditional sclerotherapy techniques.[31,41] The technique has proven particularly effective in treating recurrent vascular malformations or those difficult to approach surgically.[33] Moreover, thanks to electroporation, which facilitates the entry of the drug into cells, electrosclerotherapy allows for a

significant reduction in the dosage of bleomycin compared to traditional sclerotherapy, minimizing the risk of side effects and improving treatment safety,[18] making it particularly useful when treating patients with extensive vascularization or when it is necessary to reduce the risks of systemic toxicity. It has been shown that electrosclerotherapy requires fewer sessions compared to conventional sclerotherapy, improving treatment efficiency.[42] In general, only one session of bleomycin is often needed to achieve complete resolution of the VM or significant reduction, even in patients who have previously undergone sclerotherapy with bleomycin without electroporation.[31,41] Indeed, in the aforementioned analysis by Schmidt *et al.* (2024), out of a sample of 233 patients (325 VMs), the average number of sessions required was 1.4.[19]

Discussion

Low-flow vascular malformations, both venous and lymphatic, represent a heterogeneous group of malformative extratruncular conditions that require accurate diagnosis and a personalized therapeutic approach.

The use of electrochemical sclerotherapy with bleomycin in these types of lesions is a rapidly evolving field. Early results suggest that this approach is effective, minimally invasive, and has a favorable safety profile.

Regarding safety, the large number of cases treated, including within Randomized Controlled Trials (RCTs), allows us to conclude that, in terms of safety, this is now an established and incontrovertible element. The sclerosing properties of bleomycin, especially in oncology for neoplasms characterized by primitive or secondary neovascularization, have led to its recognition as an innovative and promising therapeutic technique for treating vascular malformations. By combining the local

application of bleomycin with electrical pulses (reversible electroporation), this method optimizes drug penetration into tissues, significantly reducing both the administered dose and the number of sessions required.

While ethanol sclerotherapy continues to be a fundamental therapeutic cornerstone for these types of lesions, the treatment is associated with a significant percentage of skin necrosis, fibrotic scarring of the treated tissues, and nerve damage. In contrast, BEST has proven to be safer and better tolerated in both pediatric and adult populations,[36,37] while still providing comparable or even superior results.

Conclusions

BEST is a promising treatment modality for low-flow vascular malformations. It offers a safe, effective, and minimally invasive alternative to traditional therapies, with significant clinical benefits in terms of symptom relief, lesion reduction, and patient satisfaction. Ongoing research and clinical experience will continue to define its role in the management of these complex vascular conditions.

References

1. Mulliken JB, Glowacki J. Hemangiomas and vascular malformations in infants and children: aa classification based on endothelial characteristics. Plast Reconstr Surg 1982;69:412-22.
2. International Society for the Study of Vascular Anomalies (ISSVA). ISSVA classification 2018. 2018. Available from: issva.org/classification
3. Lee BB, Baumgartner I, Berlien P, et al. International Union of Phlebology. Diagnosis and Treatment of Venous Malformations. Consensus Document of the International Union of Phlebology (IUP): updated 2013. Int Angiol 2015;34:97-149.
4. Kunimoto K, Yamamoto Y, Jinnin M. ISSVA Classification of Vascular Anomalies and Molecular Biology. Int J Mol Sci 2022;23:2358.
5. Paolacci S, Zulian A, Bruson A, et al. Vascular anomalies: molecular bases, genetic testing and therapeutic approaches. Int Angiol 2019;38:157-70.
6. Legiehn GM, Heran MK. Venous malformations: classification, development, diagnosis, and interventional radiologic management. Radiol Clin N Am 2008;46:545-97.vi.
7. Love Z, Hsu DP. Low-flow vascular malformations of the head and neck: clinicopathology and image guided therapy. J Neurointerv Surg 2012;4:414-25.
8. Zamboni M, Sibilla MG, Galeotti R, et al. Vascular anomalies in the mesenteric circulation of patients with Crohn's disease: a pilot study. Veins and Lymphatics 2017:6:6817.
9. Massi I, Ricci R, Alesiani F. Aneurysm of the lateral marginal vein of the foot. Veins and Lymphatics 2022;11:10584.
10. Bressan M, Massi I, Tsolaki E, Galeotti R. Endovascular treatment of sciatic pain from venous congestion in the pelvis. Veins and Lymphatics 2023;12:12124.

11. Kha V-V, Mai Anh H, Thuy Duong Q, et al. Cystic lymphangiomas of the cecal cause intussusception in adults. Veins and Lymphatics 2024;13:12771.

12. Brahmbhatt AN, Skalski KA, Bhatt AA. Vascular lesions of the head and neck: an update on classification and imaging review. Insights Imaging 2020;11:19.

13. Bagga B, Goyal A, Das A, et al. Clinicoradiologic predictors of sclerotherapy response in low-flow vascular malformations. J Vasc Surg Venous Lymphat Disord 2021;9:209-19.e2.

14. Schmidt VF, Olivieri M, Häberle B, et al. Interventional treatment options in children with extracranial vascular malformations. Hamostaseologie 2022;42:131-41.

15. Jan I, Shah A, Beigh SH. Therapeutic effects of intralesional bleomycin sclerotherapy for non-invasive management of low flow vascular malformations - a prospective clinical study. Ann Maxillofac Surg 2022;12:151-6.

16. Sözer EB, Pocetti CF, Vernier PT. Transport of charged small molecules after electropermeabilization - drift and diffusion. BMC Biophys 2018;11:4.

17. Muir T, Wohlgemuth WA, Cemazar M, et al. Current Operating Procedure (COP) for Bleomycin ElectroScleroTherapy (BEST) of low-flow vascular malformations. Radiol Oncol 2024;58:469-79.

18. Muir T, Bertino G, Groselj A, et al. Bleomycin electrosclerotherapy (BEST) for the treatment of vascular malformations. An International Network for Sharing Practices on Electrochemotherapy (InspECT) study group report. Radiol Oncol 2023;57:141-9.

19. Schmidt VF, Cangir Ö, Meyer L, et al. Outcome of bleomycin electrosclerotherapy of slow-flow malformations in adults and children. Eur Radiol 2024;34:6425-34.

20. Gehl J, Sersa G, Matthiessen LW, et al. Updated standard operating procedures for electrochemotherapy of cutaneous tumours and skin metastases. Acta Oncol 2018;57:874-82.

21. Wichtowski M, Murawa D. Electrochemotherapy in the treatment of melanoma. Contemp Oncol (Pozn) 2018;22:8-13.

22. Marty M, Sersa G, Garbay JR, et al. Electrochemotherapy – An easy, highly effective and safe treatment of cutaneous and subcutaneous metastases: Results of ESOPE (European Standard Operating Procedures of Electrochemotherapy) study, European Journal of Cancer Supplements 2006;4:3-13.

23. Campana LG, Clover AJ, Valpione S, et al. Electrochemotherapy: mechanism of action and clinical results in the locoregional treatment of patients with skin cancers and superficial metastases. Radiother Oncol 2016;120:1-3.

24. Clover AJP, Salwa SP, Bourke MG, et al. Electrochemotherapy for the treatment of primary basal cell carcinoma; A randomised control trial comparing electrochemotherapy and surgery with five year follow up. Eur J Surg Oncol 2020;46:847-54.

25. Clover AJP, de Terlizzi F, Bertino G, et al. Electrochemotherapy in the treatment of cutaneous malignancy: outcomes and subgroup analysis from the cumulative results from the pan-European International Network for Sharing Practice in Electrochemotherapy database for 2482 lesions in 987 patients (2008-2019). Eur J Cancer 2020;138:30-40.

26. Perrone G, Izzo F, Curley SA, et al. Electrochemotherapy of cutaneous and deep-seated tumors: A focus on its use in gynecological oncology. Cancers (Basel). 2021;13(9):1993.

27. Di Prata M, Valentini V, Cantisani V, et al. Electrochemotherapy in breast cancer cutaneous metastases: An analysis of its efficacy regardless of the receptor status. Cancers (Basel) 2023;15:3116.

28. Ottlakan A, Lazar G, Olah J, et al. Current updates in bleomycin-based electrochemotherapy for deep-seated soft-tissue tumors. Electrochem 2023;4:282-90.

29. Bertino G, Minuti M, Groselj A, et al. Electrochemotherapy (ECT) in treatment of mucosal head and neck tumors. Eur J Surg Oncol 2024;50:108473.

30. Li JH, Xin YL, Fan XQ, et al. Effect of electrochemotherapy in treating patients with venous malformations. Chin J Integr Med 2013;19:387-93.

31. Wohlgemuth WA, Müller-Wille R, Meyer L, et al. Bleomycin electrosclerotherapy in therapy-resistant venous malformations of the body. J Vasc Surg Venous Lymphat Disord 2021;9:731-9.

32. Bouwman FCM, Kooijman SS, Verhoeven BH, et al. Lymphatic malformations in children: treatment outcomes of sclerotherapy in a large cohort. Eur J Pediatr 2021;180:959-66.

33. Kostusiak M, Murugan S, Muir T. Bleomycin electrosclerotherapy treatment in the management of vascular malformations. Dermatol Surg 2022;48:67-71.

34. Brandão PS, Jacinto J, Rodrigues H, et al. Intralesional bleomycin sclerotherapy for head and neck low-flow vascular malformations - A retrospective single-center experience. J Craniomaxillofac Surg 2025;53:332-9.

35. Stillo F, Baraldini V, Dalmonte P, et al. Vascular anomalies guidelines by the Italian Society for the study of Vascular Anomalies (SISAV). Int Angiol 2015;34:1-45.

36. Lee BB, Kim DI, Huh S, et al. New experiences with absolute ethanol sclerotherapy in the management of a complex form of congenital venous malformation. J Vasc Surg 2001;33:764-72.

37. Dompmartin A, Blaizot X, Théron J, et al. Radio-opaque ethylcellulose-ethanol is a safe and efficient sclerosing agent for venous malformations. Eur Radiol 2011;21:2647-56.

38. Schumacher M, Dupuy P, Bartoli JM, et al. Treatment of venous malformations: first experience with a new sclerosing agent--a multicenter study. Eur J Radiol 2011;80:e366-72.

39. Lee KB, Kim DI, Oh SK, et al. Incidence of soft tissue injury and neuropathy after embolo/sclerotherapy for congenital vascular malformation. J Vasc Surg 2008;48:1286-91.

40. Spence J, Krings T, TerBrugge KG, Agid R. Percutaneous treatment of facial venous malformations: a matched comparison of alcohol and bleomycin sclerotherapy. Head Neck 2011;33:125-30.

41. McMorrow L, Shaikh M, Kessell G, Muir T. Bleomycin electrosclerotherapy: new treatment to manage vascular malformations. Br J Oral Maxillofac Surg 2017;55:977-9.

42. Horbach SER, Wolkerstorfer A, Jolink F, et al. Electrosclerotherapy as a novel treatment option for hypertrophic capillary malformations: a randomized controlled pilot trial. Dermatol Surg 2020;46:491-8.

Figure 1. Mechanism of action of electrochemical sclerotherapy.

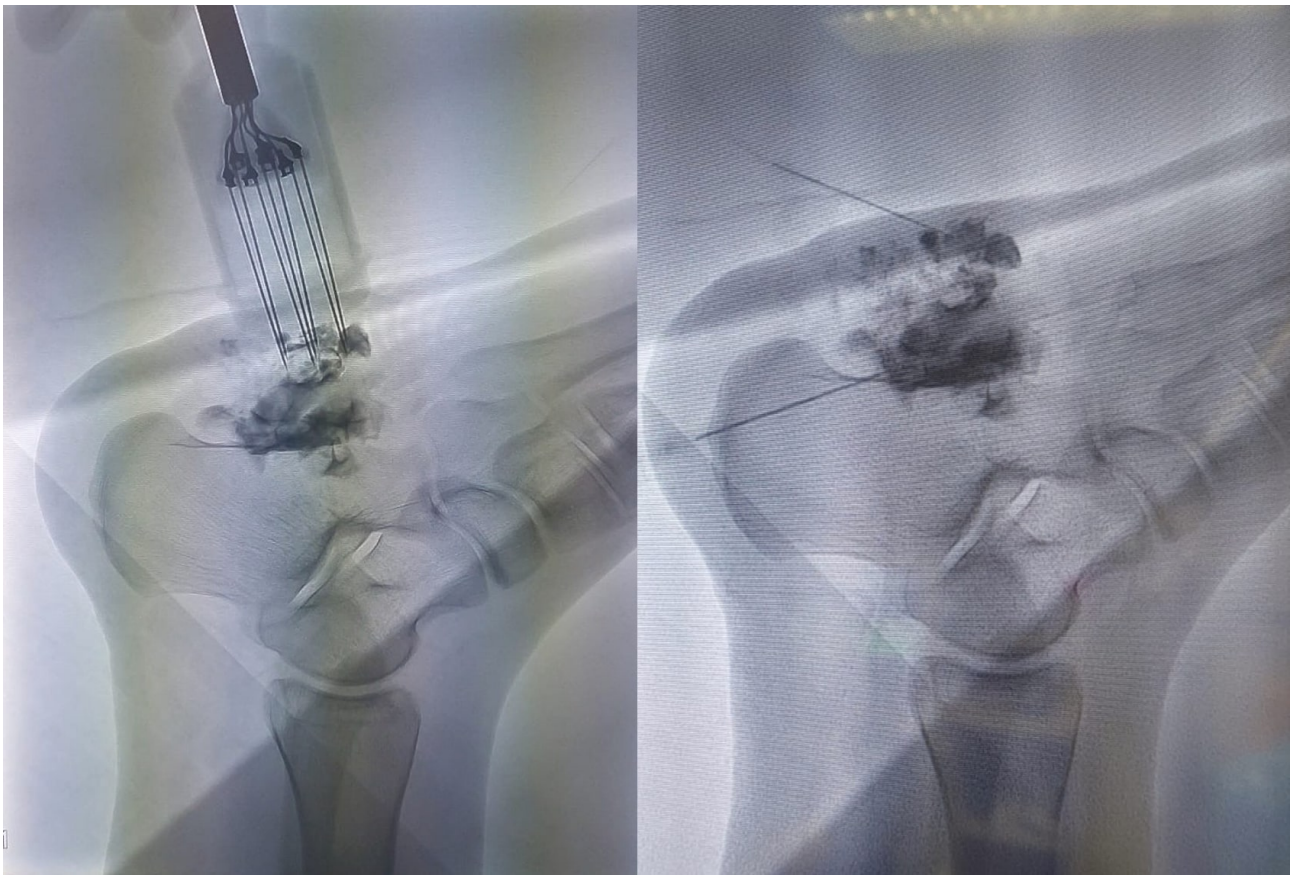

Figure 2. Mechanism of action of electrochemical sclerotherapy.

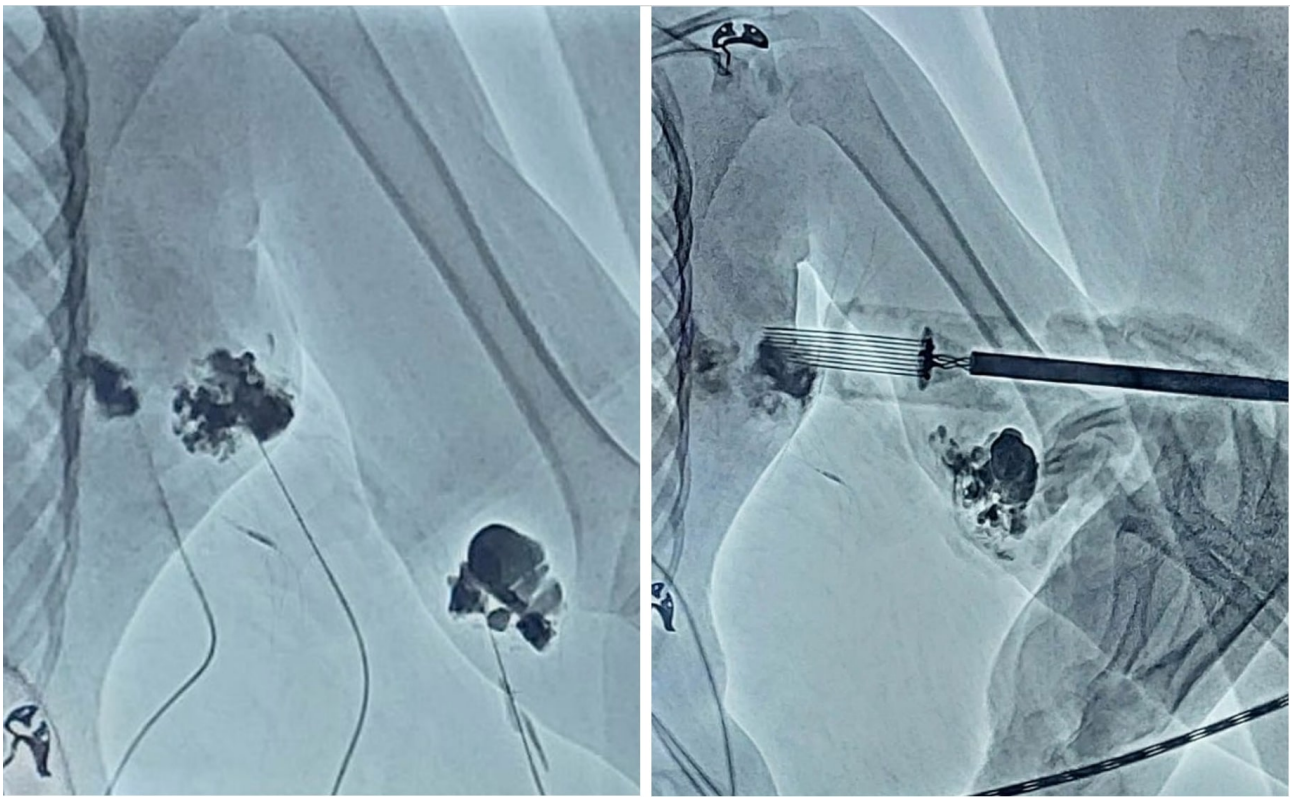

Figure 3. Mechanism of action of electrochemical sclerotherapy.