# Treatment of Monogenic Parasites in Imported Hybrid Mono Sex Red Tilapia Fries (*Oreochromis* SPP) in the Sultanate of Oman

## Aly M. Mahmoud<sup>1\*</sup> and Adel N.Z. Gindy<sup>2</sup>

<sup>1</sup>Department of Fish Quality Control and Extension, <sup>2</sup>Department of Aquaculture, Fishermen Training Institute, Ministry of Manpower, P.O.Box 467, PC 113, Sultanate of Oman

معالجة الإصابة بالطفيليات وحيدة العائل في الأسماك المستزرعة من نوع البلطي الأحمر وحيد الجنس بسلطنة عمان محمود على محمود"، عادل نصر جندي

الخلاصة :في فبراير/شباط. ٢٠٠٨, تم استيراد ٢٠٠٠ (ريعة أسماك من نوع البلطي الأحمر وحيد الجنس بمتوسط وزن ٢,٠ جرام / سمكة كم كما تم استيراد ١٢٠٠ (ريعة من نوع البلطي النيلي وحيد الجنس بمتوسط وزن ٥,٠ جرام/ سمكة. وقد تم استيراد الأسماك من مفرخ في جنوب شرق آسيا. ووضعت فى حوض خرساني مستطيل الشكل داخل مزرعة بمنطقة بركاء و التي تبعد حوالي ٨٠ كيلومتر مَن محافظة مسقط. بعد ثلاثة أيام من وضع الاسماك بالحوض لوحظ نفوق الأسماك بمتعدل منزايد في الذريعة من نوع البلطي الأحمر وحيد الجنس محمد من أسمي الذريعة من مع الذريعة من فق أسمي الفري ٢٠ معن معافظة معتقط. بعد ثلاثة أيام من وضع الاسماك بالحوض لوحظ نفوق الأسماك بمتعدل منزايد فى الذريعة من نوع البلطي الأحمر وحيد الجنس مسقط. بعد ثلاثة أيام من وضع الاسماك بلدي الظاهري للأسماك بعن وجود حركة لامعة شادة في الاريعة الفوق الخمر وحيد المسماك الخواض التربية. و أفضح الفحص المحني الظاهري للأسماك عن وجود حركة لامعة شادة في الاسماك أثناء العوم و كذلك ميل الأسماك للاحتكاك بجدران حوض التربية. كما لوحظ وجود لون أبيض رمادي خارجي على الجلد والزعانف بالمناطق النزفية البؤرية. الفحص المحص المعني الخسرة من الديدان الطُفيلية وحيدة العائل تُهاجمً هذه الماطق النزفية البؤرية. الفحص المحص النوي الجسم مع حدوث تضخم كم من النوي عليه المعاب حداً من الجسم. و عند الم من و عمر النسيجي كَانَ ردّ فعل الأنسجة المصابة ضد الطفيليات واضحا حداً على ويئة التهاب حاد في المناطق من الجلد معض المحص النسيجي كان رد فعل الأنسجة المحابة ضد الطفيليات واض الرءية. وعمر ألامة، و عند مع من النسيجي كان رد فعل الأنسجة المصابة ضد الطفيليات واضحا حداً على هيئة التهاب حاد في المناطق المراسة، وضع خطق الأدمة، و عمل ويني السيجة الرفائقي للخياشيم مع حدوث تضخم كم مي من النسيج الخيام المالة من الحامة وضر الماك النافقة في الزرعة. و أمام مان النسيجة من مام مال المام ولام أمام العاجة من المام من وعن في مام المامة، و من المام من وعن المام من النريمة، و يم من النسيج الخيمة من الخام من وعن ومن المرة وضع خلى الأدمة، و عمر في من النسيج الخيمة ومن المام الغابة ومن المام مال المادمة، وعمر ومع خلى من مامم من المامي وين أمام من وعاد من ومامم من المام مال المام ووضع خلق الأدمة، وي مازرعة، ممام مام مامم ووليم ممما ومام مامم من ويمام ممان مامم مامم من ماممم من

ABSTRACT: In February, 2008, 12000 fries of monosex red tilapia hybrid (*Oreochromis* SPP) of 0.2 g and 12000 fries of monosex Nile tilapia (*Oreochromis niloticus*) of 0.5 g were imported from a hatchery in South East Asia and stocked in concrete raceways at an agriculture farm in the Barka Region about 80 km from Muscat. Three days after stocking, mortality problems were observed. The preliminary inspection revealed abnormal flashing movements of the fish with body scratching against the walls. Faint grayish white discoloration was observed externally on the skin and fins with focal hemorrhagic areas. Examination of skin and gill biopsies demonstrated the presence of a large number of small-sized monogenea parasitic worms attacking the tissue of these body regions. Histopathological observations revealed tissue reactions against the parasites and demonstrated a severe dermatitis of the skin, lamellar oedema and hyperplasia of the branchial tissue. A concomitant treatment regime using mebendazole, salt and formalin was practiced for three successive days and repeated three times every week together with parallel management procedures to enhance water quality during treatment. After treatment, a reduction of mortality was noticed within three days and completely ceased after one week at which time biopsy examinations revealed the absence of any parasitic agents. There were no deaths reported among the Nile tilapia, which were raised on the same farm.

Keywords: Red tilapia, monogenic parasites, treatment, histopathology, Oman.

## Introduction

As the world population has increased parallel to the increase in demand for fish, and with stable production from the sea, aquaculture has becomes one of the main sources for aquatic organisms. Aquaculture continues to grow more rapidly than

The total aquaculture production in 2006 was 51.7 million tons (without aquatic plants) with a value of 78.8 billion US\$ (FAO, 2008). The share of aquaculture of the total aquatic

<sup>\*</sup>Corresponding author. E-mail: mahmoudaly24@yahoo.com. The author also works in Department of Pathology, Faculty of Veterinary Medicine, Cairo University, Egypt (national country).

production increased from 3.9 % by weight in 1970 to 36 % in 2006.

Tilapia production increased from 830,000 tons in 1990 to 1.6 million tons in 2005. Tilapia is among the top ten produced species in 2004 with productions of 1.7 million tons. The value of this production was 1.8 billion US\$. China is the main tilapia producing country with a production of 1 million tons. Egypt has a production of 200,000 tons. Currently, Asian countries represent about 63 % of the total tilapia production. The main tilapia species produced is Nile tilapia (*Oreochromis niloticus*). It is expected that the supply of tilapia will continue to increase in the future.

Currently, many new tilapia species (hybrids) have been introduced to the field of aquaculture. Tilapia hybrids have been geared towards the improvement of some characteristics, such as: color, salinity resistance and weight gain (Romana and Eguia, 1999). Thus, red tilapia is not a species of tilapia, instead it is a name used for several different manmade tilapia variants that sport attractive red coloration. These variants are the result of continuous selective breeding. Many farmers prefer to cultivate red tilapia since it is very sought after in certain markets.

A few examples of red tilapia variants commonly encountered in fish markets and grocery stores are Florida Red, Jamaican Red, Taiwan Red and ND56. Unlike wild tilapia species – which tend to be black or grayish – these fish have showy red and pink colors. In this concern, Lutz (2001) mentioned that, Florida Red tilapia is the result of Blue tilapia (*Oreochromis aureus*) mating with Mozambique Tilapia (*Oreochromis mossambicus*). On the other hand, hybridization could increase fish susceptibility to some diseases such as monogenea infestation (Robinson *et al.*, 2008).

The freshwater culture of Nile tilapia (Oreochromis niloticus) is practiced in some private farms in Oman, particular in the northern part of the country. This type of aquaculture is carried out on small farms where high levels of saline groundwater prevent or reduce normal agriculture activities. The first introduction of tilapia species to Oman was originally done by the Ministry of Health to control mosquitoes in the natural water bodies (FAO, 2008). As a result of the adaptability of this species to the environment, their numbers increased and the local people began to rear tilapia on their farms. There are very few agricultural farms, located in the north of Oman that produces Nile tilapia on a small commercial scale. Irrigation water is used in the production process. The Fishermen Training Institute (Ministry of Manpower) started an aquaculture training program in one of the tilapia farms in Barka, where the fry of tilapia was imported from a hatchery in South East Asia.

One of the most significant problems that hinders fish farming is abnormal mortality increases especially with recently introduced fries.

In this study, the aim was to investigate the cause of early mortality in the imported tilapia spp., and perform treatment regimes to minimize and control mortality rate with the object of coming up with recommendations for local authorities to take the necessary measures against importing diseases into the country.

**Table 1.** Demonstrate mortality problem of red tilapia fingerlings before and after treatment given at day 4 in the farm during first 11 days of stocking.

Number of Raceway and Fish Species	Total No. of Fish/ Raceway	Date Mortality Rate After Stocking										
		– Mortality –	Day									
			1	2	3	4	5	6	7	8	10	11
(1) Monosex Nile tilapia	5000	Number of dead fish	-	6	-	5	7	10	5	6	3	6
		%	0	0.1	0	0.1	0.1	0.2	0.1	0.1	0.0	0.1
(2) Monosex Red tilapia	5000	Number of dead fish	-	30	-	*198	600	260	162	**6	10	10
		%	0	0.6	0	3.9	12	5.2	3.2	0.1	0.2	0.2
(3) Monosex Red tilapia	5000	Number of dead fish	-	18	-	*37	185	177	12	**5	1	3
		%	0	0.3	0	0.7	3.7	3.5	0.2	0.1	0.0	0.0
(4) Nile tilapia	5000	Number of dead fish	-	3	-	3	3	5	3	-	2	3
		%	0	0.0	0	0.0	0.0	0.0	0.0	0	0.0	0.0

\*Increased mortality and treatment application.

\*\*Decreased mortality after treatment.

## **Materials and Methods**

## Fish Source and Stocking

In February, 2008, 12000 fries of monosex red tilapia hybrid (Oreochromis SPP) of average weight 0.2 g and 12000 fries of monosex Nile tilapia (*Oreochromis niloticus*) of 0.5 g were imported from a hatchery in South East Asia and stocked in concrete raceways  $(4\times6\times1 \text{ m})$  on a farm in the Barka Region, about 80 km from the Muscat.

The imported fish were acclimatized well prior to being released to raceways in FRB tanks, which are facilitated with air and good water exchange. In raceways, fries were stocked at a density of 500 fry per cubic meter, the fish were fed 32 % crude protein commercial feed imported from Saudi Arabia at 7 % BW/D.

## Mortality and Clinical Signs

Three days after stocking, deaths were observed (Table 1). On primary inspection, abnormal flashing movements were observed and the fish scratched their bodies against the walls. Faint grayish white discoloration was observed externally on the skin and fins with focal hemorrhagic areas. The clinical signs were suspected to be the manifestation of external parasitic infestations, so further confirmatory procedures were performed as follows:

**Sampling:** Fifty fish samples in a moribund state were collected randomly from all the raceways of the farm and transported in aerated plastic bags to the Fishermen Training Institute, El Khaboura for further examination.

**Examination:** The euthanized fish samples (by cervical dislocation) were subjected to the following:

*Skin and gill biopsies.* Careful external examination and biopsies were performed. Skin and gill scrapings were performed by gently scraping a scalpel along the side of the body, fins and gills while the fish was restrained. The scrapings were spread onto glass slides, and evaluated carefully using an ordinary light microscope.

The procedures were performed according to Noga (1996).

*Histopathological examination.* Tissue specimens from skin and gills were fixed in 10% neutral buffered formalin. The samples were transported in tightly closed sampling bottles for routine histopathological examinations.

The fixed samples were washed in tap water overnight and exposed to ascending concentrations of ethanol (70,80,90 and 100%), cleared in xylene and embedded in paraffin. Tissue slides of 5  $\mu$ m thick sections were prepared and stained by hematoxylin and eosin (H&E). The histopathological preparation was performed according to Bancroft *et al.* (1996).

Histopathological examination was performed in the Pathology Department, Faculty of Veterinary Medicine, Cairo University, Egypt. Samples were examined and photographed using an OLYMPUS BX 50 microscope.

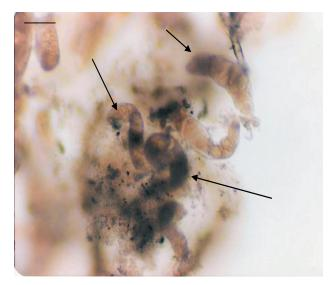

**Figure 1.** Wet mount preparation from gills of red tilapia fish showed multiple parasites (monogenea Sp.) attached to branchial tissue (arrows) bar, 20 µm.

#### Treatment Procedures

**Chemicals used for treatment**: Concomitant mass treatment of the fish in raceways was applied using the following medications:

*Anthelmentic.* Mebendazole - a bath of mebendazole was added at a dose of 100 mg mebendazole/liter for 10 minutes (Szekely and Molnar, 1987).

*Salt.* Pure sodium chloride was used in the form of a bath (10 ppt), and the fish were treated for 30 minutes (Scott, 1993).

*Formalin.* Prolonged immersion in aquaria was performed by the addition of 15 ppm formalin/1 (Hoffman and Meyer, 1974). The treatment was applied for three successive days.

Prior to the application of the used chemicals, water levels in the all raceways were reduced to 30 cm to avoid losses of chemicals. Application of the anthelmentic drug (mebendazole) was firstly added for 10 minutes followed by elevation of the water level to wash out the drug and then a salt bath was carried out for 30 minutes followed by prolonged formalin immersion.

## **Recording of Mortality**

Mortality rate before and after treatment were recorded daily (Table 1).

## Results

## Skin and Gill Biopsy Examination

The skin and gill biopsies revealed the presence of many small-sized worms firmly attached to the skin and gill tissue in the red tilapia fish. The parasites were identified as monogeneans (Fig. 1) because of their jerking or

Total Number of Examined Fish	Number of Fish Showing Infestation	Number of Parasites/ Microscopic Field x 100	Percent
	25	12	50
50	9	8	18
50	13	5	26
	3	4	6

**Table 2.** Severity of parasite infestation of the examined red tilapia.

caterpillar-like motion, in which the parasite repetitively stretched and recoiled and also due to presence of attaching hooks (Noga, 1996).

The gill and skin tissue were severely infested with these parasites. The number of the parasites on x 100 magnification revealed 4-12 parasites per microscopic field. All examined fish samples were infested with the parasites (Table 2). The examined samples of Nile tilapia showed absence of external parasites either on their skin or gills.

## Histopathological Examination

On the skin, multiple parasitic agents were noticed on different body regions either in the anterior part attached

to the eyes or in the posterior part in the tail region (Figs. 2 a&b). The parasite caused spongiosis in the epidermal layer of the skin together with dermatitis manifested by mononuclear cell infiltration and dilated blood vessels.

On the gills, multiple parasites were observed either free between secondary gill lamellae or attached to gill filaments.

The infested branchial tissue showed lamellar oedema and diffuse hyperplasia together with mononuclear cell infiltration (Fig. 2c). Desquamated epithelium of the gills was prominent indicating the destructive effect of the parasite on the branchial tissue (Fig. 2d).

## Effect of Treatment

The treatment regime induced a dramatic positive effect on the parasites.

Mortalities were reduced 2 days after application of the treatment (day 6 of stocking) and completely ceased after 4 days (day 8 of stocking). At this time, examination of the skin and gill biopsies revealed absence of any parasitic agents. The percent of mortality before and after treatment is demonstrated in Table 1.

## **Discussion and Recommendations**

Our study shed light on the effective concomitant treatment plans in case of parasitic infestation of red tilapia fish

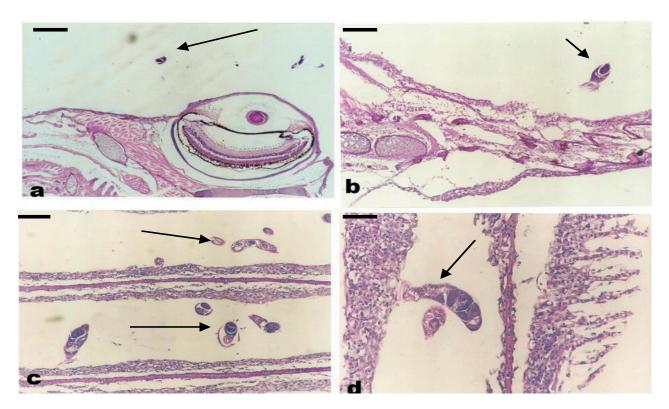

**Figure 2**. a. Histopathological section of anterior part of red tilapia SPP showing monogenean parasites near ocular region (H&E stain bar, 300  $\mu$ m). b. Histopathological section of posterior part of red tilapia SPP frays showing monogenean parasites attacking tail region with dermatitis(H&E stain bar, 150  $\mu$ m). c. Histopathological section of gills (branchial tissue) of red tilapia SPP frays showing multiple monogenean parasites with diffuse lamellar hyperplasia and mononuclear cells infiltration (H&E stain bar, 75  $\mu$ m). d. Histopathological section of gills (branchial tissue) of red tilapia SPP frays showing multiple monogenean parasites attacking tail region (H&E stain bar, 75  $\mu$ m).

fries. The study also stresses problems associated with trans-boundary (introduced and transferred) fish diseases, with emphasis on parasitic diseases of tilapia fries.

It has become increasingly clear that many of the human-assisted movements of fish into new areas have been responsible for the introduction, establishment and spread of pathogens and parasites into new geographic areas. Hoffman (1970) and Bauer and Hoffman (1976) summarized the state of knowledge on the transfers of fish parasites along with host movements through human activities. Hoffman (1970) documented movement and establishment on new continents of at least 48 species of parasites (5 Protozoa, 31 Monogenea, 3 Nematoda, 5 Digenea, 1 Acanthocephala and 3 Copepoda).

Because Nile tilapia is considered one of the most cultured species, the possibilities of trans-boundary disease transmission are very high. In this concern, Arthur (1996) noted that 50% (9 of 18) of the parasites known to infest Nile tilapia in the Philippines were probably introduced into the country along with the introduction of this fish for aquaculture and stocking in natural waters.

The number of diseases has increased significantly with the increased ease of air travel and the recent explosive growth of the aquaculture industry. In general, fishery managers must be faulted for not giving pathogens adequate consideration when contemplating the introduction and transfer of aquatic animals. In many cases this has led to serious pathogens becoming established in new areas and hosts. Once established in natural waters, such pathogens are usually impossible to eradicate. With proper planning, the introduction of many of these pathogens could have been avoided.

Monogenea are one of the most important parasites affecting fresh water fish causing flash movement and other characteristic signs on the fish. The detected signs in our study were in agreement with the findings of Thoney (1990). The parasite can be treated using various types of anthelmentic drugs as mebenazole (Szekely and Molnar, 1987; Thoney, 1989; Thoney and Hargis, 1991); also long-term exposure to suboptimal salinity may be highly effective against productivity of some monogenea as Neobenedenia melleni (Mueller et al., 1992) or Polylabroides multispinosus (Diggles et al., 1993). The use of formalin as a chemical treatment for monogenea has been recommended by Langdon (1992), who stated that, freshwater or saltwater baths usually work only on small monogenean species unless followed 48 hours later by formalin or organophosphate treatment. The control requires weekly treatments for at least 3 weeks.

From a pathological point of view, monogenea parasites cause severe pathological lesions either on skin and /or gills in many fish species (Whittington, 1998). In our study, the observed lesions were severe on skin and gills. It appeared as dermatitis; spongiosis (intracellular oedema) and some of the parasite fragments were noticed and attached on the outer epithelial part of the skin. On gills, the lesions were prominent and characterized by destruction of the branchial epithelium and hyperplastic proliferation of the cells. Our findings are in accordance with those of Kearn (1998) who studied the lesions caused by monogenean parasites in several fish species.

From our study, it was clear that, although red and Nile tilapia were imported from the same place and reared under the same conditions, only red tilapia were affected by the parasites. In this concern, Robinson *et al.* (2008) mentioned that, red tilapia is a hybrid of O. aureus  $\times$  O. Mossambicus and added that hybrid species are more sensitive to monogenean parasites than other tilapia species.

The concomitant treatment regime applied in our study was a very effective means of eradicating the external parasites.

## Recommendations

To ensure absence of any parasitic agents and to avoid entrance of new pathogens to native fish, a preferable approach would be to impose a mandatory quarantine on imported fish.

It is recommended that fish-health laboratories (pathology, bacteriology and parasitology laboratories) should be established and considered as a reference laboratory for Oman to specify and survey different types of fish parasites and diseases.

Further studies should be implemented to specify the types of monogenea.

## Acknowledgements

We would like to thank all the people in the Aquaculture Section, Fishermen Training Institute who assisted in this work. We also would like to thank Mr. HaJi Fakir, the Director General of Vocational Training, Ministry of Manpower for his constant support; Mr. Al Hbib Sada, the former Director of the Institute and Mr. Dawood Al Yahaee, the Director of the Institute, for his support and encouragement. Special thanks goes also to Dr. Fahad Al Ajmi, Director of Aquaculture Centre, Ministry of Fisheries Wealth for his sincere effort in reviewing the manuscript.

## References

- Arthur, J.R. 1996. Fish and shellfish quarantine: the reality for Asia-Pacific. In: *Health Management in Asian Aquaculture. Proceedings of the Regional Expert Consultation on Aquaculture Health Management in the Asia and the-Pacific*, R.P. Subasinghe, J.R. Arthur and M. Shariff (Editors), 11-28. FAO Fisheries Technical Paper No. 360, Rome, FAO. 142p.
- Bancroft, D., A. Stevens, and R. Turner. 1996. Theory and Practice of Histological Techniques (2<sup>nd</sup> Edition). Churchill Livingstone, Edinburgh, London, Melbourne.
- Bauer, O.N. and G.L. Hoffman. 1976. Helminth Range Extension by Translocation of Fish. p. 163-172.
  In: *Wildlife Diseases*, L.A. Page (Editor), 163-172.
  Plenium Publishing Corp., New York, U.S.A.

- Diggles, B.K., F.R. Roubal, and R.J.G. Lester. 1993. The influence of formalin, benzocaine, and hyposalinity on the fecundity and viability of *Polylabroides multispinosus* (Monogenea; Microcotylidae) parasitic on the gills of *Acanthopagrus australis* (Pisces: Sparidae). *International Journal of Parasitology* 23: 877-884.
- FAO. 2007. The State of World Fisheries and Aquaculture 2006. Food and Agriculture Organization of the United Nations, Rome, Italy.
- FAO. 2008. Glimpse of Global Aquaculture Production from the FAO Fishery and Aquaculture Database. FAO Aquaculture Newsletter 40:42-43.
- FAO. 2006-2008. National Aquaculture Sector Overview - Oman. Text by D.S. Al-Yahyai. In: *FAO Fisheries* and Aquaculture Department [online]. Rome. Updated 7 Mar 2006. [Cited 5 Nov 2008].
- Hoffman, G.L. 1970. Intercontinental and transcontinental dissemination and transfaunation of fish parasites with emphasis on whirling disease (*Myxosoma cerebralis*). In: *A Symposium on Diseases of Fishes and Shellfishes*, S.F. Snieszko (Editor), 69-81. American Fisheries Society Special Publication No.5.
- Hoffman, G.L. and F.P. Meyer. 1974. Parasites of Freshwater Fishes: A Review of their Control and Treatment. TFH Publications Inc., Neptune City, N.J., 224 p.
- Kearn, G.C. 1998. Monogeneans parasitizing the gill chambers of fishes. In: *Parasitism and the Platyhelminths*, G.C. Kearn (Editor), 113-140. Chapman and Hall, London, U.K.
- Langdon, J.S. 1992. Major protozoan and metazoan parasitic diseases of Australian finfish. In: *Fin Fish Workshop. Proceedings* 182, Post Graduate Committee in Veterinary Science, University of Sydney, Sydney, Australia, pp. 1-26.
- Lutz, C.G. 2001. Practical Genetics for Aquaculture. Fishing News Books, Blackwell Sciences, Oxford, United Kingdom.

- Muellwe, K.W., W.O. Watanabe, and W.D. Head. 1992. Effect of salinity on hatching in *Neobenedenia melleni*, a monogenean ectoparasite of seawater-cultured tilapia. *Journal of World Aquaculture* 23:199-204.
- Noga, E.J. 1996. Fish Disease: Diagnosis and Treatment. Mosby Year Book, Inc., 201-205.
- Robinson, R.D., N. O'Connor, and R.D. Steele. 2008. Interaction between caged cultured hybrid tilapia and a marine monogenean, *Neobenedenia melleni*, in Jamaica. *N.A.M. Journal of Aquaculture* 70:68-73.
- Romana-Eguia, M.R.R. and R.V. Eguia. 1999. Growth of five Asian red tilapia strains in saline environments. *Aquaculture* 173:161-170.
- Scott, P. 1993. Therapy in aquaculture. In: Aquaculture for Veterinarians, L. Brown (Editor), 131-152. New York, Pergamon Press.
- Szekely, C. and K. Molnar. 1987. Mebendazole is an efficacious drug against pseudogyrodactyolsis in the European eel (*Anguilla anguilla*). Journal of Applied *Ichthyology* 3:183-186.
- Thoney, D.A. 1989. The effects of various chemicals on monogeneans parasitizing the skin of elasmobranchs.
  In: Annual Proceedings, American Association of Zoological Parks and Aquariums Wheeling, W. Va., The Association, pp. 217-222.
- Thoney, D.A. 1990. The effects of trichlorphon, praziquantel, and copper sulphate on various stages of the monogenean *Benedeniella posterocolpa*, a skin parasite of the cownose ray, *Rhinoptera bonasus*. *Journal of Fish Diseases* 13:385-389.
- Thoney, D.A. and W.J. Hargis, Jr. 1991. Monogenea (Platyhelminthes) as hazards for fish in confinement. *Annual Review of Fish Diseases* 1:133-153.
- Whittington, I.D. 1998. Diversity 'down under': monogeneans in the Antipodes (Australia) with a prediction of monogenean biodiversity worldwide. *International Journal for Parasitology* 28:1481-1493.

Received: May 16, 2009 Accepted: November 4, 2009