HISTOPATHOLOGY IMAGES

Endometrial Stromal Sarcoma

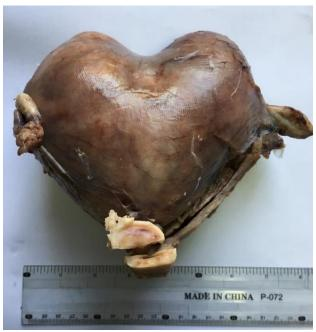

Figure 1: Gross presentation of endometrial stromal sarcoma. Intact bicornuate uterus appears heart-shaped.

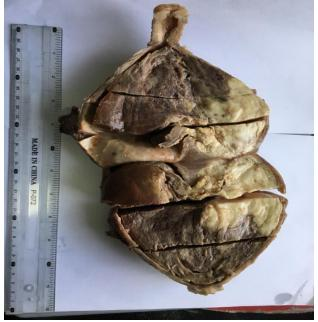

Figure 2: Endometrial stromal sarcoma. Cut surface of uterus shows large necrotic mass obliterating the endometrial cavity and reaching up to isthmus.

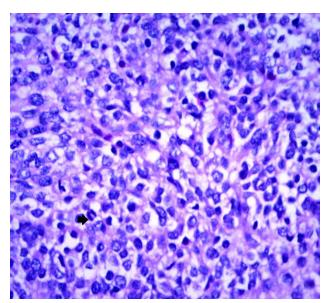

Figure 3: Microscopic view of endometrial stromal sarcoma with marked pleomorphic nuclei and marked mitosis (arrow) (H&E, 400x).

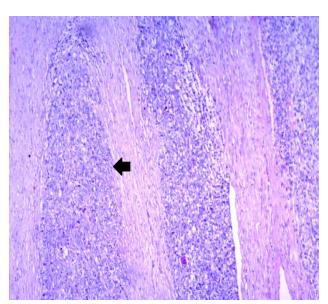

Figure 4: Microscopic view of high grade endometrial stromal sarcoma infiltrating the bundle of myometrium (arrow) (H&E, 100x).

Metaplastic Carcinoma of Breast

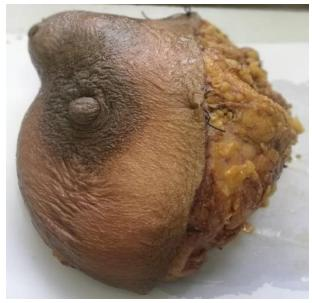

Figure 1: Gross appearance of mastectomy specimen with large prominent lump.

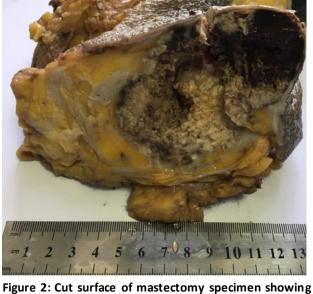

Figure 2: Cut surface of mastectomy specimen showing large necrotic mass with hemorrhagic areas.

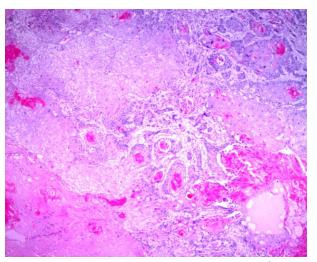

Figure 3: Microscopic examination reveals pure squamous cell carcinoma–metaplastic carcinoma of breast (H&E, 100x).

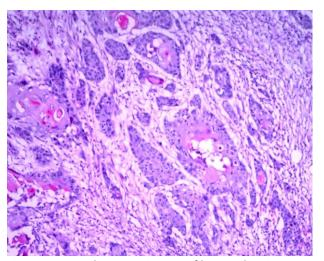

Figure 4: Metaplastic carcinoma of breast showing nests of squamous cells infiltrating the stroma (H&E, 100x).

Contributed by:

Department of Pathology
Dr. Akbar Niazi Teaching Hospital, Islamabad