Case Report



Coats'-like Response Associated with Linear Scleroderma

Hassan Behboudi¹, MD; Habib Zayeni², MD; Asghar Haji-Abbasi², MD; Zahra Moravvej¹, MD Ebrahim Azaripour¹, MD; Yousef Alizadeh¹, MD; Reza Soltani-Moghadam¹, MD

¹Eye Research Center, Department of Eye, Amiralmomenin Hospital, School of Medicine, Guilan University of Medical Sciences, Rasht, Iran

²Rheumatology Research Center, Razi Hospital, School of Medicine, Guilan University of Medical Sciences, Rasht, Iran

ORCID:

Hassan Behboudi: https://orcid.org/0000-0001-9149-9270

Abstract

Purpose: To present a case of linear scleroderma known as "en coup de sabre" associated with Coats'- like response.

Case Report: A 12-year-old boy presented with subacute painless vision loss in the ipsilateral side of the patient's en coup de sabre lesion. Ocular examination revealed vitreous hemorrhage with severe exudation of the posterior pole and telangiectatic vessels. Fundus fluorescein angiography indicated multiple vascular beadings and fusiform aneurysms with leakage which was consistent with a Coats'-like response. The patient was subsequently treated with intravitreal bevacizumab and targeted retinal photocoagulation. Twelve months' follow-up showed marked resolution of macular exudation with significant visual improvement.

Conclusion: Physicians should be aware of the possible ophthalmic disorders accompanying en coup de sabre and careful ophthalmologic examinations should be performed in these patients. As presented in the current case, treatment with intravitreal anti-VEGF agents and laser photocoagulation may be a beneficial option for patients with coats'-like response.

Keywords: Bevcizumab; Coat's Disease; Craniofacial; En Coup de Sabre; Scleroderma

J Ophthalmic Vis Res 2022; 17 (1): 135–139

INTRODUCTION

Linear scleroderma known as "en coup de sabre" (ECDS) is a form of localized scleroderma.^[1] The

Correspondence to:

Hassan Behboudi, MD. Eye Research Center, Department of Eye, Amiralmomenin Hospital, 17 Shahrivar St., Rasht, Guilan 41396-37459, Iran. E-mail: Behboudi@qums.ac.ir

Received 04-06-2020; Accepted 23-11-2021

Access this article online

Website: https://knepublishing.com/index.php/JOVR

DOI: 10.18502/jovr.v17i1.10179

disorder presents with localized facial atrophy of the skin and the underlying tissue particularly in the frontoparietal area.^[1] En coup de sabre has been associated with a number of periocular and ocular manifestations. Periocular manifestations include enophthalmos and extraocular muscles and eyelids involvement. Ocular findings such as

This is an open access journal, and articles are distributed under the terms of the Creative Commons Attribution-NonCommercial-ShareAlike 4.0 License, which allows others to remix, tweak, and build upon the work non-commercially, as long as appropriate credit is given and the new creations are licensed under the identical terms

How to cite this article: Behboudi H, Zayeni H, Haji-Abbasi A, Moravvej Z, Azaripour E, Alizadeh Y, Soltani-Moghadam R. Coats'-like Response Associated with Linear Scleroderma. J Ophthalmic Vis Res 2022;17:135–139.

corneal alterations, cataract, iritis, and iris atrophy have also been reported.^[2, 3] We report a case of ECDS presenting with decreased vision in the ipsilateral eye diagnosed as a Coats'-like response.

CASE REPORT

A 12-year-old boy noticed painless vision loss in his left eye several days before. There was no history of visual disturbances and no family history of significant ocular disorders. He did not report any previous trauma and prior use of any medication. On physical examination, linear depressed scarring of the cutaneous and subcutaneous tissue of the left frontoparietal area was noted. This atrophic band of skin extended from the left eyebrow to the frontoparietal scalp [Figure 1]. His best-corrected visual acuity (BCVA) was 20/20 in the right eye and 20/200 in the left eye. The size of pupils was normal and there was no afferent pupillary defect. Ocular motility was within normal range. The intraocular pressure by applanation tonometry was 14 mmHg in both eves. On slit lamp examination, the anterior segment was normal in both eyes. Funduscopy of the left eye showed vitreous hemorrhage with severe exudation in the posterior pole and telangiectatic vessels and saccular aneurysms in the mid-peripheral and peripheral retina. The optic disc was normal. The right fundus examination was unremarkable. Para-clinical evaluations with spectral-domain optical coherence tomography (SD-OCT) and fundus fluorescein angiography (FFA) were performed. SD-OCT of the left macula revealed intraretinal fluid and marked exudates [Figure 2]. FFA demonstrated vascular tortuosity and multiple beading and fusiform aneurysms with distinct leakage in the mid-peripheral and peripheral regions. Areas of capillary nonperfusion with no neovascularization were noted. The fundus findings were compatible with Coats'like response. Corresponding rheumatologic consultation diagnosed his atrophic skin lesion as "en coup de sabre" (ECDS) a form of craniofacial linear scleroderma. Further examinations did not show any neurological signs or systemic involvement of scleroderma. Laboratory tests for antinuclear, anti-centromer, and ScI70 antibodies, erythrocyte sedimentation rate, and blood composition were normal.

The patient was scheduled for three monthly intravitreal injections of 1.25 mg/0.05 ml

On follow-up bevacizumab. examinations, there was a significant decrease in macular exudation and vitreous hemorrhage. Targeted laser photocoagulation was performed over the abnormal retinal vasculature. Macular SD-OCT demonstrated significant reduction of intraretinal fluid and exudates [Figure 3]. At 12-month followup examination, BCVA improved to 20/25 in the left eye. Fundus examination and repeated FFA showed moderate resolution of vascular beading and tortuosity with no evidence of peripheral neovascularization [Figure 4]. The patient was scheduled for ophthalmic visits every three months. After one year of follow-up, we noted a loss of visual acuity (BCVA: 20/32) and moderate recurrence of macular edema and exudation. The patient was subsequently treated with one session of intravitreal injection of 1.25 mg/0.05 ml bevacizumab. He is currently under routine ophthalmic and rheumatologic observation.

DISCUSSION

Craniofacial linear scleroderma known as "en coup de sabre" (ECDS) presents with contraction and stiffness of the frontal or parieto-frontal area forming a depressed lesion in the skin and subcutaneous tissue. [1] Various etiologies including trauma, radiotherapy, and autoimmunity have been proposed. [4] En coup de sabre usually affects children in the first decade and is predominantly seen in females. [5] Ocular manifestations is not common in localized scleroderma, however, it has been reported to occur in 14% of the patients with ECDS. [3] Eyelid and adnexal involvement are the most common periocular abnormalities. Also, anterior segment inflammation is reported as the most frequent ocular manifestation. [3]

In the present case, a boy with ECDS presented with ipsilateral vision loss. The specific clinical picture and FFA were in favor of a Coats'-like response which refers to a fundus with the similar clinical appearance of Coats' disease in the setting of other ocular or systemic disorders. Coats disease is defined as idiopathic retinal light bulb telangiectasias with intraretinal and/or subretinal exudation without appreciable retinal or vitreal traction. [6] The pathogenesis is believed to be related to the breakdown of blood—retinal barrier due to changes at the endothelial level and the presence of abnormal pericytes. [7]

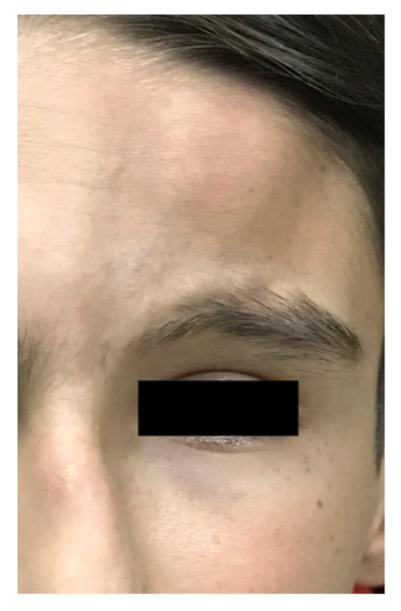

Figure 1. Photograph of the patient showing depressed left forehead skin lesion (en coup de sabre).

To the best of our knowledge, there have been only five previous reports of this Coats'-like response in patients with ECDS. [8–12] One of them resulted in exudative retinal detachment and severe vision loss in early childhood. [8] Unlike previous reports, our patient regained nearly normal vision following appropriate treatment. We believe that treatment with intravitreal anti-VEGF agents and/or laser photocoagulation may be beneficial for patients with Coats' like response. This treatment may halt or at least delay progression of the retinal abnormalities.

It is of value to mention progressive hemifacial atrophy (Parry–Romberg syndrome) which is a hemifacial atrophy mainly below the forehead

with an unknown etiology.^[13] Overlapping features of ECDS and ipsilateral hemifacial atrophy have been described in literature and it is thought that they may lie on the same spectrum.^[13] Coats'-like response has been reported in a number of cases with progressive hemifacial atrophy.^[14] The exact cause of this association remains undetermined; however, several theories have been suggested regarding the pathogenesis of scleroderma. The subclinical occlusive vasculitis can be caused by an inflammatory process with a probable autoimmune basis.^[15] Vascular abnormalities such as endothelial cells loss, increased vascular permeability, and defective angiogenesis have been recognized in linear

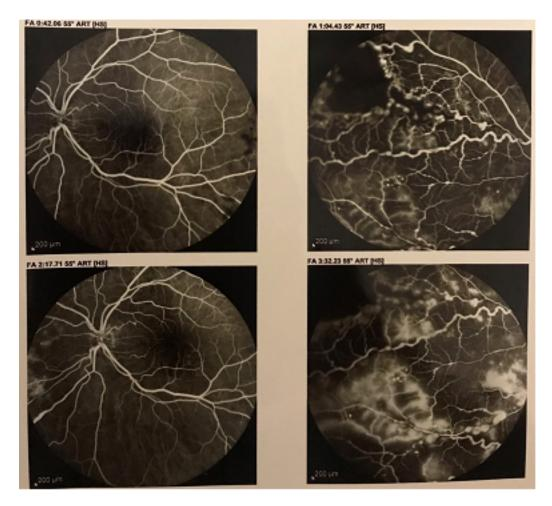

Figure 2. Fundus fluorescein angiography. Vascular tortuosity and fusiform aneurysms with leakage and non-perfusion areas in the mid-peripheral and peripheral regions.

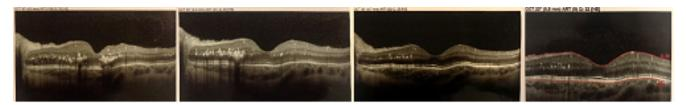

Figure 3. Macular optical coherence tomography at baseline, 3-month, 8-month, and 12-month visits (from left to right).

scleroderma. [16] It is hypothesized that systemic endothelial cell injury leads to the production of IFN α and subsequent tissue hypoxia and expression of VEGF. [15] Intracranial vascular abnormalities have also been reported in patients with linear scleroderma. Gunness et al described an ipsilateral brain cavernoma in a patient with localized scleroderma on the frontal side of scalp. [17]

We presume that the vascular, inflammatory, and immunological processes involved may explain the vascular telangiectasia, dilatation,

and leakage observed in Coats'-like response. Previous literature and the present case suggest that eyes as well as brain can be affected by linear scleroderma, which is commonly known as a limited skin disorder. Accordingly, we routine ophthalmologic examination advise including dilated funduscopy every three to four months in the first three years of presentation in patients with ECDS. Also, those presenting with visual complaints should be examined promptly. Pediatricians, dermatologists, and rheumatologists should be aware of the

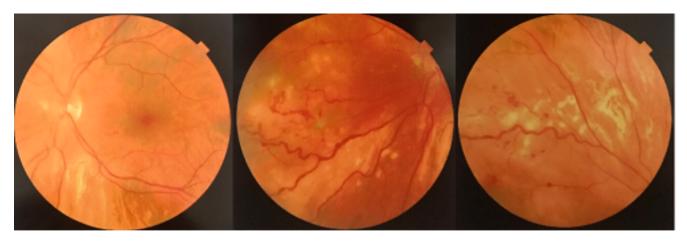

Figure 4. Fundus photograph at 12-month, showing reduced vascular tortuosity and beading.

possible ophthalmic disorders associated with ECDS.

Financial Support and Sponsorship

Nil.

Conflicts of Interest

There are no conflicts of interest.

REFERENCES

- Careta MF, Romiti R. Localized scleroderma: clinical spectrum and therapeutic update. An Bras Dermatol 2015;90:62–73.
- Segal P, Jablonska S, Mrzyglod S. Ocular changes in linear scleroderma. Am J Ophthalmol 1961;51:807–813.
- Zannin ME, Martini G, Athreya BH, Russo R, Higgins G, Vittadello F, et al. Ocular involvement in children with localised scleroderma: a multi-centre study. Br J Ophthalmol 2007;91:1311–1314.
- Peña-Romero AG, García-Romero MT. Diagnosis and management of linear scleroderma in children. Curr Opin Pediatr 2019;31:482–490.
- Orozco-Covarrubias L, Guzman-Meza A, Ridaura-Sanz C, Carrasco Daza D, Sosa-de-Martinez C, Ruiz-Maldonado R. Scleroderma 'en coup de sabre'and progressive facial hemiatrophy. Is it possible to differentiate them? *J Eur Acad Dermatol Venereol* 2002;16:361–366.
- Sen M, Shields CL, Honavar SG, Shields JA. Coats disease: an overview of classification, management and outcomes. *Indian J Ophthalmol* 2019;67:763.

- Recchia FM, Capone A. Coats' disease. In: Reynolds J, Olitsky S, editors. Pediatric retina. Berlin, Heidelberg: Springer; c2011. 235–243 p.
- Fledelius HC, Danielsen PL, Ullman S. Ophthalmic findings in linear scleroderma manifesting as facial en coup de sabre. Eye 2018;32:1688.
- 9. George MK, Bernardino CR, Huang JJ. Coats-like response in linear en coup de sabre scleroderma. *Retin Cases Brief Rep* 2011;5:275–278.
- Holl-Wieden A, Klink T, Klink J, Warmuth-Metz M, Girschick H. Linear scleroderma 'en coup de sabre'associated with cerebral and ocular vasculitis. Scand J Rheumatol 2006;35:402–404.
- Lenassi E, Vassallo G, Kehdi E, Chieng AS, Ashworth JL. Craniofacial linear scleroderma associated with retinal telangiectasia and exudative retinal detachment. J AAPOS 2017;21:251–254.
- 12. Neki A, Sharma A. Ipsilateral Coat's reaction in the eye of a child withen coup de sabre morphoea-a case report. *Indian J Ophthalmol* 1992;40:115.
- El-Kehdy J, Abbas O, Rubeiz N. A review of Parry-Romberg syndrome. J Am Acad Dermatol 2012;67:769–784.
- Bucher F, Fricke J, Neugebauer A, Cursiefen C, Heindl LM. Ophthalmological manifestations of Parry-Romberg syndrome. Surv Ophthalmol 2016;61:693–701.
- Fleming JN, Nash RA, Mahoney WM, Schwartz SM. Is scleroderma a vasculopathy? Curr Rheumatol Rep 2009;11:103–110.
- Zulian F, Vallongo C, Woo P, Russo R, Ruperto N, Harper J, et al. Localized scleroderma in childhood is not just a skin disease. Arthritis Rheum 2005;52:2873–2881.
- Gunness VRN, Munoz D, González-López P, Alshafai N, Mikhalkova A, Spears J. Ipsilateral brain cavernoma under scleroderma plaque: a case report. Pan Afr Med J 2019;32:13.