

Pigmentary Retinopathy and Chronic Subretinal Fluid Associated with Pseudoxanthoma Elasticum and Angioid Streaks

Matthew R. Starr, MD; Sophie J. Bakri, MD

Mayo Clinic Department of Ophthalmology, Rochester, MN, USA

J Ophthalmic Vis Res 2022; 17 (1): 152–155

PRESENTATION

We present the ophthalmic findings of a 57-yearold female with pseudoxanthoma elasticum who was initially diagnosed in her 20s after a biopsy of abnormal neck lesions. She began to develop visual problems decades later, but currently has no other related medical problems, including any evidence of coronary artery disease. Our patient complained of bilateral metamorphopsia but with preserved visual acuity of 20/25 in both eyes. In addition to the angioid streaks, the patient also had evidence of pigmentary changes at the posterior pole [Figures 1A-1B]. Optical coherence tomography imaging [Figures 1C-1F] revealed the presence of bilateral subretinal fluid, shaggy photoreceptors, and intraretinal hyperreflective material concentrated within the outer retina that was stable for five years [Figures 1 E & 1F].

DISCUSSION

Angioid streaks are breaks within a weakened Bruch's membrane. They are deep to the

Correspondence to:

Sophie J. Bakri, MD. Mayo Clinic, Department of Ophthalmology, 200 First St, Southwest, Rochester 55905, MN, USA. E-mail: bakri.sophie@mayo.edu

Received 23-07-2019; Accepted 02-04-2021

Access this article online

Website: https://knepublishing.com/index.php/JOVR DOI: 10.18502/jovr.v17i1.10183

neurosensory retina and typically bilateral, irregular, and emanate from the optic disc. Causes include Ehler–Danlos syndrome, Paget's disease, sickle cell, and other hemoglobinopathies, idiopathic, and pseudoxanthoma elasticum.^[1] Vision is typically not affected by angioid streaks unless patients develop choroidal neovascularization with resultant macular edema and retinal hemorrhages.^[2] Following our patient for 10 years (5 years with spectral domain OCT), she has never had any evidence of a choroidal neovascular complex on fluorescein angiography and thus it was concluded that the subretinal fluid was the result of malfunctioning retinal pigment epithelium due to the pigmentary changes at the posterior pole, a rare finding first described by Zweifel and colleagues in 2011, who concluded the fluid was due to a similar pathophysiology as pattern dystrophy.^[3] Clinicians should be aware of the ophthalmic manifestations of pseudoxanthoma elasticum which include angioid streaks which can lead to choroidal neovascularization and severe vision loss but also pigmentary changes at the posterior pole that can lead to chronic subretinal fluid and a milder effect on visual acuity.

How to cite this article: Starr and Bakri. Pigmentary Retinopathy and Chronic Subretinal Fluid Associated with Pseudoxanthoma Elasticum and Angioid Streaks . J Ophthalmic Vis Res 2022;17:152–155.

This is an open access journal, and articles are distributed under the terms of the Creative Commons Attribution-NonCommercial-ShareAlike 4.0 License, which allows others to remix, tweak, and build upon the work non-commercially, as long as appropriate credit is given and the new creations are licensed under the identical terms.

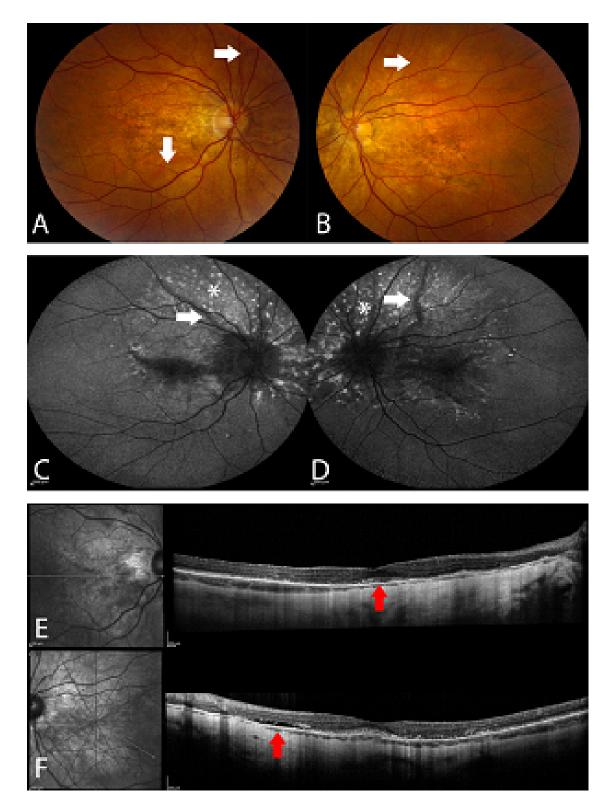

Figure 1. Fundus images (A) with bilateral hyperpigmented lines emanating from the discs, consistent with angioid streaks (white arrows). On FAF (B), the angioid streaks are easily appreciated (white arrows). Also seen are punctate areas of hyper- and hypo-FAF surrounding the disc and within the fovea (asterisks). The hyper-FAF lesions are felt to be accumulations of photoreceptor lipofuscin while the hypo-FAF lesions are thought to be related to subretinal drusenoid deposits. On OCT (C-F), there is evidence of bilateral subretinal fluid (red arrows) consistent with chronic RPE damage that are stable over five years (C & D images taken five years before E & F images).

Financial Support and Sponsorship

Nil.

Conflicts of Interest

There are no conflicts of interest.

REFERENCES

- 1. Clarkson JG, Altman RD. Angioid streaks. *Surv Ophthalmol* 1982;26:235–246.
- 2. Nakagawa S, Yamashiro K, Tsujikawa A, Otani A, Tamura H, Ooto S, et al. The time course changes of choroidal neovascularization in angioid streaks. *Retina* 2013;33:825–833.
- 3. Zweifel SA, Imamura Y, Freund KB, Spaide RF. Multimodal fundus imaging of pseudoxanthoma elasticum. *Retina* 2011;31:482–491.