Photo Essay



"Inverted Snowing-Cloud" Sign in Endogenous Candida Endophthalmitis

Pasha Anvari, MD; Reza Mirshahi, MD; Ahad Sedaghat, MD; Khalil Ghasemi Falavarjani, MD

Eye Research Center, The Five Senses Institute, Rassoul Akram Hospital, Iran, University of Medical Sciences, Tehran, Iran

ORCID:

Pasha Anvari: https://orcid.org/0000-0002-3765-4206

Abstract

Candida spp. is the most common cause of endogenous fungal endophthalmitis. The diagnosis of this rare disease is based on clinical findings supported by positive blood culture. Recently, it has been shown that optical coherence tomography (OCT) characteristic findings are beneficial in making a correct diagnosis of fungal infection in cases with endogenous endophthalmitis. The current photo-essay aims to highlight the role of OCT in diagnosis of Candida endogenous endophthalmitis where OCT imaging of one of the retinal lesions disclosed a pre-retinal hyper reflective lesion with overlying punctate vitreous opacities. We propose "inverted snowing-cloud" sign for this OCT pattern considering the resemblance of the vitreous opacities to snowflakes.

Keywords: Candida, Endogenous Endophthalmitis, Optical Coherence Tomography

J Ophthalmic Vis Res 2022; 17 (2): 303-305

Endogenous fungal endophthalmitis is a rare disease commonly affecting individuals with predisposing conditions such immunodeficiency, indwelling catheter, and prolonged hospitalization.^[1] Candida spp. is the leading cause of fungal endophthalmitis.[2] Observing typical fluffy lesions in the vitreous of a high-risk patient with positive bloodculture is diagnostic of Candida endogenous endophthalmitis.[3]

Correspondence to:

Pasha Anvari, MD. Eye Research Center, Rassoul Akram Hospital, Sattarkhan-Niaiesh St., Tehran 1445613131, Iran

E-mail: anvari.p@iums.ac.ir

Received: 18-08-2020 Accepted: 23-09-2021

Access this article online

Website: https://knepublishing.com/index.php/JOVR

DOI: 10.18502/jovr.v17i2.10807

The current photo-essay highlights the role of OCT in early diagnosis of Candida endogenous endophthalmitis. A 54-year-old man presented with gradual bilateral visual loss. He had a history of prolonged hospitalization for prostate abscess leading to the placement of a permanent urinary catheter, one week prior to the onset of visual symptoms. The corrected distant visual acuity was counting fingers at 1 m and 20/25 in the right and left eyes, respectively. Both eyes appeared to be silent on external examination despite significant anterior chamber reaction and hypopyon

This is an open access article distributed under the Creative Commons Attribution License, which permits unrestricted use, distribution, and reproduction in any medium, provided the original work is properly cited.

How to cite this article: Anvari P, Mirshahi R, Sedaghat A, Falavarjani KG. "Inverted Snowing-Cloud" Sign in Endogenous Candida Endophthalmitis. J Ophthalmic Vis Res 2022;17:303–305.

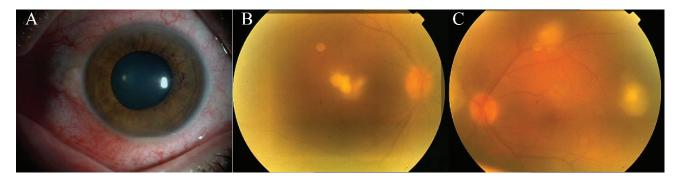

Figure 1. Slit photo of the left eye demonstrating minimal conjunctival injection despite the formation of the hypopyon in the anterior chamber (A). Fundus photo of both eyes showing multiple fluffy pre-retinal yellowish lesions with the involvement of the macular in the right eye (B & C).

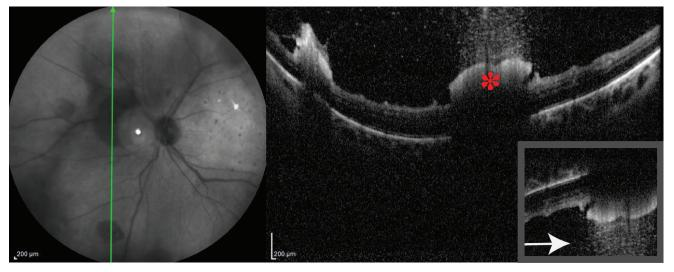

Figure 2. Optical coherence tomography (OCT) of one of the lesions in the left eye shows hyperreflectivity of the inner retina (asterisk) with posterior shadowing ("rain-cloud" sign) alongside vitreous aggregates extending to the vitreous cavity. In the inset, by inverting the image, the resemblance to a "snowing-cloud" becomes more evident with vitreous aggregates representing snowflakes (Asterisk).

[Figure 1A]. Vitreous cells were present in both eyes. Fundus examination revealed multiple yellowish pre-retinal fluffy lesions, one of which affected the fovea of the right eye [Figure 1B and 1C]. OCT imaging of the pre-retinal abscesses disclosed a hyperreflective lesion with posterior shadowing obscuring inner retinal layers. Inflammatory aggregates extending to the vitreous cavity from the lesion were evident [Figure 1].

We propose "inverted snowing-cloud" sign for this peculiar OCT pattern, as by inverting the image, the pre-retinal lesion resembles a white cloud with the vitreous aggregates representing the snowflakes. Previously, Invernizzi et al suggested "rain-cloud" sign as a characteristic feature in OCT of early intra-retinal lesions of Candida where the pre-retinal hyperreflective lesion and accompanying posterior shadowing represent "rain-cloud". Our proposed term (inverted snowing-cloud) incorporates the presence of a hyperreflective retinal lesion with overlying punctate vitreous opacities. More recently, Zhuang et al described four types of OCT manifestations of endogenous *Candida* endophthalmitis as type 1 representing subretinal lesions, type 2 lesions located in the inner retinal layers, type 3 lesions involving full-thickness macula, and type 4 as sub-inner limiting membrane lesions. [5]

It is worthwhile to mention that "inverted snowing-cloud" might not be characteristic for *Candida* endophthalmitis and can be observed in other localized retinochoroiditis diseases with

concurrent vitritis; further investigation of OCT findings of toxoplasma retinitis and endogenous *Aspergillus* endophthalmitis are warranted. Based on the vitreous culture and clinical and imaging findings, the diagnosis of *Candida* endophthalmitis was confirmed in our patient. In addition to systemic and intravitreal voriconazole, the patient underwent vitrectomy in both eyes.

Financial Support and Sponsorship

Nil.

Conflicts of Interest

There are no conflicts of interest.

REFERENCES

- Vaziri K, Pershing S, Albini TA, Moshfeghi DM, Moshfeghi AA. Risk factors predictive of endogenous endophthalmitis among hospitalized patients with hematogenous infections in the United States. Am J Ophthalmol 2015;159:498–504.
- Ness T, Pelz K, Hansen LL. Endogenous endophthalmitis: microorganisms, disposition and prognosis. *Acta Ophthalmol Scand* 2007;85:852–856.
- Sallam A, Lynn W, McCluskey P, Lightman S. Endogenous Candida endophthalmitis. Expert Rev Anti Infect Ther 2006;4:675–685.
- 4. Invernizzi A, Symes R, Miserocchi E, Cozzi M, Cereda M, Fogliato G, et al. Spectral domain optical coherence tomography findings in endogenous *Candida* endophthalmitis and their clinical relevance. *Retina* 2018;38:1011–1018.
- 5. Zhuang H, Ding X, Gao F, Zhang T, Ni Y, Chang Q, et al. Optical coherence tomography features of retinal lesions in Chinese patients with endogenous *Candida* endophthalmitis. *BMC Ophthalmol* 2020;20:52.