Original Article



Long-term Outcomes of Collagen Crosslinking for Early Keratoconus

Akbar Derakhshan, MD^{1,2}; Javad Heravian, MD^{3,4}; Milad Abdolahian, MS^{4,5}; Shahram Bamdad, MD⁵

¹Cornea Research Center, Mashhad University of Medical Sciences, Mashhad, Iran ²Khatam-Al-Anbia Hospital, Mashhad University of Medical Sciences, Mashhad, Iran ³Refractive Errors Research Center, Mashhad University of Medical Sciences, Mashhad, Iran ⁴Department of Optometry, School of Paramedical Science, Mashhad University of Medical Sciences, Mashhad, Iran ⁵Poostchi Ophthalmology Research Center, Shiraz University of Medical Sciences, Shiraz, Iran

ORCID:

Akbar Derakhshan: http://orcid.org/0000-0002-0217-0156 Shahram Bamdad: http://orcid.org/0000-0002-5609-016x

Abstract

Purpose: To evaluate the long-term outcomes of collagen crosslinking in early keratoconus.

Methods: Thirty eyes of twenty patients with early keratoconus were enrolled. Uncorrected visual acuity (UCVA), best spectacle corrected visual acuity (BSCVA), objective refraction, subjective refraction, corneal topography and pachymetry were assessed before and 3, 6, 12 months and 9 years after performing collagen crosslinking surgery.

Results: The patients' mean age was 31.2 ± 5.59 years at nine-year follow-up (range, 25–44 years). The means of preoperative UCVA and BSCVA were 0.57 \pm 0.34 and 0.15 ± 0.12 logMAR, respectively, and these values remained stable at the final follow-up (P = 0.990 and P = 0.227, respectively). The mean objective spherical equivalent decreased considerably from -6.00 ± 4.05 D preoperatively to -5.22 ± 3.71 D at the final follow-up (P < 0.05). The mean subjective spherical equivalent was -4.25 ± 2.87 D preoperatively and this value was stable at the last follow-up (P = 0.92). No considerable difference was found between the post- and preoperative mean objective cylinder values (P = 0.34). The mean subjective cylinder value changed significantly from -4.05 ± 1.85 D preoperatively to -3.1 ± 1.42 D at the final follow-up (P < 0.05). The mean central corneal thickness was 496.97 \pm 45.95 μ m preoperatively and this value was stable at nine-year follow-up (P=0.183). No significant difference was found between the pre- and postoperative mean maximum and mean minimum corneal curvature values (P = 0.429 and P = 0.248, respectively). There were no significant postoperative complications.

Conclusion: Corneal crosslinking in early keratoconus seems to be a safe procedure that can effectively stabilize UCVA, BSCVA, subjective SE and CCT, while improving objective spherical equivalent.

Keywords: Cornea; Collagen Crosslinking; Keratoconus

J Ophthalmic Vis Res 2021; 16 (2): 151–157

© 2021 DERAKHSHAN ET AL. THIS IS AN OPEN ACCESS ARTICLE DISTRIBUTED UNDER THE CREATIVE COMMONS ATTRIBUTION LICENSE | PUBLISHED BY KNOWLEDGE E

INTRODUCTION

Keratoconus is a bilateral, progressive, asymmetric, noninflammatory corneal ectasia. The cornea presumes a conical form due to its biomechanical instability leading to irregular astigmatism and reduction in visual quality. Treatment options available for increasing the visual acuity or/and halting the progression of keratoconus consist of spectacles, rigid gas permeable contact lenses, [1] collagen crosslinking, [2] intracorneal rings, [3] and keratoplasty. [4, 5] Corneal collagen crosslinking (CXL) has been introduced as a promising method for keratoconus management. It was frequently reported that CXL could effectively stabilize the keratoconus progression, with a good safety profile. [6–8]

In 2003, Wollensak et al pioneered CXL treatment post-op progression of keratoconus. In CXL, the interaction between the riboflavin and ultraviolet-A (UVA, 365 nm) results in crosslinking between the intracellular matrix and collagen of the stroma, overwhelmingly in the anterior 300 µm, leading to enhanced strength of the cornea.[8] Studies have indicated that collagen crosslinking leads to an increase of collagen fiber diameter^[10] and improves biomechanical stiffness^[11] by inducing increased covalent bond formation within or between collagen fibers in the corneal stroma.^[12] Some studies have demonstrated improvement in visual acuity, [9, 13-15] apical curvature of the cornea, [9, 16-18] contrast sensitivity improvement, [19, 20] and a decrease in refractive error. [9, 16, 17, 21] However, most of the studies have short follow-up period; therefore, this study aimed to assess the long-standing outcomes of CXL for early keratoconus.

METHODS

Our research was approved by Khatam al Anbia Hospital affiliated to Mashhad University of

Correspondence to:

Shahram Bamdad, MD. Department of Poostchi Ophthalmology, Zand St., Shiraz, Fars, Iran E-mail: shahrambamdad@yahoo.com

Received: 12-03-2020 Accepted: 01-01-2021

Access this article online

Website: https://knepublishing.com/index.php/JOVR

DOI: 10.18502/jovr.v16i2.9077

Medical Sciences. All steps of this study were based on the principles of the Declaration of Helsinki, and an informed consent was obtained from each subject after explaining the goals of the study. In this hospital-based prospective study, 32 eyes of 22 patients with early keratoconus were initially enrolled but 2 of them missed the follow-ups; therefore, we removed their data from this study. The diagnosis was performed based on video keratographic findings and all patients demonstrated progression before the surgery by longitudinal evaluation using corneal topography. The indications of keratoconus progression included an increase of 1.00 D or more in the cylindrical component of the manifest refraction, an increase of 1.00 D or more in the maximum corneal curvature, an increase of 0.50 D or more in the spherical equivalent (SE) manifest refraction in one year and a decrease of \geq 5% in the central corneal thickness in three consecutive topographies in six months. Pre- and postoperative evaluation after 3, 6, and 12 months and then 9 years of follow-up consisted of uncorrected visual acuity (UCVA) and best spectacle corrected visual acuity (BSCVA) measurement, ultrasonic pachymetry (Tomey, Erlangen, Germany), corneal computerized topography (Technomed, Baseweile, Germany), and slit lamp and fundus examinations. Corneal thickness <400 µm, herpetic keratitis history, and concurrent infectious or autoimmune disease were the exclusion criteria. All procedures were carried out by the same surgeon (AD) in our institute under sterile conditions. For performing the surgery, corneal epithelium was removed by mechanical debridement over 9.0 mm of the central region of the cornea following administration of the topical anesthesia. Then, the photosensitizing solution (0.1% riboflavin within 20% dextran) was instilled every 3 min for 30 min, after epithelial debridement following topical anesthesia and inserting a wire lid speculum. Riboflavin penetrated into the anterior chamber and corneal stroma completely and the penetration was checked by slit lamp examination.

This is an open access journal, and articles are distributed under the terms of the Creative Commons Attribution-NonCommercial-ShareAlike 4.0 License, which allows others to remix, tweak, and build upon the work non-commercially, as long as appropriate credit is given and the new creations are licensed under the identical terms.

How to cite this article: Derakhshan A, Heravian J, Abdolahian M, Bamdad S. Long-term Outcomes of Collagen Crosslinking for Early Keratoconus. J Ophthalmic Vis Res 2021:16:151–157.

Then, the UVA was irradiated on the cornea for 30 min (radiance of 3 mW/cm²), utilizing a 370 nm UVA double-diode light source. Over irradiating, the riboflavin solution was dropped every 5 min, and balanced salt solution was frequently applied intraoperatively to prevent dehydration of the cornea. Topical antibiotics were prescribed for five days along with tear substitutes for three to four weeks.

Data were analyzed using the SPSS.21 software (SPSS Inc., Chicago, Illinois, USA). Normality of the data was assessed using the Kolmogorov–Smirnov test. Comparisons were made using paired sample *t*-test. In all tests, *p*-values < 0.05 were considered significant.

RESULTS

Vision Outcomes

The mean age of patients was 31.2 ± 5.59 years at the nine-year follow-up period. The mean UCVA was 0.57 ± 0.34 logMAR preoperatively and it did not significantly change at the final follow-up examination (P = 0.990). No significant difference existed between the post- and preoperative mean BSCVA (P = 0.227). At the last follow-up, BSCVA improved at least one Snellen line in 11 eyes (36.66%) and remained stable in 9 eyes (30%); 10 eyes (33.33%) lost one line or more. The preand postoperative values are represented in Table 1. Figure 1 shows the UCVA and BSCVA stability following corneal CXL.

Refractive Results

The mean objective SE improved significantly from -6.00 ± 4.05 D preoperatively to -5.22 ± 3.71 D (P < 0.05) at the nine-year follow-up. No significant difference was found between the postand preoperative mean subjective SE (P = 0.92) and mean objective cylinder value (P = 0.348). The mean subjective cylinder value significantly changed from -4.05 ± 1.85 D preoperatively to -3.1 ± 1.42 D at the nine-year follow-up (P = 0.002). Figure 2 shows the changes in objective and subjective refraction.

Central Corneal Thickness

No significant difference was found between the preoperative and postoperative mean central corneal thickness (P = 0.183). Figure 3 shows the changes in the central corneal thickness.

Topographic Outcomes

No statistically significant difference was detected in the mean maximum (P = 0.429) and mean minimum corneal curvature (P = 0.248) at the nine-year follow-up. During the follow-ups, no macular and corneal abnormalities were observed.

None of the cases underwent repeated CXL.

DISCUSSION

Collagen crosslinking with riboflavin and UVA is a surgical technique used in the treatment of keratoconus. CXL is a surgical method utilized to improve the corneal rigidity, stabilize the corneal ectasia, and inhibit the progression of the keratoconus.^[5] Previous studies reported that collagen crosslinking improved visual, refractive, topographic and aberrometric values.[15, 16, 21-25] However, some challenges are associated with the long-term outcomes of CXL.[18, 21, 23, 26-28] Vinciguerra et al^[26] reported that UCVA and BSCVA significantly increased two years following al^[23] demonstrated Raiskup-Wolf et stabilization and improvement of the cornea during long-term period following CXL. Keratoconus stability in 44 eyes after a minimum follow-up of 48 months was reported by Caporossi et al. [21] O'Brart et al^[27] also showed that CXL was a safe and effective method used to stabilize the progression of the keratoconus over a long-term period. Hashemi et al^[28] reported halting of keratoconus progression up to five years of follow-up, while Wittig-Silva et al^[18] indicated improvements in maximum corneal curvature, UCVA, and BSCVA over a three-year follow-up period.

In our study, the stability of subjective SE was demonstrated similar to the reports by Wittig-Silva et al.^[29] and Grewal et al.^[30] However, Caporossi et al,^[31] Wollensak et al,^[9] and Vinciguerra et al.^[26] reported a decrease in subjective SE. In this study, the subjective SE and subjective astigmatism reduced significantly during the six-month follow-up and then gradually returned to the preoperative values. Significant changes in the cylinder values were reported at the first-year follow-up in some studies.^[32–34] Given the visual outcomes of the subjects in this study, there was no significant

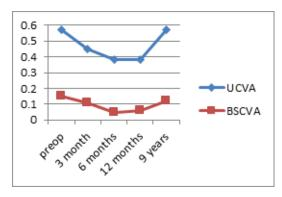

Figure 1. Stability of logMAR UCVA and logMAR BSCVA after corneal CXL.

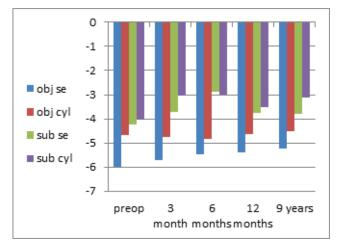

Figure 2. Changes in objective and subjective refraction (diopter).

difference between pre- and postoperative values of UCVA (P = 0.990) and BSCVA (P = 0.227). Our results showed that 40% of patients had improved UCVA and 40% had improved BSCVA, whereas only 43.33% lost lines of UCVA and 23.33% lost BCVA at the last follow-up. UCVA and BSCVA increased significantly in the first six months due to reduction in refractive error and corneal steepening. Caporossi et al^[31] proposed that a decrease in the coma aberration following morphologic symmetry leads to an increase in BCVA. In our study, UCVA and BSCVA gradually returned to the preoperative values between the 6th and 12th postoperative months. At the final follow-up, the UCVA and BSCVA did not change significantly compared with the preoperative values. Caporossi et al^[35] reported mean increases of +0.12 and +0.10 Snellen lines in UCVA and BCVA 48 months after CXL, respectively. In our research, 30 of 32 cases were followed-up for nine years, while only 11 of 286 eyes included in their study had completed visits during four years. A 96%

drop in the follow-up could lead to different results. Similarly, a study by Raiskup-Wolf et al^[23] revealed that only 5 out of 241 included eyes stayed in the study at six-year follow-up. One-year researches indicated that UCVA tended to increase during the first year after CXL.^[32, 33, 36] However, Asri et al reported no statistically significant changes.^[37] Our results also showed that BSCVA did not change significantly at the last follow-up. Some other researches demonstrated different results ranging from no change in BCVA at one-year follow-up^[37] to 1.26 Snellen lines^[9] and 0.1133 and 0.1832 logMAR increase in BCVA after CXL.

In this study, there were no statistically significant changes in CCT at any postoperative intervals. However, corneal thinning was reported in some studies. [28, 38] Greenstein et al [38] showed corneal thinning and return to the standard values during the first three months and the first one year after treatment, respectively. An early reduction in CCT was also reported by Hashemi et al [28] at the first postoperative month after an increment and

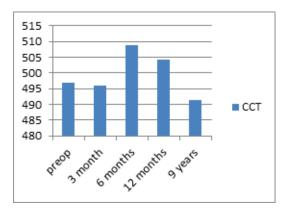

Figure 3. Changes in CCT (µm).

Table 1. Preoperative and postoperative patient data

Parameters	Preoperative	3-months postoperative	6-months postoperative	12-months postoperative	9-years postoperative
LogMAR UCVA P	0.57 ± 0.34	0.45 ± 0.34 $P < 0.05$	0.38 ± 0.32 $P < 0.05$	0.38 ± 0.33 $P < 0.001$	0.57 ± 0.37 P = 0.990
LogMAR BCVA P	0.15 ± 0.12	0.11 ± 0.10 $P < 0.05$	0.05 ± 0.06 P < 0.05	0.06 ± 0.07 $P < 0.05$	0.12 ± 0.12 $P = 0.227$
OBJ SE P	-6.00 ± 4.0	-5.71 ± 3.79 P = 0.09	-5.46 ± 3.44 P < 0.05	-5.40 ± 3.44 P < 0.05	-5.22 ± 3.71 P < 0.05
OBJ AST P	-4.68 ± 2.28	-4.75 ± 2.36 P = 0.37	-4.85 ± 2.03 P = 0.63	-4.64 ± 2.16 P = 0.42	-4.50 ± 2.06 P = 0.34
SUB SE P	-4.25 ± 2.87	-3.72 ± 3.01 P = 0.055	-2.88 ± 2.23 P < 0.001	-3.75 ± 2.83 $P = 0.001$	-3.8 ± 3.06 P = 0.09
SUB AST P	-4.05 ± 1.85	-3.04 ± 1.38 P < 0.05	-3.01 ± 1.48 P < 0.001	-3.52 ± 1.70 P < 0.05	-3.1 ± 1.42 $P < 0.05$
CCT p	496.97 ± 45.95	496 ± 17.10 $P = 0.21$	508.88 ± 18.44 P = 0.52	504.20 ± 26.18 P = 0.07	491.43 ± 37.98 P = 0.18
K-max p	51.92 ± 5.47	54.71 ± 6.16 P = 0.23	48.06 ± 1.30 P = 0.45	50.95 ± 4.46 P = 0.23	51.40 ± 4.40 P = 0.42
K-min p	46.63 ± 4.36	43.55 ± 3.25 P = 0.477	44.91 ± 1.93 P = 0.18	45.71 ± 4.05 P = 0.85	46.34 ± 4.56 P = 0.24

UCVA, uncorrected visual acuity; BCVA, best corrected visual acuity; LogMAR, logarithm of the minimum angle of resolution; OBJ, objective; SUB, subjective; SE, spherical equivalent; AST, astigmatism; CCT, central corneal thickness

achieving a plateau in this period; no alteration was reported following one and over five postoperative years. Caporossi et al^[21] and O'Brart et al^[27] reported that CT did not change significantly after long-term follow-up. Raiskup-Wolf et al^[23] showed an increase in CCT in the second year after CXL.

In our study, the steepest and flattest corneal curvatures following CXL did not change significantly at any interval after treatment. Our topographic results showed a mean decrease of 2.42 D in 56.6% of patients and a mean increase of 1.93 D in 43.33% of patients in the steepest corneal curvature at the last follow-up. A mean decrease

of 2.01 D was reported by Wollensak et al in the maximum curvature values after four years.^[9] A mean reduction of 2.10 D in minimum corneal curvature values after six months were reported by Caporossi et al.^[31] Raiskup-Wolf et al^[23] reported 2.68 D, 2.21 D, and 4.84 D reduction of corneal curvature in the first, second, and third years after CXL, respectively. Steepest corneal curvature was reported as a weak parameter for both efficacy of the CXL and the keratoconus progression.^[40] The reason is that the steepest curvature characterizes the steepest curvature of the anterior corneal surface taken from a little region and it is not

able to recognize the degree of ectasia; hence, keratoconus can progress without any change in the steepest corneal curvature.^[41]

In conclusion, we recommend the use of CXL for patients with early keratoconus. Our findings indicate that the CXL procedure is an effective and a safe method for the treatment of keratoconus within a long-term postoperative follow-up duration. However, more studies with larger sample size are required to confirm the effectiveness of CXL.

Acknowledgements

The authors thank Prof. Shokrpour for English editing of the paper.

Financial Support and Sponsorship

Nil.

Conflicts of Interest

None declared.

REFERENCES

- Mrazovac D, Barišić Kutija M, Vidas S, Kuzman T, Petriček I, Jandroković S, et al. Contact Lenses as the best Conservative Treatment of Newly Diagnosed Keratoconus-Epidemiological Retrospective Study. Coll Antropol 2014;38:1115–1118.
- 2. Cannon D, Foster C. Collagen crosslinking in keratoconus. *Invest Ophthalmol Vis Sci* 1978;17:63–65.
- Hellstedt T, Mäkelä J, Uusitalo R, Emre S, Uusitalo R. Treating keratoconus with Intacs corneal ring segments. J Refract Surg 2005;21:236–246.
- Richard JM, Paton D, Gasset AR. A comparison of penetrating keratoplasty and lamellar keratoplasty in the surgical management of keratoconus. Am J Ophthalmol 1978;86:807–811.
- Wood TO. Lamellar transplants in keratoconus. Am J Ophthalmol 1977;83:543–545.
- Spoerl E, Mrochen M, Sliney D, Trokel S, Seiler T. Safety of UVS-riboflavin cross-linking of the cornea. Cornea 2007;26:385–389.
- Wollensak G, Spoerl E, Seiler T. Stress-strain measurements of human and porcine corneas after riboflavin–Ultraviolet-A-induced cross-linking. *J Cataract Refract Surg* 2003;29:1780–1785.
- Greenstein SA, Fry KL, Hersh PS. In vivo biomechanical changes after corneal collagen cross-linking for 24. keratoconus and corneal ectasia: 1-year analysis of a randomized, controlled, clinical trial. Cornea 2012;31:21– 25.

- Wollensak G, Spoerl E, Seiler T. Riboflavin/ultraviolet-A-induced collagen crosslinking for the treatment of keratoconus. Am J Ophthalmol 2003;135:620–627.
- Wollensak G, Wilsch M, Spoerl E, Seiler T. Collagen fiber diameter in the rabbit cornea after collagen crosslinking by Riboflavin/UVA. Cornea 2004;23:503–507.
- Beshtawi IM, O'Donnell C, Radhakrishnan H. Biomechanical properties of corneal tissue after ultraviolet-A-riboflavin crosslinking. J Cataract Refract Surg 2013;39:451–462.
- Mencucci R, Marini M, Paladini I, Sarchielli E, Sgambati E, Menchini U, et al. Effects of riboflavin/UVS corneal cross—linking on keratocytes and collagen fibres in human cornea. Clin Experiment Ophthalmol 2010;38:49–56.
- Wollensak G, Spörl E, Mazzotta C, Kalinski T, Sel S. Interlamellar cohesion after corneal crosslinking using riboflavin and ultraviolet A light. Br J Ophthalmol 2011;95:876–880.
- Jankov II MR, Jovanovic V, Nikolic L, Lake JC, Kymionis G, Coskunseven E. Corneal collagen cross-linking. *Middle East Afr J Ophthalmol* 2010;17:21.
- Vinciguerra P, Albè E, Trazza S, Rosetta P, Vinciguerra R, Seiler T, et al. Refractive, topographic, tomographic, and aberrometric analysis of keratoconic eyes undergoing corneal cross-linking. Ophthalmology 2009;116:369–378.
- Hersh PS, Greenstein SA, Fry KL. Corneal collagen crosslinking for keratoconus and corneal ectasia: one-year results. J Cataract Refract Surg 2011;37:149–160.
- Padmanabhan P, Radhakrishnan A, Venkataraman AP, Gupta N, Srinivasan B. Corneal changes following collagen cross linking and simultaneous topography guided photoablation with collagen cross linking for keratoconus. *Indian J Ophthalmol* 2014;62:229.
- Wittig-Silva C, Chan E, Islam FM, Wu T, Whiting M, Snibson GR. A randomized, controlled trial of corneal collagen cross-linking in progressive keratoconus: threeyear results. Ophthalmology 2014;121:812–821.
- Lamy R, Netto CF, Reis RG, Procopio B, Porco TC, Stewart JM, et al. Effects of corneal cross-linking on contrast sensitivity, visual acuity, and corneal topography in patients with keratoconus. Cornea 2013;32:591–596.
- Szczotka LB, Barr JT, Zadnik K. A summary of the findings from the Collaborative Longitudinal Evaluation of Keratoconus (Clek) Study. Clek Study Group. Optometry 2001;72:574–584.
- Caporossi A, Mazzotta C, Baiocchi S, Caporossi T. Longterm results of riboflavin ultraviolet A corneal collagen cross-linking for keratoconus in Italy: the Siena Eye Cross Study. Am J Opthalmol 2010;149:585–593.
- 22. Koller T, Mrochen M, Seiler T. Complication and failure rates after corneal crosslinking. *J Cataract Refract Surg* 2009;35:1358–1362.
- 23. Raiskup-Wolf F, Hoyer A, Spoerl E, Pillunat LE. Collagen crosslinking with riboflavin and ultraviolet-A light in keratoconus: long-term results. *J Cataract Refract Surg* 2008;34:796–801.
- 24. Greenstein SA, Fry KL, Hersh MJ, Hersh PS. Higherorder aberrations after corneal collagen crosslinking for keratoconus and corneal ectasia. *J Cataract Refract Surg* 2012;38:292–302.

- 25. Greenstein SA, Fry KL, Hersh PS. Corneal topography indices after corneal collagen crosslinking for keratoconus and corneal ectasia: one-year results. *J Cataract Refract Surg* 2011;37:1282–1290.
- 26. Vinciguerra P, Albè E, Trazza S, Epstein D. Intraoperative and postoperative effects of corneal collagen crosslinking on progressive keratoconus. *Arch Ophthalmol* 2009;127:1258–1265.
- O'Brart DP, Kwong TQ, Patel P, McDonald RJ, O'Brart NA. Long-term followup of riboflavin/ultraviolet A (370 Nm) corneal collagen cross-linking to halt the progression of keratoconus. Br J Ophthalmol 2013;97:433–437.
- 28. Hashemi H, Seyedian MA, Miraftab M, Fotouhi A, Asgari S. Corneal collagen cross-linking with riboflavin and ultraviolet A irradiation for keratoconus: long-term results. *Ophthalmology* 2013;120:1515–1520.
- Wittig-Silva C, Whiting M, Lamoureux E, Sullivan LJ, Lindsay RG, Snibson GR. A randomized controlled trial of corneal collagen crosslinking in progressive keratoconus: preliminary results. *J Refract Surg* 2008;24:S720–S725.
- Grewal DS, Brar GS, Jain R, Sood V, Singla M, Grewal SP. Corneal collagen crosslinking using riboflavin and ultraviolet-A light for keratoconus: one-year analysis using scheimpflug imaging. J Cataract Refract Surg 2009;35:425–432.
- Caporossi A, Baiocchi S, Mazzotta C, Traversi C, Caporossi T. Parasurgical Therapy for keratoconus by riboflavin–ultraviolet type A rays induced cross-linking of corneal collagen: preliminary refractive results in an Italian study. *J Cataract Refract Surg* 2006;32:837–845.
- 32. Arbelaez MC, Sekito MB, Vidal C, Choudhury SR. Collagen cross-linking with riboflavin and ultraviolet-A light in keratoconus: one-year results. *Oman J Ophthalmol* 2009;2:33.

- Henriquez MA, Izquierdo Jr L, Bernilla C, Zakrzewski PA, Mannis M. Riboflavin/ultraviolet a corneal collagen crosslinking for the treatment of keratoconus: visual outcomes and Scheimpflug analysis. Cornea 2011;30:281–286.
- 34. El-Raggal TM. Sequential versus concurrent kerarings insertion and corneal collagen cross-linking for keratoconus. *Br J Ophthalmol* 2011;95:37–41.
- Caporossi A, Mazzotta C, Baiocchi S, Caporossi T, Denaro R. Age-related long-term functional results after riboflavin UVA corneal cross-linking. J Ophthalmol 2011;2011.
- 36. El-Raggal TM. Riboflavin-ultraviolet a corneal crosslinking for keratoconus. *Middle East Afr J Ophthalmol* 2009;16:256.
- 37. Asri D, Touboul D, Fournié P, Malet F, Garra C, Gallois A, et al. Corneal collagen crosslinking in progressive keratoconus: multicenter results from the French National Reference Center for Keratoconus. *J Cataract Refract Surg* 2011;37:2137–2143.
- 38. Greenstein SA, Shah VP, Fry KL, Hersh PS. Corneal thickness changes after corneal collagen crosslinking for keratoconus and corneal ectasia: one-year results. *J Cataract Refract Surg* 2011;37:691–700.
- 39. Chan CC, Sharma M, Wachler BSB. Effect of inferiorsegment intacs with and without C3-R on keratoconus. *J Cataract Refract Surg* 2007;33:75–80.
- Belin MW, Alizadeh R, Torres-Netto EA, Hafezi F, Ambrósio Jr R, Pajic B. Keratoconus expert meeting, London, 2014. J Kerat Ect Cor Dis 2014;3:141–158.
- 41. Mahmoud AM, Nuñez MX, Blanco C, Koch DD, Wang L, Weikert MP, et al. Expanding the Cone Location and Magnitude Index to include corneal thickness and posterior surface information for the detection of keratoconus. *Am J Ophthalmol* 2013;156:1102–1111.