

# **Complete Traumatic Luxation of the Eyeball**

Manpreet Singh<sup>1</sup>, MS, DNB, FAICO; Amandeep Singh Jassi<sup>2</sup>, MD; Manpreet Kaur<sup>1</sup>, MS; Pankaj Gupta<sup>1</sup>, MS

<sup>1</sup>Department of Ophthalmology, Advanced Eye Centre, Post Graduate Institute of Medical Education and Research, Chandigarh, India

<sup>2</sup>Department of Radiodiagnosis, Accuscan Diagnostic Centre, Mohali, Punjab, India

ORCID:

Manpreet Singh: https://orcid.org/0000-0003-2846-0597

#### Abstract

**Purpose:** To report the computed tomography features of a case with complete luxation of the globe after a road traffic accident.

**Case Report:** A 35-year-old male presented with pain, loss of vision, and bleeding from the left eye 48 hr after a road traffic accident. The ophthalmic examination of the left upper and lower eyelids showed edema with subcutaneous hematoma, crepitus, and complete blepharoptosis. On retracting the eyelids, the left eyeball was not visible and the patient was not able to perceive light. The left temporal region appeared filled with a soft, palpable globular structure situated beneath the temporalis muscle. A non-contrast computed tomography (NCCT) of the head and orbits showed a comminuted and displaced fracture of the floor, medial, and lateral orbital walls in addition to a displaced tripod fracture of the left zygomatic bone. The intact left eyeball was seen below the temporalis muscle without any optic nerve or extraocular muscle attachment. The virtual reality reconstruction highlighted a contributory supero-temporal defect in the bony orbit, which appeared large enough to accommodate the intact eyeball. **Conclusion:** The computed tomography of the orbits provided a detailed location of the luxated eyeball and provided guidance in further management of the case.

Keywords: Eyeball Displacement; Globe Luxation; Globe Subluxation; Ocular Trauma; Ophthalmic Trauma

J Ophthalmic Vis Res 2021; 16 (4): 688–690

#### **INTRODUCTION**

A complete luxation of the eyeball is a rare and devastating ophthalmic trauma, which is

#### **Correspondence to:**

Manpreet Singh, MS, DNB, FAICO. Department of Ophthalmology, Advanced Eye Centre, Post Graduate Institute of Medical Education and Research, Chandigarh 160012, India.

Email: drmanu83@gmail.com

Received: 16-07-2019 Accepted: 12-04-2021

Access this article online

Website: https://knepublishing.com/index.php/JOVR
DOI: 10.18502/jovr.v16i4.9760

occasionally accompanied by traumatic avulsion of the optic nerve and extraocular muscles.<sup>[1, 2]</sup> Morris et al explained this mechanism in three categories: direct impact, wedge effect, and leverfulcrum action.<sup>[2]</sup> Orbital computed tomography (CT) and magnetic resonance imaging revealed details of fractures, the location of the eyeball, optic nerve, and extraocular muscle attachments.<sup>[1, 2]</sup>

This is an open access journal, and articles are distributed under the terms of the Creative Commons Attribution-NonCommercial-ShareAlike 4.0 License, which allows others to remix, tweak, and build upon the work non-commercially, as long as appropriate credit is given and the new creations are licensed under the identical terms.

How to cite this article: Singh M, Jassi AS, Kaur M, Gupta P. Complete Traumatic Luxation of the Eyeball. J Ophthalmic Vis Res 2021;16:688–690.

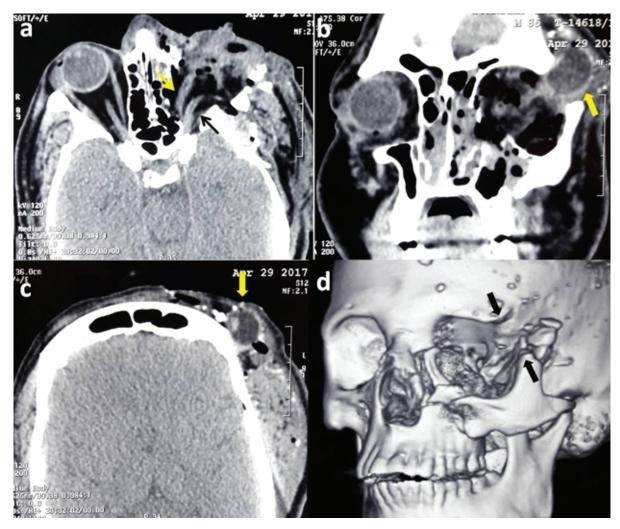

**Figure 1.** Computed tomography images of the orbit, brain, and 3D face reconstruction. (a) Axial scan illustrates left orbital fractures, pneumo-orbit, lost eyeball with transected medial rectus (yellow arrow), and optic nerve (black arrow). (b) The coronal section shows a luxated eyeball (yellow arrow) through the fracture space, pneumo-orbit, and left maxillary hemosinus. (c) The superior axial section shows the luxated eyeball beneath the anterior fibers of left temporalis muscle with air pockets and multiple small bone fragments. (d) The virtual reality image illustrates the left displaced tripod fracture of the zygomatic bone and a contributory wide bony space created (two black arrows).

# **CASE REPORT**

A 35-year-old male presented to ophthalmology emergency suffering with pain, loss of vision, and bleeding from his left eye for 48 hr after experiencing a road traffic accident whilst under the influence of alcohol. On presentation, the patient was calm, conscious, co-operative, and oriented to time, place, and person. His neurological examination was within normal limits. On ophthalmic examination, the right eye appeared normal with a visual acuity of 6/6. The left upper and lower eyelids were edematous with subcutaneous hematoma and complete blepharoptosis. Crepitus was felt on the palpating eyelids. On retracting the eyelids with a Desmarres retractor, the left eyeball was not visible, and the patient was not able to perceive light. The left temporal region appeared filled with a soft, palpable globular structure situated beneath the temporalis muscle.

A non-contrast computed tomography (NCCT) of the head and orbits was requested. The NCCT axial images revealed a comminuted and displaced fracture of the medial and lateral orbital walls [Figure 1a]. The coronal section also revealed a displaced tripod fracture of the left zygomatic bone and orbital floor [Figure 1b]. The intact left eyeball was seen below the temporalis muscle without any optic nerve or extraocular muscle attachment [Figure 1c]. The virtual reality reconstruction highlighted a contributory superotemporal defect in the bony orbit, which appeared large enough to accommodate the intact eyeball [Figure 1d].

After receiving informed consent, the removal of the eyeball from the sub-temporalis space was performed. Intraoperatively, the eyeball was found to be hypotonus with a surrounding purulent foul-smelling discharge. The outer scleral surface was necrosed and the cornea was opaque. No optic nerve or muscle stump was identified. The specimen was sent for histopathological and microbiological examination. An open reduction internal fixation surgery using mini-plates was performed for the tripod fracture repair and reconstruction of the bony orbital rim. In order to achieve the best possible cosmetic rehabilitation, a second-stage orbital volume restoration using a dense porous polyethylene spherical implant was planned, to be followed by a customized ocular prosthesis.

# DISCUSSION

A subluxated eyeball is routinely reposited back in the orbit, surgically or with Tse's maneuver spontaneous subluxation).<sup>[3]</sup> (for However. complete luxation of the eyeball accompanied with detachment of all recti and optic nerves justifies its removal, given its lost vitality and the presence of obvious future implications. The seven branches of muscular arteries, ciliary arteries (long - 2, short - 6 to 12) and the retinal artery, which contributes to the majority of the ocular blood supply, gets detached from the luxated eyeball. The loss of arterial blood supply initiates necrosis and enhances tissue infection. In our detailed published text entitled "subluxated globes", we have comprehensively covered the etiopathogenesis, clinical features, and management of this disastrous condition.<sup>[4]</sup> We pointed out that orbital imaging provides vital

information about the position of subluxated or luxated eyeballs, and the extent of surrounding tissue damage and orbital bone fractures.<sup>[4]</sup> The joint management of luxated eyeball cases by ophthalmologists, maxillo-facial surgeons, and neurosurgeons provides a holistic approach in achieving the best possible cosmetic and functional outcomes.

In summary, the CT used to assess this particular case of luxation provided valuable information in determining the location of the eyeball, the detachment of arteries, the presence of orbital fractures and ocular related injuries.

#### Acknowledgment

The authors are thankful to Dr. Kasturi Bhattacharjee, Head of Orbit & Ophthalmic Plastic Surgery, Sri Sankaradeva Nethralaya, Guwahati, Assam, India for her support and guidance.

# Financial Support and Sponsorship

Nil.

# **Conflicts of Interest**

There is no conflict of interest.

#### **REFERENCES**

- 1. Tucker B. Two cases of dislocation of the eyeball through the palpebral fissure. *J Nerv Ment Dis* 1907;34:391–397.
- Morris WR, Osborn FD, Fleming JC. Traumatic evulsion of the globe. Ophthal Plast Reconstr Surg 2002;18:261–267.
- 3. Tse DT. A simple maneuver to reposit a subluxed globe. *Arch Ophthalmol* 2000;118:410–411.
- Bhattacharjee K, Bhattacharjee H, Singh M, Dey D. Subluxated globes. In: Mukherjee B, Yuen H, editors. Emergencies of the orbit and adnexa. New Delhi: Springer; 2017, pp. 19–25.