

Majalah Kedokteran Gig

# **Dental Journal**

(Majalah Kedokteran Gigi) 2016 March; 49(1): 38–43

**Research Report** 

# The effect of combined *Moringa oleifera* and demineralized freeze-dried bovine bone xenograft on the amount of osteoblast and osteoclast in the healing of tooth extraction socket of Cavia cobaya

**Rostiny, Eha Djulaeha, Nike Hendrijantini,** and **Agus Pudijanto** Department of Prosthodontic Faculty of Dental Medicine, Universitas Airlangga Surabaya - Indonesia

### ABSTRACT

**Background:** Alveolar bone has an important role in providing support to teeth and dentures. Loss of support caused by alveolar resorption will cause functional and aesthetic problems. Preservation socket using bone graft is one way to maintain the dimensions of the alveolar bone. Moringa oleifera leaf can increase the activity of bone graft in the formation of new bone. **Purpose:** This study was aimed to evaluate the effect of combined Moringa oleivera leaf extract and demineralized freeze-dried bovine bone xenograft (DFDBBX) towards the formation of osteoblasts and osteoclasts in the tooth extraction sockets of cavia cobaya. **Method:** This study used 28 cavia cobayas divided into four groups. The combination of Moringa oleifera leaf extract and DFDBBX was inducted into the sockets of lower incisor tooth with certain dose in each group, ointment 1 containing PEG (a mixture of PEG 400 and PEG 4000) for control group, ointment 2 containing Moringa oleifera leaf extract and DFDBBX and PEG (at active subtance consentration of 0.5%) for group 1, ointment 4 containing Moringa oleifera leaf extract and DFDBBX and PEG (at active substance consentration of 2%) for group 3. paraffin block preparations were made for histopathology examination using hematoxylin eosin staining. **Result:** The results showed that there were significant differences of the number of osteoblasts and osteoclasts in the healing of tooth extract and DFDBBX at 2% cocentration can increase the number of osteoblasts and decrease osteoclasts in the healing of tooth extraction sockets of cavia cobaya.

Keywords: demineralized freeze-dried bovine bone xenograft; Moringa oleifera leaf; osteoblast; osteoclast

*Correspondence:* Rostiny, Department of Prosthodontics, Faculty of Dental Medicine, Universitas Airlangga. Jl. Mayjend. Prof. Dr. Moestopo 47 Surabaya 60132, Indonesia. E-mail: rostiny54@gmail.com

## INTRODUCTION

Alveolar bone has an important role in providing support to teeth and dentures.<sup>1</sup> Making dentures require sufficient structure and volume of alveolar bone as a buffer for removable dentures, fixed dentures and implant placement. Loss of the structure and volume of alveolar bone will affect stability, retention and comfort in the use of dentures in patients. This condition is usually caused by resorption process of alveolar bone due to mechanical factors, pathological processes, trauma on face and resorption process triggered by tooth extraction.<sup>2</sup> Therefore, it is essential to maintain alveolar ridge after tooth extraction. One of techniques aimed to maintain alveolar ridge after tooth extractions by using graft materials either with or without membrane.<sup>3,4</sup>

Graft materials are natural or synthetic subtances used to correct defect or deficiency in tissue by providing extra cellular matrix in the form of scaffold during bone regeneration process.<sup>5,6</sup> However, the use of graft materials in post-extraction sockets is still questionable because it can interfere with healing process in the socket when the socket will be used for the placement of implant.<sup>3,4</sup> The formation of new bone derived from graft materials moreover also depends on time, therefore a substance that can simulate the activity of the graft materials is needed to accelerate new bone formation process.<sup>7,8</sup>

Moringa oleifera, is a plant that has many benefits because it contains many nutritions, including vitamin C,  $\alpha$  and  $\beta$  tochoferol,  $\alpha$  and  $\beta$ -carotene, and 12 kinds of flavonoids including kaempferol and quercetin with high concentration.<sup>9</sup> Flavanoid compound serves as an anti-inflammatory, anti oxidants and osteoprotection.<sup>10-12</sup> Several other researchers even claim that Moringa oleifera plant can inhibit cyclooxygenase enzyme, prostaglandin synthesis and nitrous oxide production in macrophages cells induced by lipopolysacaride (LPS).<sup>12,13</sup>

Tooth extraction can cause trauma triggering inflammation. Inflammatory reaction is a sign of first activated defense cells.<sup>14</sup> This process occurs as a result of prostaglandin synthesis. This prostaglandin synthesis then will increase prostaglandin E2 (PGE2). PGE2 will directly lead to the increasing of osteoclast activity. In addition, macrophages infiltration as protection against infection will also be increased in the area of trauma and will induce nuclear factor kappa  $\beta$  (NF- $\kappa\beta$ ). Consequently, NF- $\kappa\beta$ will trigger the secretion of pro-inflammatory mediators, namely interleukin-1 (IL-1), interleukin 6 (IL-6) and tumor necrosis factor  $\alpha$  (TNF $\alpha$ ) to strength immune response and also accelerate metabolic process. Those pro-inflammatory mediators then can regulate the receptor activators of nuclear kappa  $\beta$  ligand (RANKL) to bind to the receptor activators of nuclear kappa (RANK) causing the increasing of the differentiation of pre-osteoclasts into osteoclasts, later accelerating bone resorption process.<sup>15</sup> In the healing process of the sockets after tooth extraction, osteoblast cells have been formed, derived from pluri-potential cells of periodontal ligament. This process indicates osteogenic function occured in the third week. In this week, cortical bone in the sockets will also remodel, and the crest of the alveolar bone will be rounded by the activity of osteoclastic resorption.<sup>16,17</sup> Based on the description above, therefore, this research is aimed to evaluate the effect of combine bonegraft and moringa leaf extract on the formation of osteoblasts and osteoclasts in the tooth extraction.

### MATERIALS AND METHOD

This was an experimental laboratory research using experimental animals with true experimental design (Post only control group design). Subjects in this research were healthy male Cavia cobayas weighed 300-350 grams, aged 3-3.5 months obtained from Biochemistry Laboratory unit of experimental animal, Faculty of Medicine, Universitas Airlangga. PEG is a compound serves as carrier for extract of Moringa oleifera leaf and DFDBBX, making them readily absorbed by human's body.

Twenty-eight Cavia cobaya were divided into four groups, each consisting of seven samples. Mixture of Moringa oleifera leaf extract, DFDBBX and PEG were made. Ointment 1 containing 25 grams of PEG (a mixture of PEG 400 and PEG 4000), ointment 2 containing 0.5 grams of Moringa oleifera leaf extract, 0.5 grams of DFDBBX and 99 grams of PEG (at active substance concentration of 0.5%), ointment 3 containing 0.5 grams of Moringa oleifera leaf extract 0.5 grams of DFDBBX and 49 grams of PEG (at active substance concentration of 1%), and ointment 4 containing with 0.5 grams of Moringa oleifera leaf extract, 0.5 grams DFDBBX and 24 grams of PEG (at active substance concentration of 2%).<sup>18</sup> Those ointments were applied on the tooth extraction sockets of lower left incisors of Cavia cobayas previously got anesthesia injection with ketamine. Ointment 1 was applied on the sockets in the control group, ointment 2, 3 and 4 were applied to the sockets in group 1, 2 and 3. On day 28<sup>th</sup>, all of those animals were killed and mandibular were taken and decalcified with EDTA solution for 30 days. Then, paraffin blocks were made and cut with rotary microtomes at 4 microns of thickness. Deparafinitation was conducted by dissolving them in xylol for 2 x 3 minutes. Residual xylol was washed with absolute alcohol 99%, 95%, 90%, 80%, and 70%, respectively for 2 x 1 minutes. The residual alcohol was washed with running water. HE staining was conducted for 30 seconds and then rinsed with water. Eosin staining was conducted for 1-2 minutes, and then washed with absolute alcohol 70%, 80%, 90%, 95%, and 99% for 2 x 3 minutes and with xylol for 2 x 2 minutes. Each preparation was closed with a cover glass previously dropped with Canadian balsam. Histology examination of osteoblasts and osteoclasts were done by using a light microscope at 400x magnification.<sup>18,19</sup> The data collected from the observation was analysed statistically. Kolmogorov Smirnov test, Levene test and one way Anova were done, followed with multifactorial comparison test using Tukey-HSD.

## RESULTS

It can be seen that the highest mean number of osteoblast cells was in the group treated with the active substance concentration of 2%, while the lowest in the control group. Furthermore, the highest mean number of osteoclasts was in the control group, while the lowest was in group 3 treated with the active substance concentration of 2% (Figure 1). The increased number of osteoblasts and the decreased of osteoclasts in the control group and the treatment groups can be seen in Figure 2 and 3.

In addition, the results of normality test showed that the

Dental Journal (Majalah Kedokteran Gigi) p-ISSN: 1978-3728; e-ISSN: 2442-9740. Accredited No. 56/DIKTI/Kep./2012. Open access under CC-BY-SA license. Available at http://e-journal.unair.ac.id/index.php/MKG DOI: 10.20473/j.djmkg.v49.11.p37-42

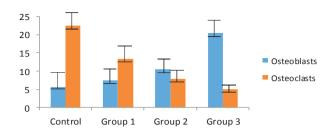

Figure 1. Graph of the mean and standard deviation of the number of osteoblasts and osteoclasts.

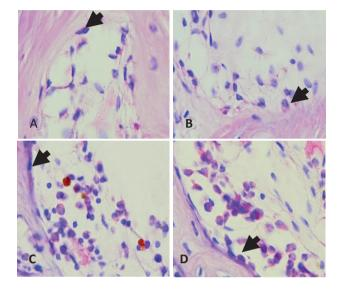

Figure 2. Description of osteoblast cells as a result of HE examination with a light microscope at 400x magnification. A) control group; B) group 1; C) group 2; and D) group 3. The number of osteoblasts was different among the groups, getting increased from control group to group 3. (Arrow heads indicate osteoblast).

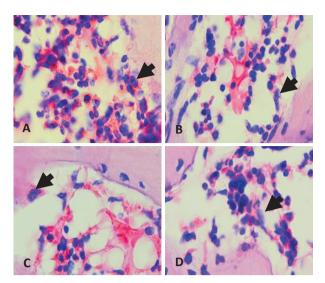

Figure 3. Description of osteoclast cells as a result of HE examination with a light microscope at 400x magnification. A) control group; B) group 1; C) group 2; and D) group 3. The number of *osteoclasts* was different among the groups, getting decreased from control group to group 3. (Arrow heads indicate osteoclast).

distribution of data in all groups of osteoblasts was normal (p = 0.160). Based on the results of homogenity test, it is also known that the variance of data obtained from those groups was homogeneous (p = 0.975). It was shown that all data in the groups of osteoclasts was normally distributed (p = 0.395) with homogeneous variance (p = 0.083). The results of Anova test showed that there were significant differences among the treatment groups (p < 0.05). The results of multiple comparison using, Tukey HSD test (Table 1).

Showed that there was no significant difference of the

Tabel 1. Results of Tukey HSD test on the number of osteoblasts and osteoclasts in each treatment group

		Control	Group 1	Group 2	Group 3
Osteoblasts	Control	-	-	*	*
	Group 1	-	-	*	*
	Group 2	*	*	-	*
	Group 3	*	*	*	-
Osteoclasts	Control	-	*	*	*
	Group 1	*	-	*	*
	Group 2	*	*	-	-
	Group 3	*	*	-	-

\*= No significant difference (p<0.05)

Note: Control: Control group; group 1: at active substance concentration of 0.5%; group 2: at active substance concentration of 1%; Group 3: at active substance concentration of 2%.

number of osteoblasts between control group and group 1. While there were significant differences in the number of osteoblasts between control group and both group 2 and group 3. There were also significant differences of the number of osteoblasts between group 1 and both group 2 and group 3. Similarly, there were significant differences in the number of osteoblasts between group 2 and control group, and also between group 1 and group 3. There were significant differences of the number of osteoblasts between group 3 and the other treatment groups.

The result of Tukey HSD showed that there was a significant difference in the number of osteoclasts between the control group and all of those treatment groups. There were significant differences of the number of osteoclasts between group 1 and the control group, and also between group 2 and group 3. It is also known, furthermore, that there were significant differences between group 2 and both the control group and group 1. Nevertheless, there was no significant difference between group 2 and group 3. It also shows that there were significant difference between group 2 and group 3. It also shows that there were significant differences between group 3 and group 3. It also shows that there were significant differences between group 3 and both the control group and group 1. There was no significant difference between group 3 and group 2.

### DISCUSSION

Based on data analysis, the mean number of osteoblast cells was getting increased from the control group to group 3. It is also known that based on the results of one way Anova test, there was a significant difference of the number of osteoblast cells among the treatment groups. It indicates that the combination of Moringa oleifera leaf extract and both PEG and DFDBBX can influence the formation of osteoblasts in the tooth extraction sockets. Similarly, a previous research also claims that Moringa oleifera leaf extract has osteogenic effects.<sup>20,21</sup> A compound playing a role in this condition is flavonoid, especially kaempferol and quercetin. Osteogenic effects derived from flavonoid can be detected from the increasing of alkaline phosphatase (ALP) enzym in cultured osteoblast cells. In addition to the increasing of ALP, ethanol derived from Moringa oleifera leaf extract can also improve other remodelling bone markers, namely calcium serum and phosporus serum.<sup>22</sup> ALP playing a role in mineralization process is aimed to create alkaline atmosphere in osteoid tissue formed, as a result, calcium can be easily deposited in the tissue.<sup>23</sup> Meanwhile, specific ALP plays a role to make bone synthesized into osteoblasts and reflects osteoblast cell activities during bone formation.<sup>24</sup> In addition to osteogenic effects, kaempferol also has estrogenic effects. Kaempferol can bind to estrogen receptors in osteoblasts. Kaempferol through the estrogen receptors then can increase biomarkers of osteoblast differentiation, such as ALP and osteoblastic genes transcription, namely collagen type 1, osteocalsin and osteonectin.20

Another cause of the condition is by the participation of a graft material combined with Moringa oleifera leaf extract. A graft material used in this study is DFDBBX, a kind of xenograft produced by Batan. Xenograft is useful to stimulate the proliferation of osteoblasts, fibroblasts and endothelial cells.<sup>25</sup> Xenograft also has an ability to regenerate tissue osteoconductively because it has inner surface properties, porosity, calcium ratio, and mineral factors, such as hydroxyapatite owned by bovine similar to human bone minerals.<sup>26</sup> DFDBBX plays a role as osteo conductor in osteoinduction.<sup>27</sup> But, inorganic materials derived from this graft can make the attachment and proliferation of osteoblasts to form bone.<sup>15</sup>

Unlike the number of osteoblast cells, the highest number of osteoclasts in this research was in the control group treated with only the administration of PEG on the tooth extraction sockets. Meanwhile, the lowest number of osteoclasts was in Group 3 treated with the administration of the active substance concentration of 2%. The decreasing of the number of osteoclasts is caused by kaempferol and quercetin contained in Moringa oleifera leaf extracts playing an important role as anti-inflamation. In inflammatory reaction triggered by tooth extraction, pro inflammatory mediators are released from macrophages in the form of cytokines, including IL-1, IL-6, TNFa and prostaglandin E2 (PGE2). These components then will stimulate the formation of osteoclasts either directly or indirectly. PGE2 can directly induce vascular changes in inflammation process, and also induce bone resorption in the absence of inflammatory cells with a few of multinucleated osteoclasts when attached directly to the surface of bone.<sup>28</sup> Cytokine then is produced by macrophages as a process of bone destruction, namely IL-1 that can improve the regulation of RANKL in osteoblasts. RANKL binds to RANK as the initial process of bone destruction. The increasing of osteoclast differentiation process is influenced by the increasing of RANK fusion on the precursor of the surface of osteoclasts, resulting in bone resorption.<sup>29</sup>

Moringa oleifera leaf, contains the large amount of flavonoids, namely kaempferol and quercetin.<sup>30</sup> Flavonoids can be used in all inflammatory conditions because they can inhibit cyclooxygenase2 enzyme playing a role in the formation of inflammatory mediators derived from arachidonic acid. It can also inhibit the release of histamine by mast cells in basophils that have anti-inflammatory effects.<sup>31,32</sup> The effects of this enzyme then will reduce a number of pro-inflammatory mediators, such as IL-1, IL-6 and TNFa. Kempferol and quercetin activities can also directly inhibit TNFa activity and RANKL expression.<sup>33</sup> Both of these flavonoids have a tendency to bind atoms or act as scavenging for free radical atoms, so reactive oxygen species (ROS) can not be formed redundantly. ROS can stimulate phosphorylation process of inhibitor kappa  $\beta$  (IK $\beta$ ), which serves to bind NF $\kappa\beta$ , so it can be inactive in cytoplasm. If IK $\beta$  is phosphorylated, the bond of the bond IK $\beta$  and NF $\kappa\beta$  will be separated, so NF $\kappa\beta$  becomes active and moves to cell nucleus. This process is called activation process of NF $\kappa\beta$ . Therefore, with the barriers of

Dental Journal (Majalah Kedokteran Gigi) p-ISSN: 1978-3728; e-ISSN: 2442-9740. Accredited No. 56/DIKTI/Kep./2012. Open access under CC-BY-SA license. Available at http://e-journal.unair.ac.id/index.php/MKG DOI: 10.20473/j.djmkg.v48.i4.p173i176

flavanoids in forming ROS, the activation of NF $\kappa\beta$  will also be inhibited.<sup>34</sup> NF $\kappa\beta$  is known as gene transcription that will induce the formation of pro-inflammatory cytokines, such as TNF $\alpha$ . As mentioned before, TNF $\alpha$  and RANKL are precursors of osteoclast cell maturation playing a role in bone resorption. In addition, quercetin is also able to inhibit differentiation and activation as well as to induce apoptosis of osteoclast cells.<sup>35,36</sup> Thus, in this research, it is known that Moringa oleifera leaf extract can reduce the number of osteoclasts, but on the other hand it can increase the number of osteoblasts. This is caused by the suppression phase of differentiation terminal of osteoclasts, so the formation of pre-osteoblast cells become more accelerated.

The combination extract of *Moringa* and DFDBBX accelerates bone formation due to its good compatibility and osteoconductivity. Accelaretion of bone regeneration mechanically might be caused by combination substanced which acts as scaffold, stabilizing blood clot and preventing epithelia from growing inward the socket, while biologically the subtances provide extra minerals.<sup>37</sup> Combination of subtances could be caused resorption and gradation in formation of new bone so that enabling osteocompetent penetration and endothelial cells and vascularization in order to accelerate new bone formation.<sup>38</sup> It can be concluded that the combination of *Moringa* oleifera leaf extract and DFDBBX at 2% cocentration can increase the number of osteoblasts and decrease osteoclasts in the healing of tooth extraction sockets of cavia cobaya

### REFERENCES

- Allegrini S Jr, Koening B Jr, Allegrini MR, Yoshimoto M, Gedrange T, Fanghaenel J, Lipski M. Alveolar ridge sockets preservation with bone grafting–Review. Ann Acad Med Stetin 2008; 54(1): 70–81.
- Irinakis T. Rationale for socket preservation after extraction of a single-rooted tooth when planning for future implant placement. J Can Dent Assoc 2007; 72(10): 917–22.
- Nevins M, Camelo M, De Paoli S, Friedland B, Schenk RK, Parma-Benfenati S, Simion M, Tinti C, Wagenberg B. A study of the buccal wall of extraction socket of teeth with prominent roots. Int J Periodontics Restorative Dent 2006; 26(1): 19-20.
- Oghli AA, Steveling. Ridge preservation following tooth extraction: A comparison between a traumatic extraction and socket seal surgery. Quint Int 2010; 4(7): 605-9.
- Gark K, Lynch SE, Robert G, Robert EM. Tissue engineering applications in maxillofacial surgery and periodontics. Illinois: Quintessence Public Inc; 1999. p. 83-9.
- Weiss CM, Weis A. Principle and practice of implant dentistry. 1<sup>st</sup> ed. United State of America: Mosby Inc; 2001. p. 659.
- Baharuddin NA, Kamin S, Samsuddin AR. The use of demineralized freeze-dried bovine bone xenograft in reducing post surgical periodontal pocket depth. Annals of Dentistry. University of Malaya 2003; 10: 33-6.
- Nevins M, Camelo M, De Angelis N, Hanratty JJ, Khang WG, Kwon JJ, Rasperini G, Rocchietta I, Schupbach P, Kim DM. The clinical and histological efficacy of xenograft granules for maxillary sinus floor augmentation. Int J Periodontics Restorative Dent 2011; 31(3): 227-35.
- Copin JA. Study of the nutritional and medicinal values of *Moringa* oleifera leaves from sub-saharan Africa: Ghana, Rwanda Senegal and Zambia. Thesis. The State University of New Jersey: Graduate School-New Brunswick Rutgers; 2008. p. 5-99.

- Kasolo JN, Bimenya GS, Ojok L, Ochieng J, Ognel JW. Phytochemical and uses of *Moringa oleifera* leaves in Ugandan rural communities. Journal of Medicinal Plants Research 2010; 4(9): 753-7.
- Patel C, Rangrez A, Parikh P. The anti-osteoporotic effect of Moringa oleifera on osteoblastic cells: SaOS2. Journal of Pharmacy and Biological Sciences 2013; 5(2): 10-7.
- Coppin JW, Xu Y, Chen H, Pan MH, Ho CT, Juliani R, Simon JE, Wu. Determination of flavonoid by LC/MS anti inflammatory activity in Moringa oleifera. Journal of Functional Foods 2013; 5: 1892-9.
- Araújo LC, Aguiar JS, Napoleão TH, Mota FV, Barros AL, Moura MC, Coriolano MC, Coelho LC, Silva TG, Paiva PM. Evaluation of cytotoxic and anti-inflammatory activities of extracts and lectins of Moringa oleifera seeds. PLoS One 2013; 8(12): e81973.
- Weijen FV, Actqua D, Slot DE. Alveolar bone dimensional changes of post-extraction sockets in humans: a systematic review. J Clin Periodontol 2009; 36(12): 1048-58.
- 15. Yustina AR, Suardita K, Agustin D. Peningkatan jumlah osteoklas pada keradangan periapikal akibat induksi lipopolisakarida porphyromonas gingivalis (Suatu penelitian laboratories menggunakan tikus). Journal Biosains 2012; 14(3): 140-4.
- Ghom A, Mhaske S. Textbook of oral phatology.1<sup>st</sup> ed. New Delhi, India: Jaypee Brothers Medical Publisher Ltd; 2009. p. 86-7.
- Rajendran S. Textbook of oral phatology. 6<sup>th</sup> ed. India: Elseiver; 2010. p. 599-60.
- Kresnoadi U, Rahayu RP. The influence of Aloe vera BNP 2 expression and amount of osteoblast of alveolar bone induced into tooth extraction socket (Cavia Cobaya). Journal of Biological Researches 2014; 19(2): 2-10.
- Vindani D. Efektivitas kombinasi ekstrak Jinten Hitam (Nigella Sativa) dan Graft terhadap peningkatan osteoblas tulang alveol pada Cavia Cobaya. Thesis. Surabaya: Pendidikan Dokter Gigi Spesialis Universitas Airlangga; 2013. p. 24-35.
- Jiang Yang Guo, Chiyan Choi, Yuzhong Zheng, Ping Chen, Tingxia Dong, Zheng-Tao Wang, Günter Vollmer, Taiwai Lau, Wah-keung Tsim. Kaempferol as a flavonoid induces osteoblastic differentiation via estrogen receptor signaling. Chinese Medicine 2012; 7(10): 1-7.
- Yamaguchi M. The osteogenic effect of bioactive flavonoid p-hydroxycinnamic acid: development in osteoporosis treatment. OA Biotechnology 2013; 01: 2(2): 15.
- 22. Jiaying G. Mechanistic studies on the osteogenic effects of dietary flavonoids in cultured osteoblasts: potential drug development against osteoporosis. Thesis. Hong Kong: Hong Kong University of Science and Technology; 2011. p. 146-50.
- 23. Thomas SDC. Bone turnover markers. Aust Prescr 2012; 35: 156-8.
- Yudaniayanti IS. Aktifitas alkaline phosphatase pada proses kesembuhan patah tulang femur dengan terapi CaCO3 dosis tinggi pada tikus jantan. Media Kedokteran Hewan 2008; 21(1): 15-8.
- Gupta R, Pandit N, Malik R, Sood S. Clinical and radiological evaluation of an osseous xenograft for the treatment of infrabony defects. J Can Dent Assoc 2007; 73(6): 513.
- Baharuddin NA, Kamin S, Samsuddin AR. The original article use of demineralized freeze-dried bovine bone xenograft in reducing post-surgical periodontal recession. Annals of Dentistry. University of Malaya 2005; 12: 37–40.
- Purnomo A, Adji D. Ekspresi bone morphogenetic protein-2 untuk mengukur efektivitas biomaterial freeze dried bovine bone xenograft (FDBBX) sebagai bahan penyambung tulang. Jurnal Sain Veteriner 2012; 30(1): 1-6.
- Khan SN, Cammisa FP Jr, Sandhu HS, Diwan AD, Girardi FP, Lane JM. The biology of bone grafting. J Am Acad Orthop Surg 2005; 13(1): 77-86.
- Takanyangi. Ostoimunology: Share mechanism and crosstalk between the immunes and bone system. 7<sup>th</sup> ed. Tokyo: Nature Publishing Group; 2007. p. 292-302.
- Sreelatha S, Jeyachitra A, Padma PR. Antiproliferation and induction of apoptosis by Moringa oleifera leaf extract on human cancer cells. Food Chem Toxicol 2011; 49(6): 1270-5.

- Thorne research. 2000. Alternative medecine review. Vol.3(2). Available from: www.thorne.com/altmedrev/.fulltex/3/2/140.pdf. Accessed on 10 may 2015.
- 32. Della L. Anti inflammatory activity of benzopyrones that are inhibitors of cyclo and lipo-oxygenase. Pharmacological Ressearch Communications 2001; 20: 91-4.
- 33. Amijaya APP, Murwani S, Wardhana AW. 2012. Efek ekstrak air daun kelor (*Moringa Oleifera*) terhadap kadar tumor necrosis factor Alpha (TNFα) dan gambaran histopatologi sel endotel arteri coronaria pada tikus putih (*Rattus Norvegicus*) yang diberi diet Aterogenik. Program Studi Pendidikan Dokter Hewan. Program Kedokteran Hewan. Universitas Brawijaya. 1-12. Available from: http://pkh.ub.ac.id/wp-content/uploads/2012/10/0911310033-Ari Purnamasari P.pdf. Accessed on 9 may 2015.
- 34. Wihastuti TA, Sargowo D, Rohman MS. Efek ekstrak daun kelor (Moringaoleifera) dalam menghambat aktifasi NfkB, ekspresi TNFα dan ICAM-1 pada HUVECS yang dipapar LDL teroksidasi. Jurnal Kardiologi Indonesia 2007; 28: 181-8.

- 35. Wattel A, Kamel S, Mentaverri R, Lorget F, Prouillet C, Petit JP, Fardelone P, Brazier M. Potent inhibitory effect of naturally occuring flavonoids quercetin and kaempferol on in vitro osteoclastic bone resorption. Biochem Pharmacol 2003; 65: 35-42.
- 36. Woo JT, Nakagawa H, Notoya M, Yonezawa T, Udagawa N, Lee IS, Ohnishi M, Hagiwara H, Nagai K. Quercetin suppresses bone resorption by inhibiting the differentiation andivation of osteoclast. Biol Pharm Bull 2004; 27(4): 504-9.
- 37. De Risi V, Clementini M, Vittorini G, Mannocci A, De Sanctis M. Alveolar ridge preservation techniques, A systematic review and meta- analysis of histological and histomorphometrical data. Clin Oral Implants Res 2015; 26(1): 50-68.
- Logeart-Avramoglou D, Anagnostou F, Bizios R, Petite H. Engineering bone chalanges and obstacles. J Cell Mol Med 2005; 9(1): 72-84.