Content available at: https://www.ipinnovative.com/open-access-journals

Panacea Journal of Medical Sciences

Journal homepage: www.ipinnovative.com

Case Report Amulet in penile tract- A case study

Sudhir Singh^{1,*}

PUB

¹Dept. of Plastic Surgery, Getwell Hospital, Varanasi, Uttar Pradesh, India

ARTICLE INFO

Article history: Received 06-05-2020 Accepted 08-06-2020 Available online 26-08-2020

Keywords: Amulet Foreign body self inserted in penile urethra Psychiatric selferotism

1. Introduction

The insertion of extraneous objects into penile tract or lower genital tract looks unusual but has been found well documented practice in medical literature.¹⁻³ It occurs during pathological masturbation, intoxication, or as a result of psychiatric disturbance. The foreign body may disappear into the urethra or remain visible at the meatus. Some times its removal becomes difficult even in those having portion of foreign body visible at the meatus.⁴ There is varied clinical presentation of urethral foreign body. If the object has disappeared into the urethra then increased urinary frequency, dysuria, poor stream, haematuria, and urinary retention are the usual symptoms.⁵ The possibility of a retained urethral foreign body can be answered by getting plain radiography of the genitourinary tract done.⁶ I present a rare case of a metal amulet which is worn on the waist by thread was self inserted in penile urethra

2. Case Study

* Corresponding author.

A forty-years-old man presented with haematuria, dysuria and now with retention with full urinary bladder and pain.

> Insertions of foreign bodies in lower genital tract is very unusual and different types of foreign materials have

E-mail address: s.sulekha@gmail.com (S. Singh).

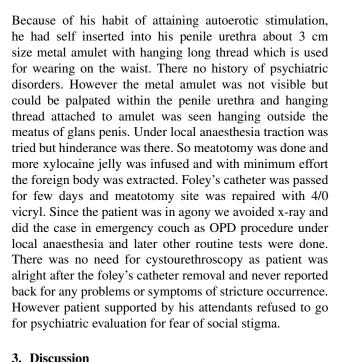



ABSTRACT

We do get strange cases of self insertion of foreign bodies in the penile urethra. It is very difficult to know the reason for inserting variety of objects. Here this case needs discussion due to extreme rarity and strangeness of getting a metal amulet with the attached hanging thread inserted inside the penile urethra.

© 2020 Published by Innovative Publication. This is an open access article under the CC BY-NC license (https://creativecommons.org/licenses/by-nc/4.0/)

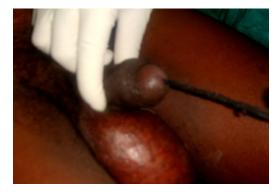

Fig. 1: Pre operative foreign body metal amulet attached to thread is self inserted inside the penile urethra

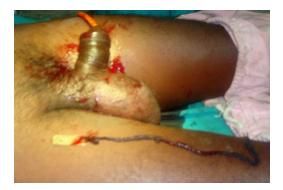

Fig. 2: Post Op. Removal of amulet is done by meatotomy and with controlled traction

been detected. It has been seen that these patients run under psychological disturbances and develop habit of pathological masturbation and are often involved in drug abuse and intoxication for having erotic spell even by inserting foreign body inside the lower genital tract.⁷ Selferotic stimulation with the help of self-inserted urethral foreign bodies has been there since time immemorial and have presented an unusual but known presentation to emergency surgeons.^{7,8} Often the presentation is delayed owing to embarrassment. Of those who seek treatment suffer from haematuria, dysuria, urinary frequency, strangury and urinary retention as common presenting signs and symptoms. It has been seen that even fulminant sepsis and death can occur if treatment is delayed.⁷

If the foreign body remains protruding from the urethral meatus then the diagnosis is obvious but the management is less straightforward than it would initially appear.⁴ Long, flexible foreign bodies tend to knot in the bladder, and this bar to removal may be visible on plain radiography. It is very tempting to attempt removal by traction in these type of cases but should take care in finding what is concealed to prevent urethral trauma on removal. Although variety of objects, mechanism of insertion, and the time that the object remained in the genitourinary tract affect the

presentation. Many objects as electrical wire, AAA battery, bullets, bones, plastic cup, beads and intrauterine devices have been reported as foreign bodies or extraneous bodies in lower genitourinary system in literature.^{9–11} So varieties of foreign bodies in genitourinary tract has been seen. Urethral self-insertion can be found in both sexes, and variety of objects can be introduced to the bladder through the urethral opening.⁹ The major causes of self-insertion of objects are psychiatric disorders and autoerotic stimulation.

Physical examination is of great help in diagnosis. These foreign bodies are readily palpable distal to the urogenital diaphragm and a X-ray of pelvis and computerised tomography of the abdomen and/or pelvis can aid in knowing the foreign body's where abouts in relation to surrounding visceral structures. Self insertion of metal amulet is very rare or not heard of and so there is not much information to compare different modalities of treatment. Its removal depends on its physical dimensions and its nature of hardness. Most important is to prevent urinary tract trauma and not adversely affect the erectile function. It is of no doubt that foreign bodies located distal to the urogenital diaphragm can often be successfully removed by endoscopic methods.^{12,13} After removal, cystourethoscopy is very important to see for any urothelial injuries and to be sure of complete removal of foreign bodies. Antibiotic cover is advised.¹⁴

Some times in some cases invasive foreign body removal procedures are required like external urethrotomy (for pendulous urethral foreign bodies), suprapubic cystotomy (for posterior urethral foreign bodies), or meatotomy.^{12,15,16} Complications following these procedures are rare but can result in infection, fistula, urethral stricture, diverticulum, and incontinence.^{12,13,16,17} However urethral strictures occur in 5% of cases as common delayed complication.¹² Thus, appropriate follow-up is a must.

4. Conclusion

Here the very rare foreign body metal amulet with hanging thread outside the meatus extraction was done easily by controlled traction guided by its morphology and position by clinical examination. Under local anaesthesia, only a small meatotomy was done to felicitate removal of the amulet. We need a comprehensive management of patient for preventing lower genital tract injury while removing the foreign body and preventing infection and following the patient for monitoring of development of any late complications like strictures. Thorough evaluation of cause of unnatural motivation and if there is any psychosocial issues it should be properly addressed with help of psychiatrists to prevent future episodes.

5. Source of Funding

None.

6. Conflict of Interest

None.

References

- Wenderoth U, Jonas U. Curiosity in urology? Masturbation injuries. *Eur Urol.* 1980;6:312–3.
- Granados EA, Riley G, Rios GJ, Salvador J, Vicente J. Self Introduction of Urethrovesical Foreign Bodies. *Eur Urol.* 1991;19(3):259–61.
- Costa G, Tonno FD, Capodieci S, Laurini L, Casagrande R, Lavelli D. Self-introduction of foreign bodies into the urethra: A multidisciplinary problem. *Int Urol Nephrol.* 1993;25(1):77–81.
- 4. Quin G, Mccarthy G. Self insertion of foreign bodies. *Emerg Med J*. 2000;17(3):229–32.
- Aliabadi H, Cass AS, Gleich P, Johnson CF. Self-inflicted foreign bodies involving lower urinary tract and male genitals. *Urol.* 1985;26:12–6.
- Eckford SD, Persad RA, Brewste SF, Gingell JC. Intravesical Foreign Bodies: Five-year Review. Br J Urol. 1992;69(1):41–5.
- Bedi N, El-Husseiny T, Buchholz N, Masood J. 'Putting lead in your pencil': self-insertion of an unusual urethral foreign body for sexual gratification. J R Soc Med Short Rep. 2010;1(2):1–5.
- Rieder J, Brusky J, Tran V, Stern K, Aboseif S. Review of Intentionally Self-Inflicted, Accidental and Iatrogetic Foreign Objects in the Genitourinary Tract. *Urol Int.* 2010;84(4):471–5.
- Mannan A, Anwar S, Qayyum A, Tasneem RA. Foreign bodies in the urinary bladder and their management : a Pakistani experience. *Singap Med J*. 2011;52:24–8.

- Rahman NU, Elliott SP, Mcaninch JW. Self-inflicted male urethral foreign body insertion : endoscopic management and complications. *BJU Int*. 2004;94(7):1051–3.
- Sinopidis X, Alexopoulos V, Panagidis A, Ziova A, Varvarigou A, Georgiou G. Internet impact on the insertion of genitourinary tract foreign bodies in childhood. 2012;doi:10.1155/2012/102156.
- Mannan A, Anwar S, Qayyum A, Tasneem RA. Foreign bodies in the urinary bladder and their management: a Pakistani experience. *Singapore Med J.* 2011;52(1):24–8.
- Bedi N, El-Husseiny T, Buchholz N, Masood J. 'Putting lead in your pencil': self-insertion of an unusual urethral foreign body for sexual gratification. J R Soc Med Short Rep. 2010;1(2):1–5.
- Rieder J, Brusky J, Tran V, Stern K, Aboseif S. Review of Intentionally Self-Inflicted, Accidental and Iatrogetic Foreign Objects in the Genitourinary Tract. Urol Int. 2010;84(4):471–5.
- Mitterberger M, Peschel R, Frauscher F, Pinggera GM. Allen key completely in male urethra: a case report. *Cases J.* 2009;2(1):7408.
- Poole-Wilson DS. Discussion on Urethral Injuries. Proc R Soc Med. 1956;49:685–96.
- Moon SJ, Kim DH, Chung JH. Unusual foreign bodies in the urinary bladder and urethra due to autoerotism. *Int Neurourol J.* 2010;14:186– 9.

Author biography

Sudhir Singh Hon. IMA Professor & Sr. Consultant

Cite this article: Singh S. Amulet in penile tract- A case study. *Panacea J Med Sci* 2020;10(2):171-173.