Bilateral Irreversible Blindness Following Urine Therapy to the Eyes

Fadamiro, Christianah Olufunmilayo

Pak J Ophthalmol 2018, Vol. 34, No. 2

See end of article for	This is a case report of a 36-year-old Nigerian photographer who
authors affiliations	suffered irreversible blindness following the use of urine as therapy for
	red eyes, the aftermath was devastating to the eyes, despite the
	resultant visual loss, and the eyes were disfigured due to bilateral
Correspondence to:	anterior staphyloma. This is an avoidable case of blindness due to use
Fadamiro, Christianah Olufunmilayo	of toxic agent on the eyes and calls for need of public enlightenment
FWACS (Ophthal), FMC (Ophthal)	and eye health education on the use of self remedies for eye ailments
Ophthalmologist	and its untoward effects.
Ophthalmology/ Ekiti State University Teaching Hospital, Ado-Ekiti	Keywords: Blindness, Urine therapy, self-remedy.

■ he use of toxic agents on the eyes for ailments is a common practice in developing countries¹⁻ ³. The effect of such agents is usually devastating to the ocular tissues and can invariably lead to blindness or disfigurement of the eyes4,5. Such toxic agents vary from one environment to the other. It can be chemical in nature or products from animals or human beings⁶⁻⁸.

This case report is to highlight the disastrous effect of the use of urine on the eyes and sensitize the public on the need to avoid self-remedy for eye disorders especially toxic agents.

CASE REPORT

A 36 year old male photographer presented to the eye clinic of Ekiti State University Teaching Hospital on 12 September 2017 with loss of vision in both eyes with associated bulging of the eyes of six months' duration.

He claimed he initially had pain, redness and discharge of both eyes of a few days' duration for

Email: Joechrisdamiro

@yahoo.com

.....

which he applied some medications, which he could not ascertain. When he realized there was no improvement, he decided to be applying his personal urine; he was questioned on why he applied urine, and the reasons given bordered solely on ignorance and misinformation.

When he realized that he could no longer see with the eyes following the application of the urine for some days, he decided to visit the primary health centre in his village and was given some eye medication, which he used for some months to no avail. He also sought spiritual help where he was given anointed olive oil without improvement.

He was consequently brought to our clinic by one of our patients who had successful cataract surgery some years back.

Clinical examination revealed an anxious looking blind young man, his visual acuity in both eyes were hand movement. The eyes were examined using both pen light and slit lamp microscope, the conjunctiva were moderately injected, the two eyes had anterior staphyloma with disorganization of the anterior segment, no further details of the other structures in the eyes.

He was placed on Gutt Ciprofloxacin 8 hourly, Oc chloramphenicol 12 hourly to both eyes, oral vitamin

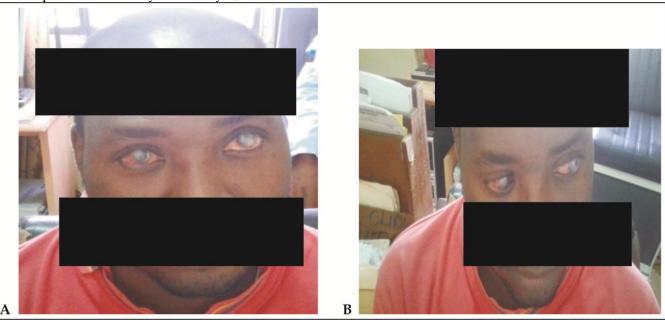

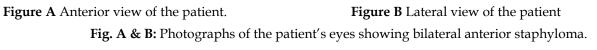

A 200,000, IU daily and vitamin C 200 mg tab 8 hourly for 2 weeks as palliatives, after which he was asked to come for follow-up.

At follow up, the patient was less anxious, even though there was no visual improvement or resolution of the anterior staphyloma. He was counseled and referred to the blind institution in the state for further rehabilitation.

DISCUSSION

The use of toxic agents as remedy for some eye conditions have been reported by various authors worldwide¹⁻⁴ Such remedies are often fraught with complications that can either lead to visual loss or impairment⁴⁻⁷.

Common agents used as remedy include; chemical substances, homemade remedy, plant extracts and animal's products, such as urine^{4,7-9} The use of urine on the eye can transform a mild ocular infection into a devastating one as in this case because urine itself has ammonia which is toxic aside from the fact that the patient may be harboring some pathogenic bacterial in his urine which will further compound the keratitis.

Reasons why patients indulge in this unwholesome act include ignorance, poverty, inaccessibility to an eye care facility and some local beliefs^{7, 8, 10}.

In this case, the patient resides in a village where there is no eye care facility and having used some selfprescribed medication without prompt relief, he resulted into the use of personal urine, which was recommended by a family member with the belief that it will ameliorate the eye condition.

The resultant effect of visual loss coupled with disfigurement of the eye, which is a cosmetic embarrassment to this patient is avoidable. This kind of harmful practice is a common trend in the environment^{7, 8, 9} and there is need to institute actions that will forestall it.

CONCLUSION

There is need to create public awareness on the danger of using harmful agents and other inappropriate medication as remedy for eye ailment.

This can be achieved through public media and educating people in some large gathering such as schools, churches and mosques. Furthermore there is need to incorporate primary eye care in all available primary health care facilities and motivate people to utilize them.

Author's Affiliation

Dr. Fadamiro, Christianah Olufunmilayo FWACS (Ophthal), FMC (Ophthal) Ophthalmologist Ophthalmology/Ekiti State University Teaching Hospital, Ado-Ekiti.

Role of Author

Dr. Fadamiro, Christianah Olufunmilayo 100% contribution by the sole author.

REFERENCES

- 1. **Prajna VN, Pillai MR, Manimegali TK, Srinivasan M.** Use of traditional eye medicines by corneal ulcer patients presenting to a hospital in South India. Ind. J. ophthalmol. 1999; 47 (1): 15-18.
- Carvalho RS, Kara jose N, Temorini ER, Kara-junior N, Noma-campos R. Self-medication: initial treatments used by patients seen in an ophthanmologic emergency room. Clinics. 2009; 64 (8): 735-41.
- 3. **Courtright P, Lawallen S, Kanjaloti S, Divala DJ.** Traditional eye medicine use among patients with corneal disease in rural Malawi. Br. J. ophthalmol. 1994; 78: 810-812.
- 4. **Ukponmwan CU, Momoh N.** Incidence and eye complications of traditional eye medications in a Nigeria Teaching Hospital. Middle East Afr. J. Ophthalmol. 2010; 17 (4): 315-319.
- Osahon AI. Consequences of traditional eye medication in UBTH, Benin City. Nigeria J. Ophthalmol. 1995; 3: 51-4.
- 6. **Jaya Y. Masanganise R.** The prevalence, types and effect of traditional eye medicine use among newly presenting patients at Sekuru Kaguvi Hospital eye unit in Harare Zimbabwe. Cent. Afr. J. Med. 2014; 60: 36-44.
- 7. **Ayanniyi AA.** A 39 years old man with blindness following the application of raw cassava extract to the eyes. Digit J Ophthalmol, 2009; 15: 2.
- 8. Eze BI, Chuka-Okosa CM, Uche JN. Traditional eye medicine use by newly presenting ophthalmic patients to a teaching hospital in South-Eastern Nigeria; socio-demographic and clinical correlates. BMC complement Altern Med. 2009; 9: 40.
- 9. **Ajite KO, Fadamiro CO.** Prevalence of harmful/ traditional medication use in a traumatic eye injury. Glob J health sci, 2013; 5 (4): 55-59.
- Nwosu S, Obidiozor JU. Incidence and risk factors for traditional eye medicine use among patients at a tertiary eye hospital in Nigeria. Niger. J. Clin. Pract 2011; 14: 405-7.