Vitrectomy Combined with Scleral Buckling in Patients with Inferior Retinal Breaks

Zubair Saleem, Nadeem Riaz, Muhammad Aftab, Muhammad Moin, Muhammad Irfan Karamat, Adeel Chaudhry

Pak J Ophthalmol 2014, Vol. 30 No. 2

See end of article for authors affiliations

Correspondence to: Zubair Saleem Dept. of Ophthalmology Lahore General Hospital, Lahore **Purpose:** To study the anatomical results and complications of vitrectomy with internal tamponade, combined with scleral buckling in patients having retinal detachment due to inferior break(s)

Material and Methods: This descriptive case series study was conducted on 34 patients having retinal detachment due to inferior break(s). 22 patients were male and 12 patients were female. All patients underwent vitrectomy with silicone oil combined with buckling. Patients were followed for six months and status of retina noted, along with any post-operative complications.

Results: Successful attachment of the retina was achieved in 32 (94.12%) patients. Four patients (11.76%) had post-operative glaucoma, 3 (8.82%) had transient diplopia, while 3 out of the 13 phakic patients (23.08) developed cataract within six months of the surgery.

Conclusion: Vitrectomy combined with scleral buckling is a safe and effective procedure to treat retinal detachment in patients having inferior retinal breaks.

Retinal detachment is the separation of neurosensory retina from the retinal pigment epithelium. Rhegmatogenous retinal detachment involves a full thickness retinal break and accumulation of liquefied vitreous under the neurosensory retina, separating it from the retinal pigment epithelium¹.

Various procedures are employed to treat rhegmatogenous retinal detachment. All of them involve closing the break(s) by chorioretinal adhesion, either by internal or external tamponade. The choice of procedure is governed by many factors, primarily the location of the break, the amount of proliferative vitreoretinopathy (PVR) and the availability of instrumentation and expertise.

Eyes with minimal PVR and anteriorly located break(s) can be successfully managed by pneumatic retinopexy, scleral buckle or vitrectomy while eyes with posterior break(s) or significant PVR need vitrectomy along with tamponading gas or oil². The specific gravities of most of the internal tamponading agents are less than balanced saline solution. That is why oil or gas bubble floats at the top most position,

pressing the retina and providing a tamponade for superior retina. However, its effect on the inferior retina is not enough to press the retina down to pigment epithelium layer and it fails to provide a tamponade³. This poses a problem in managing patients having high grade PVR and inferior breaks, since neither scleral buckle nor vitrectomy alone can keep the retina attached.

Various studies have been conducted on which procedure should be carried out for such cases, with no general consensus. Some authors suggest carrying out vitrectomy with internal tamponade alone⁴, followed by strict head posture, while others have suggested scleral buckle and vitrectomy with internal tamponade combined⁵. The protocol for such cases in our department is to carry out scleral buckle plus vitrectomy combined with internal tamponade, and we would like to share our experience of the results and complications of this procedure.

MATERIAL AND METHODS

The study was conducted in eye department of Lahore General Hospital, Lahore. Patients were operated between January 2012 to June 2013, while postoperative examination continued till December 2013. Thirty four patients having primary rhegmatogenous retinal detachment, with inferior breaks between 4 o'clock to 8 o'clock positions were included in the study. All the patients were informed about their inclusion in the study and a written consent was obtained. The study was approved from the ethical committee of the hospital.

A detailed pre-operative examination was carried out in all patients, with their visual acuity, pupil reaction, intraocular pressure, slit lamp examination of anterior segment, slit lamp and indirect ophthalmoscopy of posterior segment, status of the retina, grading of proliferative vitreoretinopathy (PVR), extent of detachment and location of breaks noted.

The exclusion criteria were: 1) patients with a past history of surgery for retinal detachment. 2) Patients with detachment due to retinal dialysis. 3) Patients with grade A PVR.

All surgeries were performed by two experienced vitreo-retinal consultants. 360° scleral encirclement was performed using a silicone band – 240, anchored at 12-14mm from the limbus. It was supplemented with an appropriate segmental buckle (silicone tyre-277) to cover the retinal break(s). A 23-G, 3-port pars plana vitrectomy was performed on each patient using Accurus vitrectomy system. Silicone oil, 1000 centistokes (26 patients) or 5000 centistokes (8 patients), was used for internal tamponading. Laser barrage around the break(s) was applied in all patients. Postoperative examination was carried out on 1st and 7th post operative days; and then after 1, 3 and 6 months and status of retina noted on each visit.

Statistical analysis was done by using SPSS version 20. Descriptive statistics was used to analyse the data. A quantitative variable like age was measured by mean and standard deviation. Frequency and percentage was calculated for gender and surgical outcome in terms of retinal attachment or non-attachment.

RESULTS

Thirty four patients fulfilling the inclusion and exclusion criteria were identified from January 2012 to June 2013. 22 (64.7%) patients were male, while 12 (35.2%) were female (Fig. 1). The statistical analysis of gender is shown in table 1. The mean age of the patients was 32.88 with standard deviation of 13.42 (Table 2). In 17 patients, the break was located

inferotemporally, in 3 patients, it was located inferomedially, in 6 patients, it was located inferiorly at 6 o'clock, while 5 patients had multiple breaks inferiorly. No definite break could be identified in 3 patients due to poor peripheral visibility. However, their inferior retinas showed diffuse degeneration and atrophic areas. The configuration of the detached retina also corresponded to the presence of an inferior retinal pathology (Lincoff rule), so they were supported with an inferior tyre and included in the study (Table 3). Fourteen patients had grade B PVR, while twenty patients had grade C PVR. Four patients had myopia of greater than -6 diopters while lattice degeneration was noted in 4 patients. 9 patients had pseudophakia while 11 were aphakic and one patient presented with dropped IOL. There was a history of trauma in 4 patients (Fig. 2).

Table 1: Statistical analysis of gender

		Frequency	Percent	Valid Percent	Cumulative Percent
	Female	12	35.3	35.3	35.3
Valid	Male	22	64.7	64.7	100.0
	Total	34	100.0	100.0	

Table 2: Age of the patients

	Minimum	Maximum	Mean	SD
Age (years)	9	60	32.89	13.42

Table 3: Location of Breaks

Location	No. of Patients
Inferotemporal	17
Inferonasal	3
Inferior (6 o'Clock)	6
Multiple inferior breaks	5
No identified	3

Successful attachment of the retina was achieved in 32 (94.12%) patients, while 2 had persistent detachment (Fig. 3). Out of the patients with grade B PVR (14), one developed grade C PVR but his retina

remained attached. The statistical representation of surgical outcome in terms of retinal reattachment is shown in Table 4.

Table 4: Statistical analysis retinal reattachment

		Frequency	Percent	Valid Percent	Cumulative Percent
	No	2	5.9	5.9	5.9
Valid	Yes	32	94.1	94.1	100.0
	Total	34	100.0	100.0	

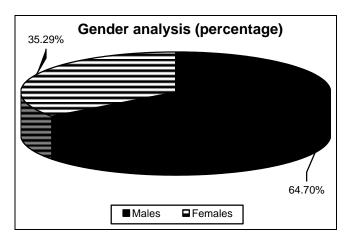

Fig. 1: Gender analysis

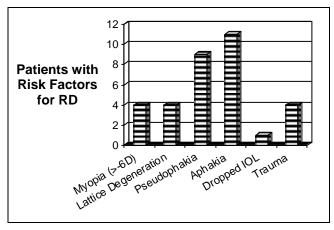

Fig. 2: Number of patients with risk factors for Retinal Detachment

The findings were further analyzed by the T-Test and the paired samples statistics, correlations and samples test are shown in tables 5, 6 and 7 respectively.

Four patients (11.76%) had post-operative glaucoma while 3 patients (8.82%) complained of diplopia which resolved spontaneously. Three out of the 13 phakic patients (23.08%) developed cataract within 6 months of the surgery (Fig. 4).

Out of the two patients with persistent retinal detachment following first surgery, one patient had successful reattachment following a second surgery, while the retina of one patient remained detached even after a second surgery.

Table 5: Paired samples statisites

		Mean	N	Std. Deviation	Std. Error Mean
Pair 1	Attached retina	1.06	34	.239	.041
	Detached retina	1.94	34	.239	.041

Table 6: Paired samples Correlations

		N	Correlation	Sig.
Pair 1	Attached retina and Detached retina	34	-1.000	.000

DISCUSSION

Current surgical techniques can obtain high rates of anatomical and visual success in patients with retinal detachment⁶. However, the management of retinal detachment with inferior break(s) has been the focus of debate recently. The nature of the internal tamponading agents, due to low specific gravity than normal saline, does not serve to tamponade the inferior retina against the choroid. Some authorities advocate pars plana vitrectomy with internal tamponade alone, along with strict post operative posturing in cases of inferior retinal breaks in which buckling alone is not sufficient (e.g. high grade PVR). They argue that combining scleral buckling does not add any additional advantage over vitrectomy alone and poses the patient to additional risks of scleral buckling like diplopia⁷, explant extrusion, infection⁸ and choroidal haemorrhage. One such argument has been given by Wickham and associates⁴. They state

Table 7: Paired samples Test

	Paired Differences							
	Mean Std. Deviation		Std. Error	95% Confidence Interval of the Difference		t	df	Sig. (2- tailed)
		Mean		Lower	Upper			
Pair 1 Attached retina - detached retina	882	.478	.082	-1.049	-716	-10.771	33	.000

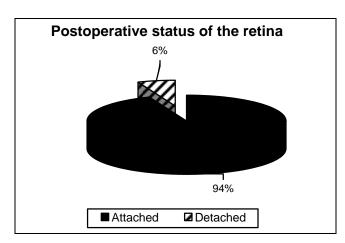

Fig. 3: Postoperative results

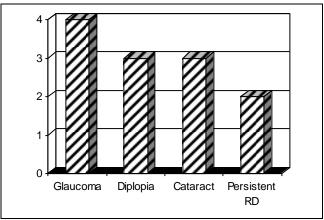

Fig. 4: Postoperative complications

that the success rate of the group of patients who underwent vitrectomy combined with scleral buckle (73%) was lower than the group of patients undergoing vitrectomy with internal tamponade alone (89%). The most common cause of treatment failure in vitrectomy combined with scleral buckle was noted to be PVR (20%, as opposed to 5% in vitrectomy alone group). One reason of such a high rate of PVR in vitrectomy combined with scleral buckling group in

his study can be the retrospective nature of the study and the lack of randomization. Amount of preoperative PVR is a risk factor for severe postoperative PVR9. It is possible that relatively complicated cases with higher pre-operative PVR were treated with vitrectomy combined with scleral buckling, leading to high post operative PVR in this group. Wickham and associates also state that the primary break and drainage sites were treated either with cryotherapy or endolaser. Incidence of PVR after cryotherapy (25.8%) is much more than that of endolaser (2.2%)10. It hasn't been mentioned what percentage of patients in each group received cryotherapy, and that can be one of the reasons for such a high percentage of PVR in vitrectomy combined with scleral buckling group. In our study, there were fourteen patients with grade B PVR preoperatively, out of which only one patient (10%) had developed grade C PVR after six months of follow up. The anatomical success rate of vitrectomy combined with scleral buckling was also higher (94%) in our study. A study by Alexander P et al⁵ has shown 95% success rate with a combined procedure, without any sight-threatening complications. Mehmet Demir et al¹¹ found a similar anatomical success rate in patients treated with either vitrectomy alone (96.0%) or vitrectomy combined with scleral buckling (95.8%). Similar comparable results in two groups were reported in a retrospective comparative case series¹², being 98.9% for vitrectomy alone and 98.8% for combined procedure. Another study reported that the difference in the rate of secondary surgical procedure was similar in the two groups¹³. In a retrospective study of thirty pseudophakic or aphakic eyes who underwent a primary combined procedure, Qin B et al14 found that all retina were anatomically reattached after the first operation. In their retrospective series of 512 patients who underwent primary vitrectomy for retinal detachment, Heimann et al¹⁵ found a significantly higher rate of re-detachment in patients with inferior detachment. They attribute this to their use of relatively short-acting tamponades which are probably not sufficient to support the inferior retina. Sharma et al¹⁶ did not find any significant difference in outcome in two groups of patients treated with vitrectomy and gas alone, either with or without inferior break detachments.

We did not find any significant sight – threatening complications of scleral buckling in our study. Similar conclusions have been drawn in other studies too, in which vitrectomy combined with scleral buckling was done^{4,5}. However, some studies, in which scleral buckling was done alone, report potentially sight-threatening complications of scleral buckling^{17,18}.

CONCLUSION

Our study shows that supplementary scleral buckling has its role in cases with inferior retinal breaks, as it provides an external tamponade to inferior breaks, which would otherwise not be covered by internal tamponading agents like silicone oil or SF₆ gas etc. It is an effective and safe procedure that improves the primary success rate in such cases

Author's Affiliation

Dr. Zubair Saleem MBBS; FCPS

Senior Registrar Ophthalmology, Lahore General Hospital, Lahore

Prof. Dr. Nadeem Riaz

MBBS; DO; FRCS; FRCOphth.

Professor and Head of Ophthalmology Dept,

Lahore General Hospital, Lahore

Dr. Muhammad Aftab

MBBS; MRCS

Post Graduate Resident Ophthalmology,

Lahore General Hospital, Lahore

Prof. Dr. Muhammad Moin

FRCS, FRCOphth, MRCophth

Professor of Ophthalmology,

Lahore General Hospital, Lahore

Dr. Muhammad Irfan Karamat

MBBS

Medical Officer Ophthalmology,

Lahore General Hospital, Lahore

Dr. Adeel Chaudhry

MBBS; MCPS

Medical Officer Ophthalmology, Lahore General Hospital, Lahore

REFERENCES

- Ghazi NG, Green WR. Pathology and pathogenesis of retinal detachment. Eye (Lond). 2002; 16: 411-21.
- Minihan M, Tanner V, Williamson T. Primary rhegmatogenous retinal detachment: 20 years of change. Br J Ophthalmol. 2001; 85: 546-8.
- Wetterqvist C, Wong D, Williams R, Stappler T, Herbert E, Freeburn S. Tamponade efficiency of perfluorohexyloctane and silicone oil solutions in a model eye chamber. Br J Ophthalmol. 2004; 88: 692–6.
- Wickham L, Connor M, Aylward G W. Vitrectomy and gas for inferior break retinal detachments: are the results comparable to vitrectomy, gas, and scleral buckle? Br J Ophthalmol 2004; 88: 1376–9.
- Alexander p, Ang A, Poulson A, Snead MP. Scleral buckling combined with vitrectomy for the management of rhegmatogenous retinal detachment associated with inferior retinal breaks. Eye 2008; 22: 200–3.
- Schwartz SG, Flynn HW Jr, Mieler WF. Update on retinal detachment surgery. Curr Opin Ophthalmol. 2013; 24: 255-61.
- 7. **Fison P N, Chignell A H.** Diplopia after retinal detachment surgery. Br J Ophthalmol. 1987; 71: 521-5.
- Flindall RJ, Norton EW, Curtin V, Gass JD. Reduction of extrusion and infection following episcleral silicone implants and cryopexy in retinal detachment surgery. Am J Ophthalmol.1971 Apr; 71 (4): 835-7.
- Girard P, Mimoun G, Karpouzas I, Montefiore G. Clinical risk factors for proliferative vitreoretinopathy after retinal detachment surgery. Retina. 1994; 14: 417-24.
- 10. **Bonnet M, Guenoun S.** Surgical risk factors for severe postoperative proliferative vitreoretinopathy (PVR) in retinal detachment with grade B PVR. Graefes Arch Clin Exp Ophthalmol. 1995; 233: 789-91.
- Demir M, Guven D, Yıldız AA, Kara O. Comparison the Results of Pars Plana Vitrectomy (PPV) With and Without an Encircling Scleral Band (SB) for the Repair of Primary Rhegmatogenous Retinal Detachment. Sch. J. App. Med. Sci., 2013: 1: 215-8.
- 12. **Kinori M, Moisseiev E, Shoshany N, FabianID, Skaat A, Barak A, et al.** Comparison of pars plana vitrectomy with and without scleral buckle for the repair of primary rhegmatogenous retinal detachment. Am J Ophthalmol. 2011; 152: 291-7.
- Mansouri A, Almony A, Shah GK, Blinder KJ, Sharma S. Recurrent retinal detachment: does initial treatment matter? Br J Ophthalmol 2010; 94: 1344-7.
- Qin B, Huang LN, Zhao TY, Cheng HB. Combined scleral buckle and vitrectomy as a primary surgery for pseudophakic and aphakic retinal detachments. Int J Ophthalmol 2008; 1 (2): 117-8.
- Heimann H, Zou X, Jandeck C, Kellner U, Bechrakis NE, Kreusel KM et al. Primary vitrectomy for rhegmatogenous retinal detachment: an analysis of 512 cases. Graefe's Arch Clin Exp Ophthalmol 2006; 244: 69–78.
- Sharma A, Grigoropoulos V, Williamson TH. Management of primary rhegmatogenous retinal detachment with inferior breaks. Br J Ophthalmol 2004; 88: 1372–5.
- 17. Abdullah AS, Jan S, Qureshi MS, Khan MT, Khan MD. Complications of conventional scleral buckling occuring during and after treatment of rhegmatogenous retinal detachment. J Coll Physicians Surg Pak 2010; 20 (5): 321-6.
- 18. **Ambati J, Arroyo JG.** Postoperative complications of scleral buckling surgery. Int Ophthalmol Clin. 2000; 40 (1): 175-85.