Retinal Detachment Surgery in Oculocutaneous Albinos Patient

Washoo Mal, Shakir Zafar, Shahab-ul-Hasan Siddiqi, Syed Fawad Rizvi

Pak J Ophthalmol 2013, Vol. 29 No. 4

See end of article for authors affiliations

Correspondence to: Washoo Mal LRBT Free Base Eye Hospital Korangi 2 ½, Karachi dr.wash_72@yahoo.com

This is an interventional case report of a 30 years old male patient of oculocutaneous albinism with high myopia associated with retinal detachment in both eyes. He had best corrected visual acuity of hand movement in right eye due to fresh rhegmatogenous retinal detachment and perception of light in fellow eye because of long standing retinal detachment. Micro incision vitrectomy surgery was done in right eye after flattening of retina with PFCL, endolaser photocoagulation attempted but failed to get adequate burns over tear and detached retina. Then cryopexy was performed around the retinal tear and 360° of peripheral retina.

A libinism is a genetically determined, heterogeneous group of melanin synthesis disorder which involves either hypopigmentation of eyes only (ocular albinism) usually inherited as X – linked or occasionally AR autosomal recessive (AR)¹ or hypopigmentation involves eyes along with skin and hairs known as Oculocutaneous albinism (OCA) is inherited as autosomal recessive.

Oculocutaneous albinism may be: a) Tyrosinasepositive albinos synthesize varying degree of melanin (pigment). The hairs may be white, yellow or red and darken with age; skin color is very pale at birth but usually darkens by age of 2 years, b) Tyrosinaseintermediate albinos has no melanin pigment at birth but varying degree of pigmentation with age, c) Tyrosinase – negative albinos are incapable to synthesize melanin and have no pigments in skin, hairs and ocular structures throughout life.

The Albinos usually have impaired visual acuity (VA) 20/40 to 20/200 or <20/200 due to foveal hypoplasia¹⁻³, may have high refractive error, strabismus or nystagmus at 2 – 3 month age and hypopigmented fundus with iris transillumination and amblyopia secondary to strabismus or anisometropia.

Albinos are at increased risk of cutaneous basal and squmous cell carcinomas before 4th decade of life¹. The failure of endolasers in reattachment of retina due to melanin deficiency therefore Cryopexy is method of choice for attachment of sensory retina to retinal pigment epithelium and choroid by with freezing with cryo-probe to surface of sclera.

CASE REPORT

A 30 years old male patient of Oculocutaneous albinism (figure 1), with high myopia using 7.50 D and 8.00 D concave (minus) spherical lenses in right & left eyes respectively, visited our tertiary care eye hospital for sudden deterioration of vision in his right eye. His best corrected visual acuity (BCVA) was hand movement (HM) due to rhegmatogenous retinal detachment with macula off associated with giant retinal tear superiorly. BCVA in fellow eye was perception of light only, B-scan ultrasound showed total retinal detachment (figure 2). Vitreoretinal surgery is planned with guarded prognosis in fellow eye.

For retinal detachment in right eye micro incision vitrectomy surgery (MIVS) was performed with 23-G system and PFCL was used per operatively to flatten the retina. Argon endolaser photocoagulation was tried at edges of giant retinal tear but it failed to get adequate reaction due to insufficient amount of melanin pigment in retina; ultimately cryopexy around giant retinal tear and 360° to peripheral retina was carried out in order to reattach the retina and finally silicone oil was injected into vitreous cavity as internal tamponade. At succeeding follow ups and after 3 months of surgery, retina was found attached and BCVA was improved from HM to 6/60 (decreased visual acuity was due to foveal hypoplasia).

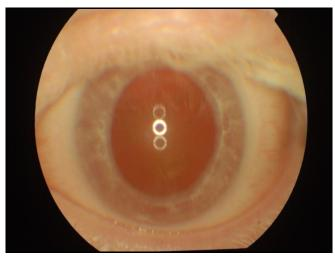

Fig. 1: Color Photograph - right eye of Albinos patient

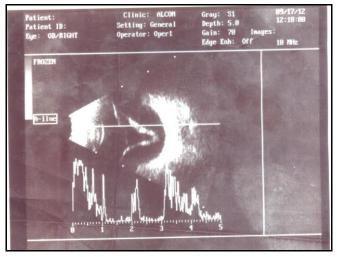

Fig. B: Scan of Right Eye showing total detachment of retina

DISCUSSION

Albinism resulting from mutation from genes coding for Tyrosinase, the enzyme used in synthesis of melanin; at least 14 genes are distinguished⁴. The melanin is synthesized from an amino acid tyrosine, which is first converted to dihydroxyphenylalanine through copper-containing enzyme Tyrosinase⁵. The Tyrosinase activity is assessed by using the hair bulb incubation test, which is reliable after five years of age. Oculocutaneous albinism is most frequent type; whereas ocular albinism is caused by mutation in GPR 143 gene⁶. To diagnose the albinos patients the denaturing high performance liquid chromatography (DHPLC) couple with direct sequencing is an effective and exact test⁷.

Rarely albinism is associated with inherited systemic disorders like Chediak-Higashi syndrome involving the leucocytes abnormality resulting in recurrent pyogenic infection and another is Hermansky-Pudlak syndrome which causes bleeding disorder due to platelet dysfunction that may be responsible for intra-operative bleeding in albinos patients, therefore pre-operative evaluation has significance.

With extensive literature search it was found that only two cases of retinal detachment in the albinos have been reported. One case of RRD in Oculocutaneous reported by Yang JW et al in Korea, shown the failure of endolasers in reattachment of retina due to melanin deficiency but successful result of cryopexy in case if albinism⁸. While the second case ocular albinism with RRD reported by M. Hiroshi et al in Japan shown reattachment of retinal hole & lattice degeneration with photo coagulation by Krypton laser⁹.

R.J Hanson et al in their study on therapeutic challenge in proliferative diabetic retinopathy in OCA also suggest that no visible endo laser burns were seen in cases of retinopathy and ultimately cryopexy was done¹⁰.

We are reporting as first case of RRD in Oculocutaneous albinism in our country and it observed that Argon endo laser photocoagulation is not successful to reattach the retina but cryopexy is more useful and effective.

In conclusion, the albinos patient should be rehabilitated promptly and timely; it is suggested that cryopexy should be attempted for retinal detachment in albinos patients and further work up to be needed.

Author's Affiliation

Dr. Washoo Mal Associate Ophthalmologist LRBT Free Base Eye Hospital Korangi 2 ½, Karachi, Postal code: 74900

Dr. Shakir Zafar Consultant Ophthalmologist LRBT Free Base Eye Hospital Korangi 2¹/₂, Karachi, Postal code: 74900 Dr. Shahab-ul-Hasan Siddiqi Associate Ophthalmologist LRBT Free Base Eye Hospital Korangi 2 ½, Karachi, Postal code: 74900

Dr. Syed Fawad Rizvi Chief Consultant Ophthalmologist LRBT Free Base Eye Hospital Korangi 2 ½, Karachi, Postal code: 74900

REFERENCES

- 1. Hereditary fundus dystrophies. Eye in: Kanski JJ, Bowling B, editors. Clinical ophthalmology a systemic approach. Edenburgh: Elsevier saunders; 2011: 647-85.
- 2. General ophthalmic problems. Eye in: Gerstenblith AT, Robinowitz MP, editors. The Wills eye manual office and emergency room diagnosis and treatment of eye disease. Philadelphia: Lippincott williams and wilkins. 2012: 394-15.
- Retinitis pigmentosa and related disorders. (Paul A. Sieving). Eye in: Yanoff M, Duker JS, editors. Ophthalmology. St. Louis: Mosby; 2004: 813-23.

- Molecular mechanisms of inherited disease. (Wiggs JL). Eye in: Albert, Jakobiec, editors. Priciples and practice of ophthalmology. Abelson: Elsevier Saunders; 2008: 19-25.
- Zuhlke C, Kasman knellnern B. Genetics of oculocutaneous albinism. Ophthalmology. 2007; 104: 674-80.
- 6. **Prising MN, Forster H, Gonser M, Lorenz B.** Screening for TYR, OCA2, GPR 143 and MCIR in patients with congenital nystagmus, macular hypoplasia and fundus hypopigmentation indicating albinism. Mol vis. 2011; 17: 939-48.
- Lin SU, Chien SC. Rapid genetic analysis of oculocutaneous albibnism (OCA1) using denaturing high performance liquid chromatography (DHPLC). Prenat Diagn. 2006; 26: 466-70.
- Yang JW, Lee SJ, Kang SB, Park YH. J Korean. A case of retinal detachment surgery in albinism patient. Ophthalmol Soc. 2008; 49: 840-4.
- Hiroshi M, Hiroyuki M. A case of ocular albinism with rhegmatogenous retinal detachment. Japanese review of clinical Ophthalmology. 1999; 93: 861-4.
- 10. **Hanson RJ, Rubinstein A, Batesh R** .Therapeutic challenges in management of PDR in oculocutaneous albinism. Invest ophthalmol vis sci. 2005; 46: 346.