Surgical Excision and Reconstruction of Primary Basal Cell Carcinoma (PBCC) of Eyelid (Clinical Control Excision Method)

Partab Rai, Syed Imtiaz Ali Shah, Mahesh Kumar, Ashoke Kumar, Memon Muhammad Khan, Saeed Iqbal

Pak J Ophthalmol 2009, Vol. 25 No. 1

See end of article for authors affiliations

...

Correspondence to:
Partab Rai
Department of Ophthalmology
Chandka Medical College
Hospital
Larkana

Purpose: To evaluate the patients with PBCC of eye lid and to demonstrate outcome of clinically controlled tumor excision method and to correct significant functional and cosmetic blemish.

Material and Methods: This study was conducted in the department of ophthalmology, Chandka Medical College Hospital, Larkana from Sept. 2001 to Feb.' 2008. In this study evaluation of 24 patients of 45 years to 80 years old with histological diagnosis of PBCC involving the eye lid and/or its margins was done. All patients under went with tumor excision and immediate reconstruction using clinical control excision method with the operating biomicroscope under local anaesthesia. The surgical procedures used were selected by on the size & location of the tumor. Postoperative follow up examinations were carried out at 1st week then after at 1, 3, 6 and 12 months, later on annually for a further 5 years and longer. Tumors location, size, type, recurrence and postoperative complications were evaluated.

Results: The primary tumor location was on the lower lid 10 (41.66%) cases, upper lid 7 (29.16%) cases, medial canthus 4 (16.66%) cases and lateral canthus 3 (12.50%) cases. The size of tumors at presentation was, tumor involving 1/4 of the eye lid 2 (8.33%) cases, 1/3 of lid 6 (25.00%) cases, 1/2 of lid 6 (25.00%) cases, 2/3 or more of lid in 3 (12.50%) cases, 1/4 medial canthus

4 (16.66%) cases and 1/4 lateral canthus 3 (12.50%) cases. The type of the tumor was nodulo ulcerative in 15 (62.50%) cases, sclerosing 5 (20.83%) cases and superficial multicentric 4 (16.66%) cases. The recurrence of the tumor was noticed in 3 (12.50%) cases.

Conclusion: Early presentation of patient in the initial stage of the tumor will allow simple primary wound closure with less functional tissue loss and this also resulted in decreased risk of tumor recurrence and cosmetic blemish.

Received for publication March' 2008

...

asal cell carcinoma (BCC) is a locally invasing malignant tumor arising from basal cells present in deepest layer of the epidermis of skin¹. It is the commonest cutaneous malignancy of the eye lid, accounting for 80 - 90% of cases². These tumors typically appear on sun-exposed skin like face, ears, neck, scalp, shoulders and back³. BCC generally grows slowly, invading and destroying the adjacent tissues and metastasis is rare (less than 0.1%)⁴.

Although the exact etiology of BCC is unknown, but following well-established relationship exits between BCC and Ultraviolet Light (UVL) induced damage of the pilosebaceous unit , pluripotent cells (cells which have the capacity to form hair)⁵.

On the skin sunlight exposure leads to DNA cross linking between thymidine residues. While DNA repair removes most UV- induced damage, not all cross links are excised. There is, therefore, cumulative DNA damage leading to mutations. Apart from the mutagenesis, sunlight depresses the local immune system, possibly decreasing immune surveillance for new tumor cells. Some believe that the decrease in the ozone layer is allowing more ultraviolet radiation from the sun to reach the earth's surface. Therefore, chronic over exposure to the sun is the cause for most BCC specially on the hair- bearing areas of skin, but risk can increase with certain following genetic and environmental factors.

Genetic Factors

- Light (fair) colored skin.
- Blue or green eyes.
- Blond or red hair.

- Xeroderma Pigmentosum: This autosomal recessive disease results in the inability to repair UV induced DNA damage. Skin pigmentany changes are seen early in life followed by the development of BCC, squamous cell carcinoma and malignant melanoma. Other features include corneal opacities, eventual blindness, and neurological deficits.
- Nevoid BCC Syndrome: (Basal Cell Nevus Syndrome, Gorlin Syndrome): This autosomal dominant disorder results in the early formation of multiple odontogenic keratocytes, palmoplanter pitting, intracranial calcification, and lid anomalies. Various tumors such as medulloblastomas, meningioma, fetal rhabdomyoma and ameloblastoma also can occur.

Environmental Factors

- Historically, men are affected twice as often as women. The higher incidence in men is probably due to increased recreational sun-exposure (e.g. sun bathing, outdoor sports, fishing, boating) and occupational sun-exposure (e.g. farming, construction).
- Patients often complain of a slowly enlarging lesion that does not heal and that bleeds when traumatized. Basal cell carcinoma can usually be diagnosed with a simple biopsy and is fairly easy to treat when detected early⁷⁻¹⁰. The treatment possibilities include; Shave, curettage and cautery¹¹, total clinically controlled excision¹², Mohs micrographically controlled excision¹³, Photodynamic therapy¹⁴, Imiquimod cream¹⁵, Cryotherapy¹⁶, Radiotherapy¹⁷ and laser surgery¹⁸.

MATERIAL AND METHODS

This study was conducted from September 2001 to February 2008 at the Ophthalmology Department of Chandka Medical College and Hospital Larkana. All the 24 patients were admitted in the eye ward from the eye out-patient department. After getting detailed history of these patients they were thoroughly examined, photographed and treated surgically under local anesthesia. The diagnosis of tumor was based on histopathology of excised tumor. Patients with involvement of lid with or without canthus were included in this study and patients with involvement of site other than lid were referred to plastic surgeon and excluded from the study. Before surgical repair of the tumor the following basic principles of eye lid reconstruction were kept in mind.

- Replacement of involved tissue with similar tissue.
- Maintenance of integrity and mobility of upper lid (levator function).
- Establishment of aesthetic balance.
- Provision of protective lining, stable skin cover and internal lid support.

The surgical treatment for PBCC depends on its size, location and the preference or expertise of the surgeon. The tumor involving 1/4th size of lid was treated by direct primary closure in 2 (8.33%) cases, 1/3rd by direct closure with lateral canthotomy and cantholysis in 6 (25.00%) cases, 1/2 by Tenzel's semicircular flap from lateral canthal region in 6 (25.00%) cases, 2 /3 or more by Mustarde Cheek rotation flap in 3 (12.50%) cases, lid-medial canthal tumors by Glabellar flap in 4 (16.66%) cases, and lidlateral canthal tumors by Tenzel's semicircular flap from lateral canthal region with full thickness skin graft from postauricular region in 3 (12.50%) cases (Table-1). All tumors with surrounding 3-4 mm safety zone were excised and immediately reconstructed using clinical control excision method with the operating biomicroscope alone. The conjunctiva was undermined and mobilized from fornix. In autologus skin graft cases the pressure bandage and suture technique was applied. The lid margins were brought together by 2 layer approximation of the tarsus with 5/0 prolene suture and skin with 6/0 black silk suture. The eye was padded after applying traction suture in the normal lid. Eye dressing was removed on the next day and topical antibiotic drops (Ciprofloxacin) and eye ointment (Tobramycin) was given. Postoperatively patients were kept on oral antibiotics (Cephradine 500 mg x TDS) and analgesics (Ibuprofen 400 mg x TDS) for 5 days. The skin stitches were removed on the 10th postoperative day. Postoperative follow up examinations were carried out at 1st week, then after at 1, 3,6 and 12 months, later on annually for a further 5 years and longer.

Table 1: Showing size of tumor and their treatment.

Tumor Size	Treatment	No of Patients n (%)
1/4 size of eyelid	Direct primary closure	2 (8.33).
1/3 size of eyelid	Closure with lateral canthoomy and cantholysis	6 (25) .
1/2 size of eyelid	Tenzel's semicircular flap from lateral canthal region.	6 (25).
2/3 size and more of eyelid	Mustarde cheek rotation flap	3 (2.50)
1/4 medial canthus tumor	Glabellar flap	4 (16.66)
1/4 lateral canthus tumor	Tenzel's semicircular flap from lateral canthal region with full thickness skin graft from post auricular region.	3 (2.50)

Table 2: Showing age, sex, laterality, occupation and skin complex of patients with PBCC of lid.

Number of Patients	24
Age (Range)	45 to 80 Years.
Sex	
Male	13 (54.16%)
Female	11 (45.83%)
Laterality	All cases had unilateral involvement.
RT. Eye lid involved	16 (66.66%) cases
LT. Eye lid involved	08 (33.33%) cases
Occupation	
Farmer	14 (58.33%)

Labourer	10 (41.66%)
Skin Complex	
Less fair skin	16.66.66%
Dark skin	08(33.33%)

RESULTS

Total 24 patients with biopsy proven PBBC of lids were included in this study. The age range was from 45 years to 80 years. 13(54.16%) cases were male and 11(45.83%) cases were female. All cases had unilateral involvement. The right eye lid was involved in 16(66.66%) cases and left eye lid was involved in 8(33.33%) cases. The occupation wise 14(58.33%) cases were farmer and 10(41.66%) cases were labourer. The skin complex of 16(66.66%) cases was less fair and of 8 (33.33%) cases was dark (Table 2). The tumor location was on the lower lid 10(41.66%) cases, upper lid 7(29.16%) cases, medial canthal region 4(16.66%) cases and lateral canthal region 3(12.50%) cases. The types of the tumor were seen noduloalcerative 15(62.50%) cases, sclerosing (Morphoeic) 5(20.83%) cases, and superficial multicentric 4(16.66%) recurrence of the tumor was seen from the medial canthus with sclerosing type in 1(4.66%) case, noduloulcerative type in 1(4.66%) case and from lateral canthus with sclerosing type in 1(4.16%) case after 6 to 12 months of primary surgery (Table 3). All three first time recurrent cases were treated again by skin regrafting from other post auricular region. After the second operation again second time recurrence was observed in all three cases within next six months due to indepth extension, later on which were send to oncologist for adjuvant treatment radiotherapy. The postoperative complications and their treatment is shown in (Table 4).

Table 3: Showing location, size, type and recurrence of PBCC. n (%)

Location of Tumor	
Lower eye lid	10 (41.66%) cases
Upper eye lid	07 (29.16%) cases
Lid-medical canthal region	04 (16.66%) cases
Lid-lateral canthal region	03 (12.50%) cases
Size of Tumor	
1/ 4 size of the eye lid	02 (8.33%) cases

1 /3 size of eye lid	06 (25.00%)cases
1/2 size of eye lid	06 (25.00%) cases
2/3, or more size of the eyelid	03 (12.50%) cases
1/4 Medial Canthal Tumor	04 (16.66%) cases
1/4 Lateral Canthal Tumor	03 (12.50%) cases.
Type of Tumor	
Noduloulcerative	15 (62.50%) cases.
Sclerosing (Morphoeic)	05 (20.83%) cases
Superficial multicentric	04 (16.66%) cases
Recurrence of Tumor	
From medial canthus	02 (8.33%) cases
Sclorzing - 1 case	
Nodulo Ulcerative - 1 case	
From Lid-lateral canthus	01 (4.16%) case
Sclorzing - 1 case	

DISCUSSION

Collin JRO, reported in his study, that the incidence of PBCCs increases with age and with no sex predilection, similarly in our study the mean age of patients was 62.5 years with Male: Female Ratio of 1.1:1.0. In our study males and females are nearly equally affected because of similar outdoor services in the exposed sun as labourer or farmer¹⁹. Although both environmental and hereditary factors are known to increase the risk of developing PBCC²⁰, but in our study no doubt all patients were labourers and farmers but with less fair and dark skin. Like the study of Doxanas MT et al^{21,22}, we also found an even location of the PBCC of lid. The relatively high incidence of PBCC in the lower lid and medical canthal area could perhaps be explained by local conditions other than sun exposure. Perhaps the presence of thin epithelium in the medial canthal area allows more UVR to reach the cell of basal layer.

Table 4: Showing postoperative complications and their treatment.

Complication	No of cases	Treatment
	n (%)	
Preseptal cellulitis		Intravenous antibiotics (Cepharadine 500 mg x 8 hourly, Gentamycine 80 mg 8 hourly) for five

		days.
Corneal abrasion from lid margin suture cut ends	04 (16.66).	Removal of irritating suture at lid margin
Exposure keratopathy	04 (16.66)	Artificial tears and lubricants 1 hourly.
Restriction of eye lid function	04 (16.66)	Release of suture tension
Ectropion	03 (12.50)	Release with full thickess arm skin graft.
Partial loss of skin graft due to hema- oma collection	02 (8.33)	Secondary intention healing.
Epidermal loss	01 (4.16)	Antiseptic dressing.

However the large difference in tumor localization between the upper and lower eye lids is difficult to explain on these grounds^{21,22}. In our study 41.44% of PBCC and in study of GunLindgren et al 68% of PBCC were mainly located on the lower eye lids²³. The lack of association between relative UVR exposure on the eye lids and PBCC location indicates that UVR exposure only partially explained the etiology of periorbital PBCC and there are probably other, yet unidentified, factors that contribute to the development of these tumors²⁴. It is evident from recurrences that PBBC on the medial-canthus is more likely to recur than one located anywhere else in the lid region. This may be due to the complex anatomy of medial-canthal tendon, of the canalicular system, and

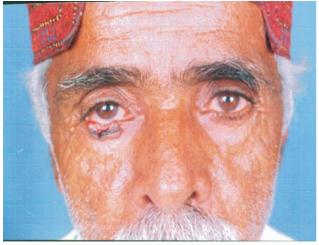

Preoperative Photograph

Fig. 1: 60 years old male with right lower lid PBCC

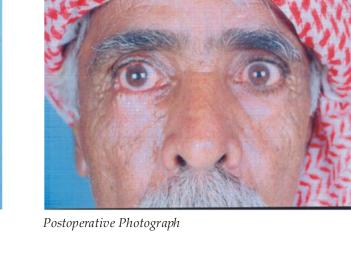

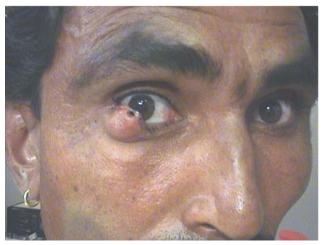

Preoperative Photograph
Fig. 2: 45 years old male with right lower lid PBCC

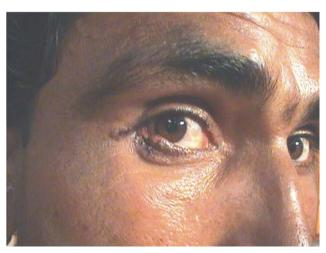

Postoperative Photograph

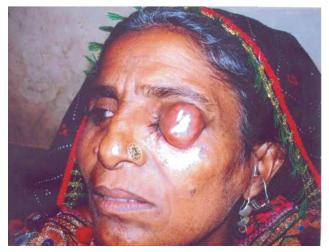

Preoperative Photograph

Fig. 3: 55 years old female with left upper eye lid PBCC

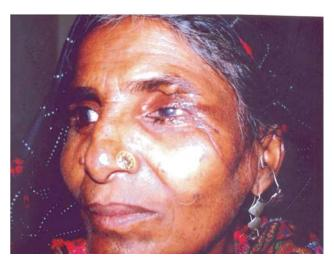

Postoperative Photograph

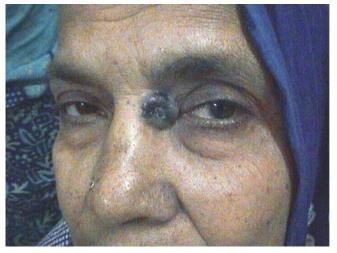

Preoperative Photograph

Fig. 4: 60 years old female with left eye medial canthal PBCC

of the orbital septal attachments. Not only are these predisposed to early indepth extension of the tumor, but the lacrimal drainage system induces the surgeon to be more cautious during tumor excision than in the case at other location in the lid region²⁵. Like the study of Stefan Pieh et al, we notice that greatest risk of recurrence exists for PBBC in the medial canthus, for those with an indepth extension, and for the sclerosing type. The recurrence rate increases after every operation for high risk cases, consideration should be given to adjuvant treatment such as radiotherapy²⁵. According to previously published reports, residual tumors remain the margins of resection after upto 50% of surgical PBCC excisions performed without intraoperative histological control excision method (Moh's Technique)26,27, but at our place where Moh's technique facility is not available, we have seen only 12.50% recurrence rate in the 5 years and more followup period with clinical control excision method. R.M Conway et al seen 9.7% recurrence rate of PBCC with clinical control excision method²⁸. The persons with hereditary and environmental risk factors are advised to avoid sunlight exposure by the choice of out door activities, seeking shadow, facing away from sun, wearing hat and sunglasses²⁹.

CONCLUSION

Early presentation of patient in the initial stage of the tumor will allow simple primary wound closure with less functional tissue loss and this also result decreased risk of tumor recurrence and cosmetic blemish.

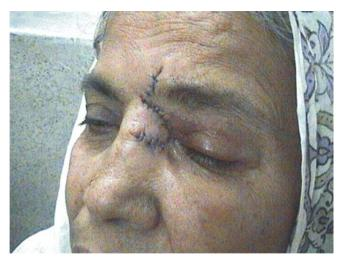

Postoperative Photograph

Author's affiliation

Dr. Partab Rai Assistant Professor Department of Ophthalmology Chandka Medical College and Hospital Larkana

Prof. Syed Imtiaz Ali Shah Department of Ophthalmology Chandka Medical College and Hospital Larkana

Dr. Muhammad Saeed Iqbal

Ashoke Kumar Assistant Professer Department of Ophthalmology Liaquat University of Health & Medical Science Jamshoro, Hyderabad

Assistant Professor Ophthalmology Sir Syed College of Medical Sciences Hospital Qayyumabad, Korangi Raod Karachi Dr. Memon Mohammad Khan Assistant Professor & Head of Ophthalmology Department Kulsoom Bai Walika Social Security Serives Site Area Mangho Peer Karachi

Dr. Nasir Bhatti Assistant Professor Isra Postgraduate Institute of Ophthalmology Old Than Village Memon Ghoth Maleer, Karachi

REFERENCE

- Abeloff MD, Armitage JO, Niederhuber JE, et al. Clnical oncology. 3rd edi. Orlondo, FL: Churchill Livingstone; 2004: 449-5-452.
- Aurora AL, Blodi FC. Lesions of the eye lid. A clinicopathological study. Surv Ophthalmol. 1970; 15: 94-104.
- 3. Dahl E, Aberg M, Rausing A, et al. Basal cell carcinoma. Cancer 1992; 70: 108.
- Lober CW, Fenske NA. Basal cell, squamous cell and sebaceous gland carcinomas of the periorbital region. J Am Acad Dermatol. 1991; 25: 685-90.
- 5. **Miller SJ.** Etiology and Pathogenesis of BCC. Clin. Dermatol 1995; 13: 527-36.
- Habif TP. Clinical Dermatology. 4th edi. St. Louis, MO: Mosby, Inc. 2004; 724–35.
- 7. **Diepgen TL, Mahler VM.** The epidemilogy of skin cancer. Br T Demator. 2002; 146: 1-6.
- Lear JT, Tan BB, Smith AP, et al. Risk factors for basal cell carcinoma in the UK: case-control study in 806 patients. J R Soc Med. 1997; 90: 371-4.
- Gallagher RP, Hill GB, Bajdik CD, et al. Sunlight exposure, pigmentary factors, and risk of nonmelanocytic skin cancer. Arch Dermatol. 1995; 131: 157-63.
- Ramachandran S, Fryer AA, Smith AG, et al. Cutaneous basal cell carcinomas: distinct host factors are associate with the development of tumors on the trunk and on the head and neck. Cancer 2001; 92: 354-8.
- Silverman MK, Kopf AW, Bart RS, et al. Recurrence rates of treated basal cell carcinomas. Part 2: curettageelectrodessication. J Dermatol Surg Oncol. 1991; 17: 720-6.
- Silverman MK, Kopf AW, Bart RS, et al. Recurrence rates of treated basal cell carcinomas. Part 3: surgical excision. J Dermatol Surg Oncol. 1992; 18: 471-6.
- Row DE, Carroll RJ, Day CL Jr. Mohs surgery is the treatment of choice for recurrent (previously treated) basal cell carcinoma. J Dermatol Surg Oncol. 1989; 15: 424-31.
- Peng Q, Warloe T, Berg K, et al. S-Aminolevulinic acidbased photodynamic therapy. Cancer. 1997; 79: 2282-308.
- 15. Marks R, Gebauer K, Shumack S, et al. Imiquimod 5% cream in the treatment of superficial basal cell carcinoma:

- results of a multicentre 6-week dose-response trail. J Am Acad Dermatol. 2001; 44: 807-13.
- Kuflik EG, Gage A. The fiver-year cure rate achieved by cryosurgery for skin cancer. J Am Acad Dermatol. 1991; 141: 1002-4.
- Silverman MK, Kopf AW, Gladstein AH, et al. Recurrence rates of treated basal cell carcinomas. Part 4: x-ray therapy. J Dermatol Surg Oncol. 1992;18: 549-54.
- Saccini V, Lovo GF, Arioli N. Carbon dioxide laser in scalp tumor surgery. Laser Surg Med. 1941; 42: 6-11.
- Collin JRO. Basal Cell Carcinoma in the eye lid region Br J Ophthalmol. 1976; 60: 806–10.
- Krickler A, Armstrong BK. English Dr Sun exposure and non-melanotic skin cancer. Cancer Cause Control. 1994; 5: 367-92.
- Doxanas MT, Green WR, Iliff CE. Factors in the successful surgical management of basal cell carcinomas of the eyelids. Am J Ophthalmol. 1981; 91: 726-36.
- Lederman M. Radiation treatment of cancer of the eyelids. Br J Ophthalmol. 1976; 60: 794-805.
- GunLindgren, Brain L diggey. Olle Larko- Basal Cell Carcinoma of the eye lids and solar ultraviolet radiation exposure. Br. J Ophthalmol. 1998; 1412–5.
- 24. **Lindgren G, Diffey BL, Larkö O, et al.** Basal cell Carcinoma of the eye lids and solar UVR exposure. Br J Ophthalmol. 1998; 82: 1412–5.
- Pieh S, Kuchar A, Novak P, et al. Long term result after surgical basal cell carcinoma excision in the eyelid region. Br J Ophthalmol. 1999; 83: 85-8.
- Einaugler RB, Henkind P. Basal Cell epithelioma of the eye lid: apparent incomplete removal. Am J Ophthalmol. 1969; 67: 413-7.
- Rakofsky SI. The adequacy of surgical excision of basal cell carcinoma. Ann Ophthalmol. 1990; 75: 275-9.
- 28. Conway RM, Themel S, Holbach LM. Surgery for primary basal cell carcinoma including the eye lid margins with intra operative from section control: Comparative interventional study with a minimum clinical follow up of 5 years. Br J ophthalmol. 2004; 88: 236-8.
- Sliney DH. UV radiation ocular exposure dosimetry. Doc Ophthalmol. 1995; 88: 243-54.

Quiz: Glaucoma

Answers:

1.	a	7.	a
2.	b	8.	d
3.	d	9.	b
4.	a	10.	C
5.	d	11.	a
6.	b	12.	d

13. d 14. b