CONTENTS

# PJOHNS

### **EDITORIAL**

4 People Giving Hope in the Time of COVID-19: They Also Serve Who Care and Share Lapeña JF

### **REVIEW ARTICLE**

6 Otorhinolaryngology Out-Patient Practice in the "Post"-COVID-19 Era: Ensuring a Balance Between Service and Safety Lapeña JF, Abes FL, Gomez MAT, Villafuerte CVL, Roldan RA, Fullante PB, Carrillo RJC, Paber JEL, Isla AT, Alcances - Inocencio R, Cabazor JB, Caro RM, Guzman MFP

### **ORIGINAL ARTICLES**

- 30 Radiologic Study of the Nasal Septal Swell Body and its Relationship to Septal Deviation Mendoza VM, Gelera JE, Sison CZI, Dizon FAD, Manalo JML
- 33 Air Pollution and Nasal Mucociliary Clearance Time among Urban and Rural Residents in Two Philippine Communities Joson SN. Laxamana JO
- 36 Post-Operative Bleeding in Tonsillectomy versus Tonsillectomy with Fossa Closure in a Tertiary Military Hospital: A Cohort Study Reyes NKS
- 39 Transoral Endoscopic Thyroidectomy Vestibular Approach (TOETVA) for Thyroid Nodules: A Series of the First 10 Patients in a Single Institution Maliwat LY, Malahito RRG, Llanes EGDV
- 46 Prognostic Value of Thyroidectomy and Tracheostomy in Anaplastic Thyroid Carcinoma Garcia CVL, Cabungcal ACA, Pontejos AQY
- 51 Effectiveness of the Philippine Health Insurance Corporation Case Rate System for Thyroidectomy in a Tertiary Government Hospital Ramos JAP, Untalan FMB

### **CASE REPORTS**

- 56 Primary Intraosseous Carcinoma of the Mandible: A Case Report Doroy GAR, Gelbolingo NL
- 60 Bilateral Facial Nerve (Bell's) Palsy in a 24-Year-Old Woman: A Case Report Tolentino CQ, Cruz ETS
- 63 Thyroglossal Duct Carcinoma with Concurrent Papillary Thyroid Carcinoma: A Case Report Lahoz ACF, Grullo PER, Carrillo RJC

# PRACTICE PEARLS

66 Techniques in the Safe Use of Polycaprolactone in Structural Rhinoplasty Yap EC

## **FEATURED GRAND ROUNDS**

13. Gorlin-Goltz Syndrome: Multiple Basal Cell Carcinoma, Bifd Rib, Palmar and Plantar Pits in a 50-year-old Woman Balatibat EM, Borbe BB, Castañeda SS

### FROM THE VIEWBOX

74 Eye Movement Autophony: A Unique Presenting Symptom of Semicircular Canal Dehiscence Syndrome Yang NW

### UNDER THE MICROSCOPE

76 Botryoid Odontogenic Cyst Carnate JM

# LETTERS TO THE EDITOR

- 78 Surviving COVID-19 Pneumonia at Home: COVID Case #1906 Flor JF
- 80 On the Representative CT Image of an Otic-Disrupting Fracture
  Yang NW
- 81 Response from the Authors Chua R, Lacanilao R

### PASSAGES

- 82 Edilberto M. Jose, MD (1946-2019): Otorhinolaryngologist, Head and Neck Surgeon, Mentor, Friend Caro RM
- 83 Carlos P. Reyes, MD (1940 2020): Little-Known but Significant Pioneer Abes GT

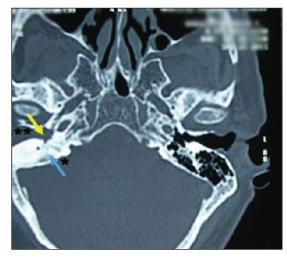

People Giving Hope in the Time of COVID-19: They Also Serve Who Care and Share

Otorhinolaryngology Out-Patient Practice in the "Post"-COVID-19 Era: Ensuring a Balance Between Service and Safety

Radiologic Study of the Nasal Septal Swell Body and its Relationship to Septal Deviation

Air Pollution and Nasal Musceiliary Clearance Time among Lithan and Rural Residents in Ti

Air Pollution and Nasal Mucociliary Clearance Time among Urban and Rural Residents in Two Philippine Communities

Post-Operative Bleeding in Tonsillectomy versus Tonsillectomy with Fossa Closure in a Tertiary Military Hospital: A Cohort Study

Transoral Endoscopic Thyroidectomy Vestibular Approach (TOETVA) for Thyroid Nodules: A Series of the First 10 Patients in a Single Institution

Prognostic Value of Thyroidectomy and Tracheostomy in Anaplastic Thyroid Carcinoma

Effectiveness of the Philippine Health Insurance Corporation Case Rate System for Thyroidectomy in a Tertiary Government Hospital

Primary Intraosseous Carcinoma of the Mandible: A Case Report

Bilateral Facial Nerve (Bell's) Palsy in a 24-Year-Old Woman: A Case Report

Thyroglossal Duct Carcinoma with Concurrent Papillary Thyroid Carcinoma: A Case Report

Techniques in the Safe Use of Polycaprolactone in Structural Rhinoplasty

Gorlin-Goltz Syndrome: Multiple Basal Cell Carcinoma, Bifid Rib, Palmar and Plantar Pits in a 50-year-old Woman Eye Movement Autophony: A Unique Presenting Symptom of Semicircular Canal Dehiscence Syndrome Botryoid Odontogenic Cyst

Surviving COVID-19 Pneumonia at Home: COVID Case #1906

On the Representative CT Image of an Otic-Disrupting Fracture

and Response from the Authors

Edilberto M. Jose, MD (1946-2019): Otorhinolaryngologist, Head and Neck Surgeon, Mentor, Friend Carlos P. Reyes, MD (1940 - 2020): Little-Known but Significant Pioneer

# **COVER IMAGES**

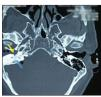

"Plain CT Scan, Axial view showing Antral Soft-tissue Density" By Dann Joel C. Caro, MI

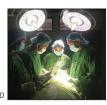

"Bosyo" Sony RX 100 M4 By Lyndon Henry T. Dacanay, MD

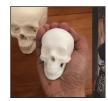

"3D Printed Skull" Polylactic Acid Material By Rene Louie C. Gutierrez, MD



"Old Customs, New Technology" Fujifilm X-T1, 35mm f2.0 By Michael Joseph C. David, MD



"Curimao House"
Oil on Canvass, 19.5" x 29.5"
By Ruzanne M. Caro, MD