CONTENTS

# PJOHNS

### **EDITORIAL**

4 Seasons and Times, Reasons and Rhymes: Di Niyo Ba Naririnig? Lapeña JFF

### **ORIGINAL ARTICLES**

- 6 Effectiveness of Levodropropizine on Post-Operative Sore Throat After Endotracheal Intubation for Head and Neck Surgery: A Double-Blind Randomized Controlled Trial Ducto IM, Cachuela JE
- 11 Efficacy of Carragelose® Nasal Spray Impregnated Versus Mupirocin Ointment Impregnated Nasal Packs on Mucosal Healing after Endoscopic Sinus Surgery: A Double-Blind, Non-Randomized, Right-Left Side Comparison Lo JBB, Cruz ETS
- 17 The Relationship of Surgeon Handedness and Experience on Operative Duration and Hearing Improvement in Ipsilateral and Contralateral Otologic Surgeries

  Barzaga GT
- 22 Assessment of Nasal Airflow and Pain, Safety and Cost of an Improvised Nasal Airway (Nasogastric) Tube After Endoscopic Sinus Surgery Rojo JGC, Ramos RZH
- 27 Prevalence of Diabetes Mellitus and Clinicodemographic Profiles of Patients with Head and Neck Infections in a Philippine Tertiary Government Hospital Santos JM
- 32 Head and Neck Symptoms as Predictors of Outcome in Tetanus Patients
  Carlos-Hiceta AC, Carrillo RJD, Lapeña JFF
- 37 A Linguistic Validation Study on the Filipino Dizziness Handicap Inventory Agustin SN, Ureta CV, Almazan NA

## **CASE REPORTS**

- 41 Blindness from Fungal Rhinosinusitis of the Paranasal Sinuses: A Case Report de Jesus DRT, Estolano PJL
- 44 Endoscopic Management of a Large Tornwaldt Cyst: A Case Report Espinosa WZ, David MJC
- 48 A Case Report of Maxillary Calcifying Epithelial Odontogenic Tumor in a Teenage Girl Magno JPM, Hernandez JG, del Mundo DAA

# PRACTICE PEARLS

51 On the Importance of Proper Window and Level Settings in Temporal Bone CT Imaging Yang NW

# FEATURED GRAND ROUNDS

55 Reconstruction of a Large Nasal Alar Squamous Cell Carcinoma Defect Using a Superiorly-Based Nasolabial Flap Cordero JCB

# UNDER THE MICROSCOPE

59 Odontogenic Keratocyst Carnate JM

### LETTER TO THE EDITOR

61 "The Laryngectomee Guide" Philippine Edition Brook I

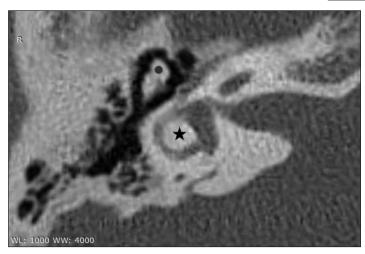

Seasons and Times, Reasons and Rhymes: Di Niyo Ba Naririnig?

Effectiveness of Levodropropizine on Post-Operative Sore Throat After Endotracheal Intubation for Head and Neck Surgery: A Double-Blind Randomized Controlled Trial

Efficacy of Carragelose® Nasal Spray Impregnated Versus Mupirocin Ointment Impregnated Nasal Packs on Mucosal Healing after Endoscopic Sinus Surgery: A Double-Blind, Non-Randomized, Right-Left Side Comparison

The Relationship of Surgeon Handedness and Experience on Operative Duration and Hearing Improvement in Ipsilateral and Contralateral Otologic Surgeries

Assessment of Nasal Airflow and Pain, Safety and Cost of an Improvised Nasal Airway (Nasogastric) Tube After Endoscopic Sinus Surgery

Prevalence of Diabetes Mellitus and Clinicodemographic Profiles of Patients with Head and Neck Infections in a Philippine Tertiary Government Hospital

Head and Neck Symptoms as Predictors of Outcome in Tetanus Patients A Linguistic Validation Study on the Filipino Dizziness Handicap Inventory Blindness from Fungal Rhinosinusitis of the Paranasal Sinuses: A Case Report Endoscopic Management of a Large Tornwaldt Cyst: A Case Report

A Case Report of Maxillary Calcifying Epithelial Odontogenic Tumor in a Teenage Girl
On the Importance of Proper Window and Level Settings in Temporal Bone CT Imaging
Reconstruction of a Large Nasal Alar Squamous Cell Carcinoma Defect Using a SuperiorlyBased Nasolabial Flap

Odontogenic Keratocyst

"The Laryngectomee Guide" Philippine Edition

# COVER IMAGES



"Axial CT of the temporal bone on a bone window setting (WW 4000, WL 1000); black dot, head of malleus; black star, central bony island of lateral semicircular canal." By Nathaniel W. Yang, MD

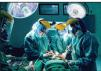

"Pandemic"
ORL-HNS in the Frontline
Canon 5D Mark 2
EF 24-70mm
By Rene Louie C. Gutierrez, MD, MHA



"WARPED"

ORL-HNS in the Frontline
Insta 360+ IPhone Xs
By Rene Louie C. Gutierrez, MD. MHA



FB\_IMG\_1528793889969

Rv Anna Carliassa P Arriola MD



"Mystical Garden" Watercolor and Pen 9x12 inches By Teresa Paz G. Pascual, MD