CONTENTS

PHILIPPINE JOURNAL OF OTOLARYNGOLOGY-HEAD AND NECK SURGERY

Vol. 36 No. 2 July - December 2021



EDITORIAL

COVID-19 and Climate Change: Signing Up for Our 4 Impossible Dream Lapeña JFF

SPECIAL ANNOUNCEMENT

Global Health Community Calls for Climate Action Ahead of COP26 to Avert "Biggest Health Threat Facing Humanity'

ORIGINAL ARTICLES

- Pre-Operative Temporal Bone CT Scan Readings and Intraoperative Findings During Mastoidectomy Toral DB, Laganao CRD
- Endoscopic Type I Tympanoplasty in 70 Patients with 13 Chronic Otitis Media: A Preliminary Report Singh B, Pal P, Osahan HS, Sood AS
- 18 Determination of Ambient Noise Levels in the Medical and Surgical Intensive Care Units and Adult Ward of the Makati Medical Center Chan-Zamora JP, Cedeño JRR, Guzman PB, Bigalbal JL
- 22 Cerebro-Spinal Fluid Leak in Skull Base Reconstruction Using Hadad - Bassagasteguy Flap after Endoscopic Endonasal Transsphenoidal Surgery: A Case Series Formalejo JP, Amable JP
- 25 Nasolabial Flap Reconstruction for Orofacial Defects: A Case Series Diaz RZ, Cabungcal AC
- Application of Open-Source 3D Planning Software 30 in Virtual Reconstruction of Complex Maxillofacial Defects Caro DJ, Pamintuan FG

CASE REPORTS

- Approach to a Sewing Needle in the Parapharyngeal Space: A Case Report 36 Bettadahalli V, Bhargava R, Kumar S
- 40 Single Stage Transoral Cordectomy and Medialization Thyroplasty in Early Glottic Squamous Cell Carcinoma: A Case Report Regalado - Go JAF, Flores TJ, Santiago AE

SURGICAL INNOVATIONS AND INSTRUMENTATION

- Aerosol and Droplet Particles Contained by Inexpensive Barrier Tent During Mastoidectomy: A COVID-19 Innovation Mangubat AD, Labra PJP
- Addressing Difficulty in Communication While 49 Wearing a Respirator Mask During the COVID-19 Pandemic by Using a Laryngophone Kongsun Ching LVC, Liu PLAA

FEATURED GRAND ROUNDS

Pyoderma Gangrenosum Initially Presenting as an Ulceration of the Ear Lobule 52 Dulnuan HG, Garcia CV, Tirona-Remulla A

FROM THE VIEWBOX

Post-traumatic Malleo-Incudal Complex Dislocation 55 Yang NW

UNDER THE MICROSCOPE

Acantholytic Squamous Cell Carcinoma Maganito SC, Carnate JM 57

CAPTOONS

Doknet's World Billones WU 59

PASSAGES

- Joselito B. Buluran, MD 60 Lacanilao RC
- 61 Ibarra R. Crisostomo, MD Bautista RA
- 62 Eusebio E. Llamas, MD Martinez NV
- Robie V. Zantua, MD 63 Zantua ACT

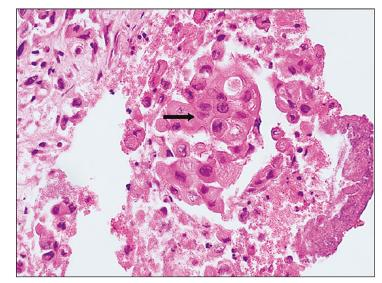

COVID-19 and Climate Change: Signing Up for Our Impossible Dream Global Health Community Calls for Climate Action Ahead of COP26 to Avert "Biggest Health Threat Facing Humanity"

Pre-Operative Temporal Bone CT Scan Readings and Intraoperative Findings During Mastoidectomy Endoscopic Type I Tympanoplasty in 70 Patients with Chronic Otitis Media: A Preliminary Report

- Determination of Ambient Noise Levels in the Medical and Surgical Intensive Care Units and Adult Ward of the Makati Medical Center
- Cerebro-Spinal Fluid Leak in Skull Base Reconstruction Using Hadad Bassagasteguy Flap after Endoscopic Endonasal Transsphenoidal Surgery: A Case Series
- Nasolabial Flap Reconstruction for Orofacial Defects: A Case Series
- Application of Open-Source 3D Planning Software in Virtual Reconstruction of Complex Maxillofacial Defects
- Approach to a Sewing Needle in the Parapharyngeal Space: A Case Report
- Single Stage Transoral Cordectomy and Medialization Thyroplasty in Early Glottic Squamous Cell Carcinoma: A Case Report
- Aerosol and Droplet Particles Contained by Inexpensive Barrier Tent During Mastoidectomy: A COVID- 19 Innovation
- Addressing Difficulty in Communication While Wearing a Respirator Mask During the COVID-19 Pandemic by Using a Laryngophone
- Pyoderma Gangrenosum Initially Presenting as an Ulceration of the Ear Lobule
- Post-traumatic Malleo-Incudal Complex Dislocation
- Acantholytic Squamous Cell Carcinoma
- DokNet's World
- Joselito B. Buluran, MD
- Ibarra R. Crisostomo, MD
- Eusebio E. Llamas, MD

Robie V. Zantua, MD

COVER IMAGES

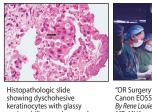

eosinophilic cytoplasm and

By Jose M. Carnate, Jr., MD

distinct intercellular bridges in a case of acantholytic squamous cell carcinoma (H and E, 400x)



planning

By Dann Joel C. Caro, MD

Canon EOS5DMk2 By Rene Louie C. Gutierrez,

MD. MHA

Post-operative CT after complex maxillary reconstruction using 3D





"Peace, Hope and Love Watercolor on Paper, 18"x12' By Victoria C. Sarmiento., MD