PHILIPPINE JOURNAL OF OTOLARYNGOLOGY-HEAD AND NECK SURGERY

lan C. Bickle, MB BCh BAO, FRCR¹ Fakrudin Salim, MB BCh, FEB ORL-HNS²

¹Department of Radiology ²Department of ENT RIPAS Hospital Bandar Seri Begawan Brunei

Correspondence: Dr. Ian C Bickle
Consultant Radiologist
Department of Radiology
RIPAS Hospital
Bandar Seri Begawan BA1710
Negara Brunei Darussalam
Phone: + 673 224 2424
Fax: + 673 224 2690
Email: firbeckkona@gmail.com
Reprints will not be available from the author.

The authors declared that this represents original material that is not being considered for publication or has not been published or accepted for publication elsewhere, in full or in part, in print or electronic media; that the manuscript has been read and approved by both authors, that the requirements for authorship have been met by each author, and that the authors believe that the manuscript represents honest work.

Disclosures: The authors signed disclosures that there are no financial or other (including personal) relationships, intellectual passion, political or religious beliefs, and institutional affiliations that might lead to a conflict of interest.



Creative Commons (CC BY-NC-ND 4.0) Attribution - NonCommercial - NoDerivatives 4.0 International

Post-Operative Temporal Lobe Encephalocele

This 24-year-old woman presented to ENT outpatients with an enlarging swelling in the right external auditory canal. A radical mastoidectomy for chronic suppurative otitis media with cholesteatoma had previously been undertaken at another institution. On clinical examination there was an otologic mass that was tender on probing.

High resolution imaging of the temporal bones and a subsequent MRI brain confirmed the mass was a temporal lobe encephalocele.

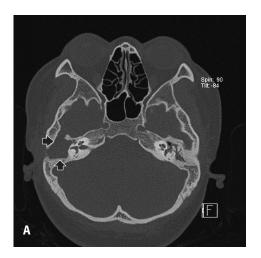

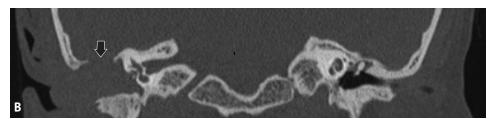

Figure 1. A. (axial) and **B.** (coronal) high resolution CT of the temporal bones showing **A.** Soft tissue (black arrows) within the mastoid cavity; and **B.** Large contiguous defect in the tegmen tympani (black arrow).

Philipp J Otolaryngol Head Neck Surg 2018; 33 (1): 59-60

© Philippine Society of Otolaryngology – Head and Neck Surgery, Inc.

FROM THE VIEWBOX



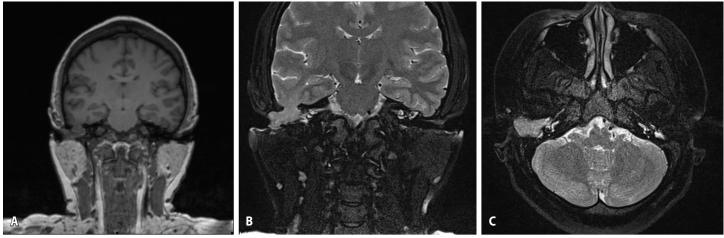

Figure 2. A. (T1 coronal), B. (T2 fat sat coronal and C. (T2 axial fat sat) MRI of the brain and IAMs show a large focus of the right inferior temporal lobe (white arrows) protrudes through the defect in the tegmen tympani into the post-surgical mastoid cavity.

A temporal lobe encephalocele is where a segment of the temporal lobe invaginates through a defect in the tegmen tympani. The brain is separated from the middle ear and mastoid process by an exceptionally thin layer of bone - the tegmen tympani. Damage to the tegmen compromises the barrier with the brain and may occur for a number of reasons. This includes congenital, traumatic, post-infectious, malignant invasion, post-radiation therapy and post-surgical causes. When this occurs the brain may extrude through the defect resulting in a temporal lobe encephalocele.

A bony defect alone, whatever the cause, is insufficient to always result in an encephalocele. Even with dehiscence of the tegmen the dura is capable of supporting the brain issue without herniation. Only when the integrity of the dura is compromised does an encephalocele occur.² This may be due to the underlying disease process (such as cholesteatoma causing an intracranial abscess) or both purposeful (opening dura to drain an adjacent intracranial abscess)/non-purposeful surgical intervention. Mainstream microsurgical techniques however have lowered the incidence of dural violation.3

Historically, infection was a major cause but with the ready availability of antibiotics and prompt management, the key contemporary cause is iatrogenic following mastoid surgery. However, the overall incidence is uncommon following otologic surgery. In a review of 25 years of middle ear/mastoid encephalocele cases, 77% were identified to be iatrogenic in origin.4

This patient presented with the finding of a mass observed in the external auditory canal. Less common findings at attendance include tympanic perforation, cholesteatoma, otorrhoea and meningitis.4

The key to diagnosis hinges on cross-sectional imaging: combined imaging with CT to assess the osseous structures and MRI for soft tissue review. The high-resolution CT (HRCT) of the temporal bones illustrates a large defect in the right tegmen tympani with a large soft tissue lesion occupying the post-surgical mastoid cavity abutting the tympanic membrane. (Figures 1A, B) The defect of 15mm in the tegmen was more than double the average of 7.2mm reported elsewhere. ⁴The MRI confirms the defect in the tegmen with the protrusion of a knuckle of the right temporal lobe and its overlying meninges through the defect into the mastoid cavity. The dumb-bell appearance is typical with the narrower neck at the site of the tegmental dehiscence. The extruded brain occupies the post-operative middle ear cavity. (Figures 2 A, B and C) The defect size and volume of herniated brain can be accurately assessed, both of which may be key determinates of the type of surgical procedure.

Revision mastoidectomy with repair of the tegmen defect and dural integrity using a combined intracranial-mastoid approach is planned as a joint case with neurosurgical colleagues.

REFERENCES

- 1. McMurphy AB, Oghalai JS. Repair of iatrogenic temporal lobe encephalocele after canal wall down mastoidectomy in the presence of active cholesteatoma. Otol Neurotol. 2005 Jul:26(4):587-94 PMID:16015151
- 2. Neely JG, Kuhn JR. Diagnosis amd treatment of iatrogenic cerebrospinal fluid leak and brain herniation during or following mastoidectomy. Laryngoscope 1985 Nov;95(11):1299-300. PMID:4058205
- 3. Glasscock ME 3rd, Dickins JR, Jackson CG, Wiet RJ, Feenstra L. Surgical management of brain tissue herniation into the middle ear and mastoid. Laryngoscope. 1979 Nov;89(11):1743-54. DOI: 10.1288/00005537-197911000-00005 PMID:502695
- Jackson CG, Pappas DG Jr, Manolidis S, Glasscock ME 3rd, Von Doersten PG, Hampf CR, Williams JB, Storper IS. Brain herniation into the middle ear and mastoid: concepts in diagnosis and surgical management. Am J Otol. 1997 Mar;18(2):198-205. PMID:9093677.