

IN-DEPTH REVIEW

A Systematic Review of Neurovascular Complications in Patients with Pseudoxanthoma Elasticum

Colin M. Domzalski¹, Nancy W. Wei¹, Mark G. Lebwohl, MD¹

¹The Kimberly and Eric J. Waldman Department of Dermatology, Icahn School of Medicine at Mount Sinai Hospital, New York, NY

ABSTRACT

Background: Pseudoxanthoma elasticum (PXE) is a rare, hereditary connective tissue disorder characterized by ectopic calcification of multiple organ systems. Cardiovascular complications secondary to accelerated atherosclerosis are well-documented in published literature; however, there is a paucity of studies that reviews serious neurovascular complications including CVA(cerebral vascular accident), TIA(Transient ischemic attack), and intracranial aneurysm in PXE patients.

Objective: To review current literature reporting cases of serious ischemic and hemorrhagic neurovascular complications in PXE patients as of September 2020 and reexamine current guidelines on antiplatelet therapy in PXE patients

Methods: A search of the PubMed database limited to English language case reports using the key words "pseudoxanthoma elasticum", "neuro*", "cerebr*", "CVA", "TIA", and "aneurysm" was performed.

Results: A total of 67 cases of cerebral disease were reported; ranging from ages 2-71 years from 12 countries. The most common neurovascular complication seen was ischemic stroke (68.7%) followed by TIA (20.8%), intracranial aneurysm (6.0%) and lastly hemorrhagic stroke (4.5%).

Conclusions: PXE patients have a greater incidence of ischemic strokes compared to the general population. Clinicians should thus monitor this patient population for signs of neurovascular complications and carefully weigh the benefits of antiplatelet therapy in patients with known neurovascular disease against the risk of bleeding.

INTRODUCTION

Pseudoxanthoma elasticum (PXE) is a rare connective tissue disorder characterized by fragmentation and ectopic calcification of elastic fibers in the skin, ocular, and cardiovascular systems. The disease is linked to loss of function mutations in the *ABCC6* genes and has a prevalence of 1 in 160,000 with a 2:1 female to male

ratio.^{1,2}Although there exist sporadic reports of acquired PXE, the majority of cases are inherited in an autosomal recessive fashion.³ Characteristic cutaneous and ophthalmic manifestations of PXE include the presence of yellow papules in a linear or reticular pattern that often coalesce into larger plaques most commonly overlying flexural surfaces and angioid streaks in Bruch's membrane, respectively.⁴ gastrointestinal and retinal Additionally.

hemorrhages are notable complications of PXE that generally result in the avoidance of long-term antiplatelet therapies in these patients.⁵ Paradoxically, PXE patients are known to be at greater risk than the general population for coronary artery disease and peripheral artery disease, likely secondary to PXE-associated calcification and atherosclerosis.⁶

Less commonly described in the literature are cerebrovascular complications resulting from PXE: ischemic infarction, intracranial aneurysm formation. and intracranial hemorrhage that can occur even in absence Although these of aneurysm. serious neurovascular events have the potential to result in permanent disability or death, current guidelines do not recommend prophylactic antiplatelet therapy for PXE patients due to the low incidence of these acute events and aforementioned risk of hemorrhage. Our systematic review of the literature aims to describe the prevalence and spectrum neurovascular of complications that may arise in PXE and use this context to re-examine current practice and guidelines regarding antiplatelet therapy in PXE patients.

METHODS

We performed a PubMed search using the key words "pseudoxanthoma elasticum", "neuro*", "cerebr*", "CVA", "TIA", "stroke" and "aneurysm" and limited our investigation to case reports and cohort studies appearing in the English-language literature. (Figure 1) Articles with an irrelevant publication type such as literature reviews. conference posters and editorials were abstracts, excluded. Articles wherein the full text was not available were excluded from review. We reviewed case descriptions appearing in the full text of 10 case reports and 5 cohort/cross-sectional studies in which adult and pediatric patients diagnosed with PXE presented with neurovascular complications including ischemic and hemorrhagic CVA, TIA and intracranial aneurysm.

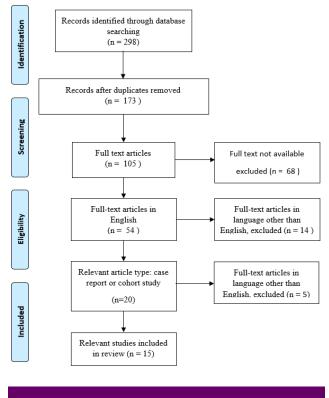

RESULTS

10 case reports and 5 cohort studies from 12 countries were reviewed with a total of 67 cases of cerebral disease reported in PXE patients ranging from ages 2 to 71 years. Publication years of the articles spanned from 1988-2020. The characteristics of PXE patients with neurovascular events from case studies vs cohort studies are listed in Tables 1 and 2 respectively. Overall, the most common neurovascular complications ischemic strokes (n=46, 68,7%) were followed by TIAs (n= 14, 20.8%). There 4 (6.0%) reports of intracranial were aneurysm formation and 3 (4.5%) cases of hemorrhagic strokes. Of the 13 PXE ischemic CVAs subjects whose were



Case report	Age	Male	Female	Country	lschemic CVA	Hemorrhagic CVA	ΤΙΑ	Aneurysm
Aralikatti et al ¹²	36	1	0	United Kingdom	1	0	0	0
Araki et al ¹³	63	1	0	Japan	1	0	0	0
Bertamino et al ¹⁴	5 2	0 1	1 0	Italy	2	0	0	0
Bock et al ¹⁵	38	1	0	Switzerland	1	1	0	0
Defillo et al ¹⁶	NR	0	2	United States	0	0	0	2
Del Zotto et al ¹⁷	39	0	1	Italy	1	0	0	0
Hirano et al ¹⁸	47 54 62	1 0 0	0 1 1	Japan	1 1 1	0 0 0	0 0 0	0 0 0
Kumar et al ¹⁹	65	1	0	India	1	0	0	1
Lanfranconi et al ¹⁰	62	1	0	Italy	1	0	0	0
Pavlovic et al ²⁰	47 49 71	0 1 0	1 0 1	Serbia	1 1 1	0	1	0

Table 1. Characteristics of PXE patients with neurovascular complications across case studies

Table 2. Characteristics of included cohort studies and cross-sectional studies

Study	Mean Age (SD)	Male sex %	Country	Study Design	Cerebral disease	PXE patients	Cerebral disease n (%)
Kauw et al ²¹	61 (12)	26	Netherlands	PFU	Ichemic CVA, intracranial hemorrhage, intracranial aneurysm	178	31 (17%)
Neldner et al ²²	29.5 (NR)	30	USA/Canada	Cross- sectional	Ruptured cerebral aneurysm	100	1 (1%)
Omarjee et al ²⁵	NR	NR	France	RR	Ischemic CVA, hemorrhagic CVA	151	13 (8.6%)
Van den Berg et al ²³	31.4 (NR)	37	Netherlands	PFU	Ischemic CVA	94	8 (8.5%)
Vanakker et al ²⁴	52 (NR)	40	Belgium	Cross- sectional	Ischemic CVA	42	6 (14%)

NR: not reported; PFU: Prospective follow-up; RR: Retrospective review



	Ischemic CVA, n (%)	Hemorrhagic CVA, n (%)	TIA, n (%)	Intracranial aneurysm, n (%)	Total n
Neurovascular complication	46 (68.7%)*	4 (6.0%)	14 (20.8%)	3 (4.5%)	67
Small artery	12	0	0	0	12
Large artery	2	0	0	0	2

Table 3. Reported neurovascular complications in PXE patients

*Percentages are calculated over total # of neurovascular complications in PXE patients (67)

attributed to a specific location of infarct, 12 (92.3%) had infarctions in small arteries of the brain, whereas only 1 patient's CVA involved infarction of a large cerebral artery. (See Table 3 for summary of neurovascular complications)

Within the individual cohort studies, Van der Berg et al analyzed 100 patients affected by PXE, followed-up for 17.1 years, and found 8 % incidence of stroke.²³ Kauw et al found a comparable 8% incidence of stroke within their 178 PXE patient cohort.²¹ In their smaller 42 patient cohort, Vanakker et al found a 14% incidence of ischemic CVAs in their smaller cohort of 42 PXE patients.²⁴

DISCUSSION

The pathogenesis of cardiovascular disease in PXE is characterized by progressive calcification in the medial layers of medium and small sized arteries. Previous studies have shown that pathogenic variants in the ABCC6 gene are associated with an increased risk for ischemic stroke in humans.⁸ lt is thus reasonable to PXE hypothesize that patients would therefore be at higher risk for ischemic and hemorrhagic neurovascular events when compared to the general population. Accordingly, individual cohort studies Van der Berg et al and Kauw et al found an 8% prevalence for ischemic CVAs in PXE patients, compared to the 3% prevalence for ischemic CVAs seen in the general population.⁹ Relative risk of developing

ischemic strokes is estimated to be 3.6 in PXE patients less than 65 years compared with the general population (95 % 3.3-4.0).23,21 confidence interval As demonstrated in Bertamino et al and Araki et al, an ischemic stroke can be a rare presenting symptom in both pediatric and adult cases of PXE.14, 13 While an increased risk for neurovascular events in the general initiation population warrants the of prophylactic antiplatelet therapy, there is no current consensus on antiplatelet in PXE patients.⁵ While the 100 patient cohort in Van der Berg et. Al had 8 patients with ischemic CVAs, 17 patients from the same cohort developed serious gastrointestinal bleeding, one of whom suffered a fatal hemorrhage while taking aspirin.²³

Liagat et al reported a PXE patient who successful coronary underwent arterv bypass surgery and was discharged on aspirin 81 mg daily and apixaban 2.5mg BID without bleeding complications.⁵ Lanfranconi reported successful intravenous et al thrombolytic treatment of acute ischemic stroke in a 62 year old male PXE patient that resulted in resolution of neurological symptoms without bleeding complication.¹⁰ However, there were no case reports regarding use of aspirin as primary prevention for neurovascular events in PXE patients.

CONCLUSION

In conclusion, PXE patients are at higher risk than the general population for November 2020 Volume 4 Issue 6



developing neurovascular disease. especially ischemic stroke. Clinicians should thus monitor PXE patients for neurological symptoms suggestive of neurovascular disease at visits. Given that bleeding complications are more common than ischemic stroke, anti-platelet therapy as primary prevention for PXE patients without known neurovascular disease is currently not recommended. Further studies must be conducted to determine the safety and efficacy of aspirin and thrombolytic therapy in the treatment and secondary prevention neurovascular complications in PXE of patients.

Conflict of Interest Disclosures: None

Funding: None

Corresponding Author:

Nancy W Wei 5 East 98th Street, 5th floor New York, NY 10029 Phone: 212-241-7568 Fax: 212-987-1197 Email: <u>nancy.wei@mountsinai.org</u>

References:

- Bergen, Arthur A. B., et al. "ABCC6 And Pseudoxanthoma Elasticum." *Pflügers Archiv -European Journal of Physiology*, vol. 453, no. 5, 2006, pp. 685–691., doi:10.1007/s00424-005-0039-0.
- D'Marco L, Lima-Martínez M, Karohl C, Chacín M, Bermúdez V. Pseudoxanthoma Elasticum: An Interesting Model to Evaluate Chronic Kidney Disease-Like Vascular Damage without Renal Disease. *Kidney Dis (Basel)*. 2020;6(2):92-97. doi:10.1159/000505026
- Ringpfeil F, McGuigan K, Fuchsel L, et al. Pseudoxanthoma elasticum is a recessive disease characterized by compound heterozygosity. *J Invest Dermatol*.2006;126(4):782-786. doi:10.1038/sj.jid.5700115
- Risseeuw S, Ossewaarde-van Norel J, van Buchem C, Spiering W, Imhof SM, van Leeuwen R. The extent of angioid streaks correlates with macular degeneration in pseudoxanthoma elasticum [published online ahead of print, 2020

Jul 20]. Am J Ophthalmol. 2020;S0002-9394(20)30379-2. doi:10.1016/j.ajo.2020.07.022

- Liaqat M, Heymann WR. Anticoagulation in Patients with Pseudoxanthoma Elasticum. *Skinmed*. 2017;15(4):319-320. Published 2017 Aug 1.
- Veken, Bieke Van Der, et al. "Development of Atherosclerotic Plaques in a Mouse Model of Pseudoxanthoma Elasticum." *Acta Cardiologica*, vol. 69, no. 6, 2014, pp. 687–692., doi:10.1080/ac.69.6.1000012.
- Roach, E. Steve, and Monica P. Islam. "Pseudoxanthoma Elasticum." *Neurocutaneous Syndromes Handbook of Clinical Neurology*, 2015, pp. 215–221., doi:10.1016/b978-0-444-62702-5.00015-9.
- De Vilder EYG, Cardoen S, Hosen MJ, et al. Pathogenic variants in the ABCC6 gene are associated with an increased risk for ischemic stroke. *Brain Pathol.* 2018;28(6):822-831. doi:10.1111/bpa.12620
- Benjamin EJ, Virani SS, Callaway CW, et al. Heart Disease and Stroke Statistics-2018 Update: A Report From the American Heart Association [published correction appears in Circulation. 2018 Mar 20;137(12):e493]. *Circulation*. 2018;137(12):e67e492. 11
- Lanfranconi S, Ghione I, Valcamonica G, Corti SP, Bonato S, Bresolin N. Safety and efficacy of rt-PA treatment for acute stroke in pseudoxanthoma elasticum: the first report [published online ahead of print, 2020 May 26]. J Thromb Thrombolysis. 2020;10.1007/s11239-020-02150-3. doi:10.1007/s11239-020-02150-3
- Li Q, Guo H, Chou DW, et al. Warfarin accelerates ectopic mineralization in Abcc6(-/-) mice: clinical relevance to pseudoxanthoma elasticum. *Am J Pathol.* 2013;182(4):1139-1150. doi:10.1016/j.ajpath.2012.12.037
- Aralikatti AK, Lee MW, Lipton ME, Kamath GG. Visual loss due to cerebral infarcts in pseudoxanthoma elasticum. *Eye (Lond)*. 2002;16(6):785-786. doi:10.1038/sj.eye.6700173
- Araki Y, Yokoyama T, Sagawa N, et al. Pseudoxanthoma elasticum diagnosed 25 years after the onset of cardiovascular disease. *Intern Med.* 2001;40(11):1117-1120. doi:10.2169/internalmedicine.40.1117
- Bertamino M, Severino M, Grossi A, et al. ABCC6 mutations and early onset stroke: Two cases of a typical Pseudoxanthoma Elasticum. *Eur J Paediatr Neurol*. 2018;22(4):725-728. doi:10.1016/j.ejpn.2018.04.002

SKIN

- Bock, Andreas, and Guido Schwegler.
 "Intracerebral haemorrhage as first manifestation of Pseudoxanthoma elasticum." *Clinical neurology and neurosurgery* 110.3 (2008): 262-264.
- Defillo A, Nussbaum ES. Intracranial aneurysm formation in siblings with pseudoxanthoma elasticum: case report. *J Neurosurg Sci*. 2010;54(3):105-107.
- Del Zotto E, Ritelli M, Pezzini A, et al. Clinical, neuroradiological and molecular features of a patient affected by pseudoxhantoma elasticum associated to carotid rete mirabile: case report. *Clin Neurol Neurosurg*. 2012;114(6):758-761. doi:10.1016/j.clineuro.2011.12.031
- Hirano T, Hashimoto Y, Kimura K, Uchino M. *Rinsho Shinkeigaku*. 1996;36(5):633-639.
- Kumar GN, Ragi KV, Nair PS. Pseudoxanthoma elasticum with cerebrovascular accident. *Indian J Dermatol Venereol Leprol.* 2007;73(3):191-193. doi:10.4103/0378-6323.32746
- 20. Pavlovic AM, Zidverc-Trajkovic J, Milovic MM, et al. Cerebral small vessel disease in pseudoxanthoma elasticum: three cases. *Can J Neurol Sci.* 2005;32(1):115-118. doi:10.1017/s0317167100016991
- Kauw F, Kranenburg G, Kappelle LJ, et al. Cerebral disease in a nationwide Dutch pseudoxanthoma elasticum cohort with a systematic review of the literature. *J Neurol Sci.* 2017;373:167-172. doi:10.1016/j.jns.2016.12.053
- 22. K.H. Neldner, Pseudoxanthoma elasticum, Clin. Dermatol. 6 (1) (1988) 1–159.
- 23. van den Berg JS, Hennekam RC, Cruysberg JR, et al. Prevalence of symptomatic intracranial aneurysm and ischaemic stroke in pseudoxanthoma elasticum. *Cerebrovasc Dis.* 2000;10(4):315-319. doi:10.1159/000016076
- 24. Vanakker, Olivier M., et al. "Novel Clinico-Molecular Insights in Pseudoxanthoma Elasticum Provide an Efficient Molecular Screening Method and a Comprehensive Diagnostic Flowchart." *Wiley Online Library*, John Wiley & Sons, Ltd, 21 Dec. 2007,

onlinelibrary.wiley.com/doi/10.1002/humu.9514/a bstract.

25. Omarjee L, Fortrat JO, Larralde A, et al. Internal Carotid Artery Hypoplasia: A New Clinical Feature in Pseudoxanthoma Elasticum. *J Stroke*. 2019;21(1):108-111. doi:10.5853/jos.2018.02705