BRIEF ARTICLE

Cutaneous Type Pemphigus Vulgaris of the Scalp: A Rare Unilesional Presentation

Stefanie Altmann, DO¹, Adam Chahine, MD¹, Jarett Casale, DO², Jessica Forbes, BS³, Sarah Ferrer-Bruker, DO^{1,4}

ABSTRACT

Pemphigus Vulgaris (PV) is the most common subtype of pemphigus, a rare group of autoimmune bullous diseases affecting the skin and mucous membranes. PV can be further subdivided into mucocutaneous and mucosal dominant types, depending on the extent of cutaneous involvement. Almost all cases of PV have mucosal involvement; however, a rare variant of cutaneous-only PV has been reported in the literature. To our knowledge, only two previous accounts of unilesional scalp PV have been reported. We present an unusual case of cutaneous-only PV involving the scalp.

INTRODUCTION

Pemphigus represents a rare group of autoimmune bullous diseases affecting the skin and mucous membranes with an incidence of 1 to 16 per million annually. 1,2 Pemphigus Vulgaris (PV) is the most common subtype, comprising 70% of all cases of pemphigus and can be further subdivided into mucocutaneous and mucosal dominant types, depending on the extent of cutaneous involvement. Almost all cases of PV have mucosal involvement; however, a rare variant of cutaneous-only PV has been reported in the literature.³ We present a case of cutaneous-only PV involving the scalp.

CASE PRESENTATION

A 36-year-old otherwise healthy Caucasian woman presented to the dermatology office

with a painful, pruritic, erythematous plaque isolated to the vertex scalp that had been present for one year. The patient had previously seen an outside provider and was a four-week oral prednisone prescribed taper. oral minocycline, ketoconazole shampoo, and gentamicin ointment. Minimal improvement was noted on this regimen, and the patient was still experiencing pain and irritation which led her to seek secondary evaluation by a dermatology physician. Physical examination at this time revealed a beefy red, macerated plague on her vertex scalp with overlying scale (Figure 1). No other cutaneous or mucosal lesions were noted. Two 4-mm punch biopsies were performed and sent for histopathological and immunohistochemical analysis. Laboratory studies included CBC, CMP, QuantiFERON-TB Gold, a hepatitis panel, and an HIV test.

Histopathology revealed suprabasilar acantholytic dermatitis at all levels of the epidermis (Figure 2). Direct

March 2021 Volume 5 Issue 2

¹Orange Park Medical Center, Orange Park, FL

²Sampson Regional Medical Center, Clinton, NC

³Nova Southeastern University College of Osteopathic Medicine, Davie, FL

⁴Park Avenue Dermatology, Orange Park, FL

SKIN

immunofluorescence staining was positive for linear/granular IgG deposition throughout the epithelial cell surfaces. Linear/granular deposits of C3 were also noted in the lower two-thirds of the epithelial strata (Figures 3, Figure 4). No immunoreactants were noted at the basement membrane zone and no IgA, IgM, C5b-9 or fibrinogen deposits were seen. These immunofindings, coupled with the histological analysis, strongly supported the diagnosis of pemphigus vulgaris.

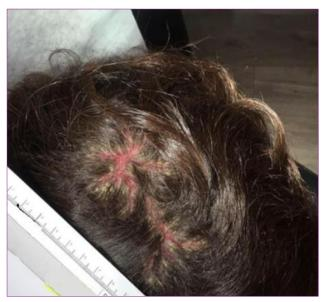

Figure 1. Initial presentation—beefy, red, macerated plaque on the vertex scalp.

The patient was treated with mycophenolate mofetil 500mg twice daily, prednisone 20mg twice daily, doxycycline 100mg twice daily, and fluocinolone oil. One-month follow-up revealed significant improvement of the scalp lesion. The patient was maintained on mycophenolate mofetil 500mg twice daily with topical fluocinonide oil and prednisone was tapered off. At six-month follow-up she had nearly complete resolution. Serum indirect immunofluorescence was assessed after nine months of treatment and was nonreactive on monkey esophagus, salt-split skin, and murine bladder correlating with successful disease remission and clinical clearance.

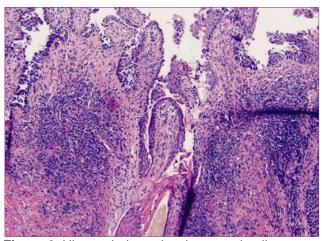

Figure 2. Histopathology showing suprabasilar acantholysis and characteristic "tombstoning" of basilar keratinocytes (H&E, 10x).

DISCUSSION

PV is an autoimmune bullous disease that can affect both the skin and mucous membranes. Autoantibodies to desmoglein antigens (Dsg) represent the pathogenic factor in pemphigus. Mucosal dominant PV has predominantly anti-Dsg3 autoantibodies, while mucocutaneous PV anti-Dsg3 has both and anti-Dsq1 autoantibodies. Cutaneous-type PV (cPV) is an extremely rare variant of PV that presents with cutaneous findings in the absence of any mucosal involvement. Currently, there is limited literature on this mucosal-sparing phenotype with only a handful of documented cases.3,4,5 Rangel reported one case of cutaneous-type PV associated with pregnancy.4 Gheisari et al. recently reported that 30/560 (5.3%) of their studied patients with PV had only cutaneous involvement, suggesting that cPV is much more prevalent than previously thought.5 Furthermore, only two previous accounts of unilesional scalp PV have been reported.^{6,7} Our case is a unique presentation of unilesional cutaneous PV in a young woman.

March 2021 Volume 5 Issue 2

SKIN

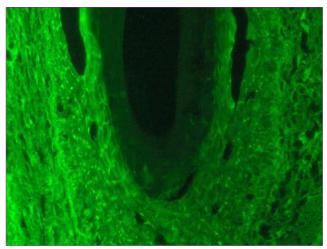

Figure 3. Direct immunofluorescence showing IgG deposition involving follicular epithelium of the scalp. (IgG, 400x)

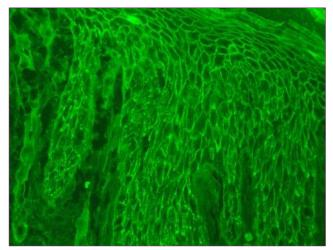

Figure 4. Direct immunofluorescence showing linear/granular deposits of IgG throughout the epidermis of the scalp. (IgG, 400x)

Scalp involvement is seen in 16-60% of patients with PV and is the primary location in 9-15% of patients.8 The high frequency of scalp involvement in PV is likely due to the presence of high levels of desmogleins in hair follicles.8 In cases of suspected pemphigus limited to the scalp, the additional use of trichoscopy can aid in diagnosis.7

Several hypotheses for the pathogenesis of cPV have been proposed in the literature. Yoshida et al. hypothesized cPV to be

caused by a combination of pathogenically weak anti-Dsg3 with potent anti-Dsg1.3 Sar-Pomian et al. suggested that other antigens may be involved as targets in the pathogenesis of PV and that the desmoglein autoantibodies detected may be the result, rather than the cause, of the observed acantholysis.8 Carew et al. reported concomitant pathogenic and non-pathogenic epitopes of Dsg3 in mice.² Further studies are needed to fully understand this complex pathogenesis. In our case, ELISA was not performed in addition to IIF, but could be a consideration in future cases to help potentially understand the pathogenesis of cPV.

CONCLUSION

The clinical significance of this case highlights a rare form of PV without mucosal involvement, a hallmark of PV. important to consider pemphigus vulgaris, even in the absence of mucosal involvement when evaluating isolated scalp lesions.

Abbreviations:

PV - Pemphigus vulgaris PF – Pemphigus foliaceous

GERD - Gastroesophageal reflux disease

Dsg – Desmoglein

DIF - Direct immunofluorescence

Conflict of Interest Disclosures: This research was supported in part by HCA Healthcare or an HCA Healthcare affiliated entity. The views expressed in this publication represent those of the authors and do not necessarily represent the official views of HCA Healthcare or any of its affiliated entities.

Funding: None

Corresponding Author:

Stefanie Altmann, DO Division of Dermatology Orange Park Medical Center 2001 Kingsley Ave Orange Park, FL 32073

Phone: 401-414-6556

March 2021 Volume 5 Issue 2



Email: stefanie.altmann@hcahealthcare.com

References:

- 1. Kridin K. Pemphigus group: overview, epidemiology, mortality, and comorbidities. Immunol Res. 2018;66(2):255-270.
- Carew B, Wagner G. Cutaneous pemphigus vulgaris with absence of desmoglein 1 autoantibodies. An example of the extended desmoglein compensation theory. Australas J Dermatol. 2014;55(4):292-295.
- 3. Yoshida K, Takae Y, Saito H, et al. Cutaneous type pemphigus vulgaris: A rare clinical phenotype of pemphigus. J Am Acad Dermatol. 2005;52(5):839-845.
- 4. Rangel J. Pregnancy-Associated "Cutaneous Type" Pemphigus Vulgaris. Perm J. 2016;20(1):e101–2.
- 5. Gheisari M, Shahidi-Dadrass M, Nasiri S, Dargah SM, Dadkhahfar S, Abdollahimajd F. Cutaneoustype of Pemphigus Vulgaris. J Am Acad Dermatol. 2020;83(3):919-920.
- Oretti G, Giordano D, Di Lella F, Gradoni P, Zendri E, Ferri T. Unilesional pemphigus vulgaris of the scalp after cochlear implantation. Am J Otolaryngol. 2011 Jan-Feb;32(1):80-1.
- 7. Ferrara G, Massone C, Zalaudek I, Argenziano G. Unilesional pemphigus vulgaris of the scalp. Dermatol Online J. 2009 Oct 15;15(10):9.
- 8. Sar-Pomian M, Rudnicka L, Olszewska M. The Significance of Scalp Involvement in Pemphigus: A Literature Review. Biomed Res Int. 2018;2018:1-8.