# **BRIEF ARTICLE**

# Successful Use of Apremilast in Psoriasiform Dermatitis Refractory to Biologics

Christopher S Yang, BA<sup>1</sup>, Victor Quan, MD<sup>1</sup>, Ahmad Amin, MD<sup>1</sup>

<sup>1</sup>Department of Dermatology, Northwestern University Feinberg School of Medicine, Chicago, IL

# **ABSTRACT**

Psoriasis is a common immune-mediated disease that can affect the skin, nails, and joints. Management is usually comprised of topical therapy and/or systemic therapy, either biologic or nonbiologic. This case shows a psoriasiform dermatitis with primary response failure to several systemic biologic and nonbiologic therapies for atopic dermatitis (methotrexate, dupilumab) and psoriasis (cyclosporine, adalimumab, ustekinumab, guselkumab, ixekizumab). Ultimately, the patient was treated successfully with apremilast. This case suggests that certain cases of psoriasis may improve exclusively with PDE-4 inhibition. Conversely, this could also suggest existence of a separate entity of psoriasiform dermatitis that is primarily mediated by PDE-4. We encourage a trial of apremilast in patients presenting with disease mimicking psoriasis who fail multiple therapies.

# INTRODUCTION

Psoriasis is a common immune-mediated disease that can affect the skin, nails, and joints, seen in approximately 2% of the population. The most common form of the chronic disease is plaque psoriasis (psoriasis vulgaris), which presents as sharply demarcated erythematous plaques with silvery scales. Histologic hallmarks include epidermal acanthosis, parakeratosis, and inflammatory infiltrate. 1 Management is usually comprised of topical therapy and/or therapy, systemic either biologic nonbiologic. Biologic therapies for psoriasis include TNF-alpha inhibitors, as well as interleukin (IL)-12/-23, IL-23, and IL-17 inhibitors.<sup>2</sup> Nonbiologic systemic therapies include methotrexate, cyclosporine, acitretin, and phosphodiesterase-4 inhibitors.3

# **CASE REPORT**

We present the case of a 34-year-old female with a history of exercise-induced asthma and a 16-year history of psoriasiform dermatitis without joint involvement. At age 18, she presented with erythematous pruritic plaques with silvery scale symmetrically on the dorsal feet, and a clinical diagnosis of moderate to severe psoriasis was made. She noted worsening with psychological stress. The patient has a family history of psoriasis in her mother grandfather, both well-controlled with topical therapy alone. She was initially treated with clobetasol, cyclosporine, and methotrexate with little improvement. She was then treated with efalizumab, which led to nearly complete resolution of her condition until the drug was taken off the market in 2009.4 After discontinuing efalizumab, she developed new psoriasiform plaques on the feet, hands

November 2021 Volume 5 Issue 6

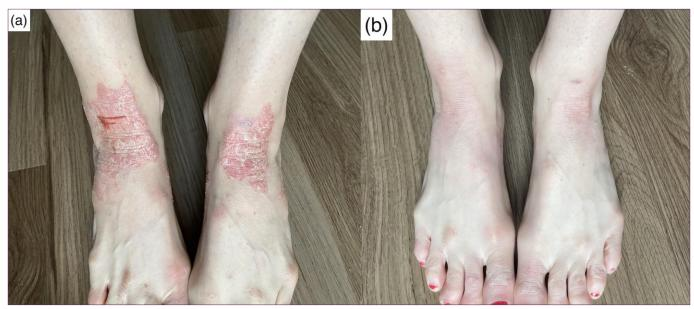

**Figure 1**. A) On the bilateral dorsal feet there are large pink erythematous plaques with abundant silvery scale **B)** After 8 weeks on apremilast, the patient has almost complete resolution with only faintly pink patches.

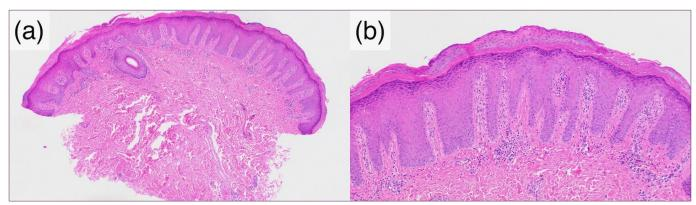

**Figure 2. A)** (4X H&E) Regular acanthosis with thinning of the suprapapillary plates and confluent parakeratosis with a mild perivascular infiltrate and minimal spongiosis consistent with a psoriasiform dermatitis **B)** (10X H&E) There is confluent parakeratosis with few foci of neutrophilic microabscesses in the stratum corneum with focal areas of hypogranulosis. Ectatic superficial vessels in the papillary dermis are seen. No eosinophils are noted.

and fingers, elbows, forearms, shins, and upper back, affecting approximately 10% of her total body surface area (BSA) (Figure 1). She was placed on Humira 40mg every other week without improvement.

Over the next 4 years, various biologic drugs typically used for psoriasis were trialed, including ustekinumab, guselkumab, and ixekizumab. She had intermittent periods of

mild improvement but no meaningful response to any medications. Given her lack of response to multiple drugs normally effective in psoriasis and considering her history of asthma, an alternate diagnosis of atopic dermatitis was considered. She was placed on dupilumab for 2 months but still did not show any improvement.

A punch biopsy from the dorsal ankle was November 2021 Volume 5 Issue 6

**SKIN** 

performed in November of 2020 showed confluent parakeratosis with focal neutrophils in the stratum corneum, regular acanthosis with focal loss of the granular layer, and a lymphohistiocytic perivascular infiltrate, most consistent with psoriasiform dermatitis (Figure 2). There was no T-cell clonality. In January of 2021, the patient started apremilast 60mg per day. Within 4 weeks, she noted significant improvement in the thickness and redness of her plagues. She also reported drastic improvement in pruritis and overall appearance, which she had never experienced with any previous medications. After 8 weeks she had near complete clearance (Figure 1).

# DISCUSSION

Apremilast has been demonstrated to be an effective treatment for both psoriasis<sup>5</sup> and atopic dermatitis.6 We report a case of a psoriasiform dermatitis refractory to several systemic therapies for atopic dermatitis (methotrexate and dupilumab) and several systemic and biologic therapies for psoriasis (cyclosporine, adalimumab, ustekinumab, auselkumab. and ixekizumab). which ultimately cleared with apremilast. Of note, the patient reported clearance on efalizumab but had to stop therapy when it was discontinued from the market.

While apremilast has shown to be effective in patients with moderate-to-severe psoriasis who have received prior systemic therapy (conventional and/or biologic), <sup>7,8</sup> it is still highly unusual for psoriasis to show primary response failure to this extensive degree of topical and biologic therapies.

#### CONCLUSION

Given our patient's rapid and profound response to apremilast, we believe that this suggests that certain cases case psoriasis may improve exclusively with PDE-4 inhibition. Conversely, this could also suggest existence of a separate entity of psoriasiform dermatitis that is primarily PDE-4. mediated bν We therefore encourage a trial of apremilast in patients presenting with disease mimicking psoriasis who fail multiple therapies.

Conflict of Interest Disclosures: None

Funding: None

# **Corresponding Author:**

Christopher S. Yang, BA Department of Dermatology Northwestern University Feinberg School of Medicine 676 N. St Clair St., Suite 1600

Chicago, IL 60611 Phone: 312-695-8106 Fax: 312-695-0007

Email: christopher.yang@northwestern.edu

#### References:

- 1. Boehncke WH, Schon MP. Psoriasis. *Lancet.* 2015;386(9997):983-994.
- Armstrong AW, Read C. Pathophysiology, Clinical Presentation, and Treatment of Psoriasis: A Review. *JAMA*. 2020;323(19):1945-1960.
- 3. Kim WB, Jerome D, Yeung J. Diagnosis and management of psoriasis. *Can Fam Physician*. 2017;63(4):278-285.
- 4. Talamonti M, Spallone G, Di Stefani A, Costanzo A, Chimenti S. Efalizumab. *Expert Opin Drug Saf.* 2011;10(2):239-251.
- 5. Keating GM. Apremilast: A Review in Psoriasis and Psoriatic Arthritis. *Drugs*. 2017;77(4):459-472.
- 6. Simpson EL, Imafuku S, Poulin Y, et al. A Phase 2 Randomized Trial of Apremilast in Patients with Atopic Dermatitis. *J Invest Dermatol.* 2019;139(5):1063-1072.
- 7. Paul C, Cather J, Gooderham M, et al. Efficacy and safety of apremilast, an oral phosphodiesterase 4 inhibitor, in patients with moderate-to-severe plaque psoriasis over 52 weeks: a phase III, randomized

November 2021 Volume 5 Issue 6



- controlled trial (ESTEEM 2). *Br J Dermatol.* 2015;173(6):1387-1399.
- 8. Papp K, Reich K, Leonardi CL, et al. Apremilast, an oral phosphodiesterase 4 (PDE4) inhibitor, in patients with moderate to severe plaque psoriasis: Results of a phase III, randomized, controlled trial (Efficacy and Safety Trial Evaluating the Effects of Apremilast in Psoriasis [ESTEEM] 1). *J Am Acad Dermatol.* 2015;73(1):37-49.