# Topical Tirbanibulin Eradication of Periungual Squamous Cell Carcinoma

Angela Yen Moore,<sup>1,2</sup> Stephen Moore,<sup>1,3,4</sup> Qin He,<sup>3</sup> Peter Rady,<sup>3</sup> Ayman Grada,<sup>5</sup> Stephen Tyring<sup>3</sup>

<sup>1</sup>Arlington Research Center, Arlington, TX, USA; <sup>2</sup>Baylor University Medical School, Houston, TX, USA; <sup>3</sup>Department of Dermatology, The University of Texas McGovern Medical School, Houston, TX, USA; <sup>3</sup>Department of Dermatology, The University of Texas McGovern Medical School, Houston, TX, USA; <sup>4</sup> Rice University, Houston, TX, USA; <sup>5</sup>Grada Dermatology, The University of Texas McGovern Medical School, Houston, TX, USA; <sup>4</sup> Rice University, Houston, TX, USA; <sup>5</sup>Grada Dermatology, The University of Texas McGovern Medical School, Houston, TX, USA; <sup>6</sup>Department of Dermatology, The University of Texas McGovern Medical School, Houston, TX, USA; <sup>8</sup>Department of Dermatology, The University of Texas McGovern Medical School, Houston, TX, USA; <sup>9</sup>Department of Dermatology, The University of Texas McGovern Medical School, Houston, TX, USA; <sup>9</sup>Department of Dermatology, The University of Texas McGovern Medical School, Houston, TX, USA; <sup>9</sup>Department of Dermatology, The University of Texas McGovern Medical School, Houston, TX, USA; <sup>9</sup>Department of Dermatology, The University of Texas McGovern Medical School, Houston, TX, USA; <sup>9</sup>Department of Dermatology, The University of Texas McGovern Medical School, Houston, TX, USA; <sup>9</sup>Department of Dermatology, The University of Texas McGovern Medical School, Houston, TX, USA; <sup>9</sup>Department of Dermatology, TX, USA; <sup>9</sup>Department

### INTRODUCTION

- Actinic keratosis (AK) are precancerous lesions that if left untreated may lead to invasive squamous cell carcinoma (SCC) 1 (Fernandez)
- Tirbanibulin (KX2-391, KX01) is a synthetic, highly selective, novel inhibitor of tubulin polymerization and Src kinase signaling developed as a first-in-class topical formulation for the treatment for AK<sup>2</sup> (Smolinksi)
- Previous Phase I and II studies demonstrated that tirbanibulin ointment 1% was active against AK lesions on the forearm and face or scalp, respectively. Local skin reactions (LSRs) were mostly transient and mild-to-moderate in severity, and tirbanibulin was well tolerated <sup>3</sup> (DuBois phase I and phase II)
- Tirbanibulin ointment 1% once-daily for 5 days resulted in higher overall complete AK clearance rates at Day 57 than vehicle in two Phase III studies (KX01-AK-003: 44% vs 5%; KX01-AK-04: 54% vs 13%, respectively; p<0.0001) 4 (Blauvelt)

# Figure 1a: Firm verrucous plaque at distal

periungual tip of the left 4th digit before treatment with tirbanibulin 1% ointment

Figure 1b: Complete resolution of squamous cell carcinoma after 5 days of topical tirbanibulin 1% ointment

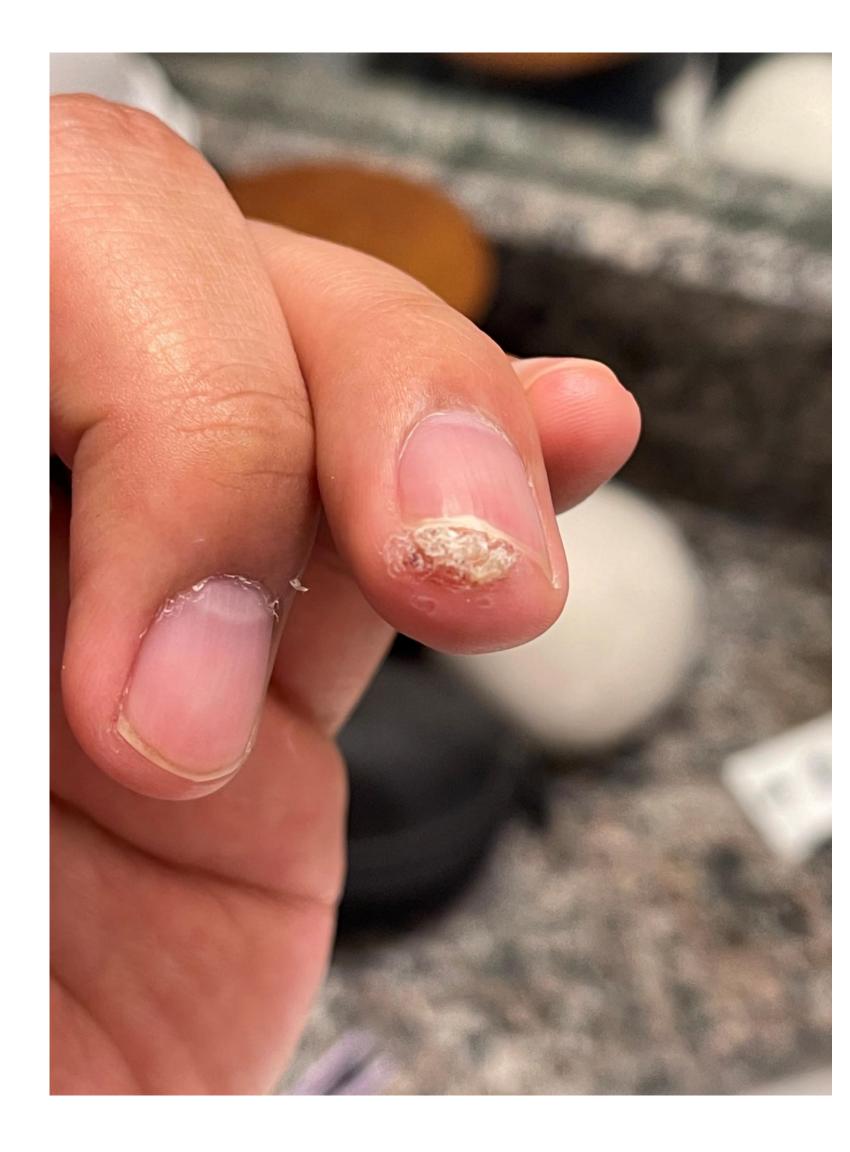

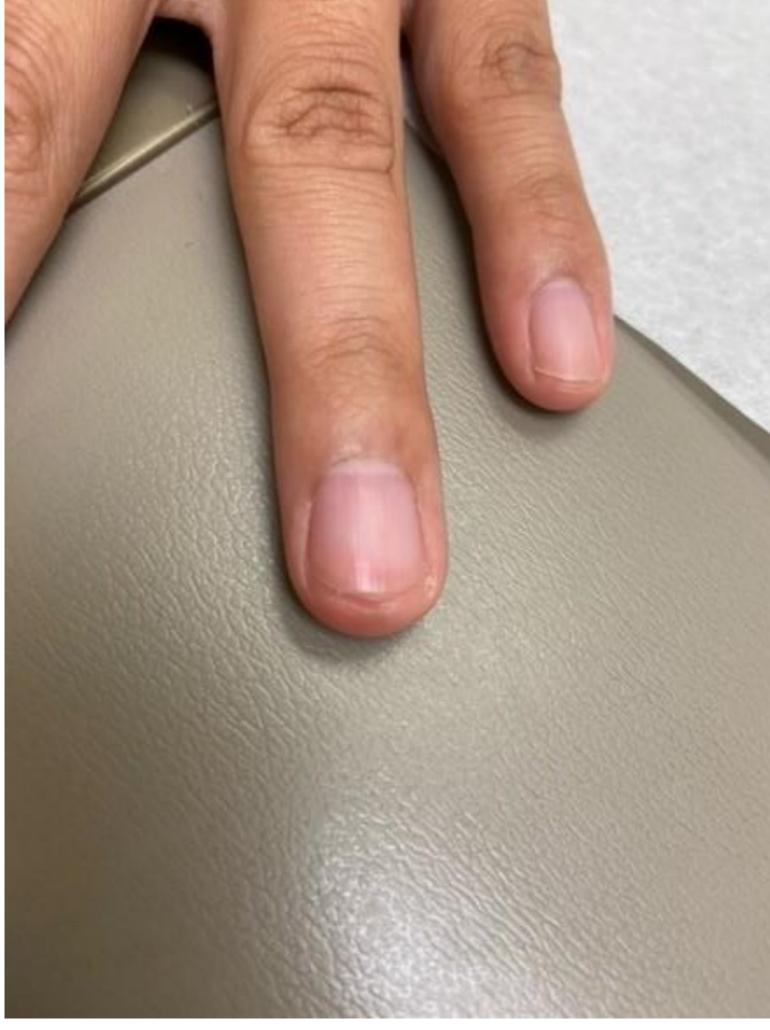

CASE REPORT

Figure 1a

Figure 1b

#### RESULTS

Human papillomavirus type 57 complete DNA

Seguence ID: X55965.1 Length: 7861 Number of Matches: 1

Range 1: 6732 to 6864

Score		Expect	Identities	Gaps	Strand	Frame
213 bits(115)		3e-51()	127/133(95%)	0/133(0%)	Plus/Plus	
Query	1	ĄCTGTGGTAGATAG	CTACGCGCAGCACAAA	TGTCTCTTTGTGTGC	CACTGTAACCACAG	AA 60
Sbjct	6732	ACAGTGGTGGACAG	CCACGCGCAGCACAAA	tgtctcttttgtgtc	CACTGTAACCACAG	AA 6791
Query	61	ACTAATTATAAAGO	CCTCCAATTATAAGGA	ATACCTTAGGCATAT	GGAGGAATATGATT	TA 120
Sbjct	6792	ACTAATTATAAAG	CTCCAATTATAAGGA	ATACCTTAGGCATAT	GGAGGAATATGATT	†G 6851
Query	121	CAGTTTATTTTC	133			
Sbjct	6852	CAGTTTATTTTC                CAGTTCATTTTTC	6864			

Figure 2: NCBI-BLAST alignment of sequencing data obtained from the HPV-PCR product The sequence data obtained from patient's sample (query) showed 95% identities to the prototype HPV 57 DNA deposited into the NCBI GeneBank (sbjct).

# 29-year-old non-smoking male had a biopsyconfirmed squamous cell carcinoma in situ at the distal periungual tip of the left fourth

Previous treatment with imiquimod and monthly liquid nitrogen for 6 months had failed.

fingernail <sup>5</sup>

Tirbanibulin 1% ointment was applied for 5 days with complete resolution on the fifth day without reported erythema, edema, or irritation

#### METHODS

HPV typing by nested PCR was performed on paraffin-embedded block

#### RESULTS

HPV 57 was detected (Figure 2),

#### DISCUSSION

- Although HPV 57 is most commonly associated with common warts, HPV 57 has also been reported with oral papillomas, esophageal SCC, and cutaneous SCC.
- Even though it is FDA-approved in the U.S. for treatment of actinic keratosis, tirbanibulin ointment may have efficacy on SCC or directly on HPV-driven carcinogenesis.

## CONCLUSION

Further research on the mechanism of tirbanibulin effect on HPV as well as SCC are required to confirm these findings.

#### REFERENCES

- Fernandez Figueras MT. From actinic keratosis to squamous cell carcinoma: pathophysiology revisited. J Eur Acad Dermatol Venereol. 2017;31 Suppl 2:5-7. doi:10.1111/jdv.14151
- Smolinski MP, Bu Y, Clements J, et al. Discovery of Novel Dual Mechanism of Action Src Signaling and Tubulin Polymerization Inhibitors (KX2-391 and KX2-361). *J Med Chem*. 2018;61(11):4704-4719. doi:10.1021/acs.jmedchem.8b00164
- Smolinski MP, Bu Y, Clements J, et al. Discovery of Novel Dual Mechanism of Action Src Signaling and Tubulin Polymerization Inhibitors (KX2-391 and KX2-361). *J Med Chem*. 2018;61(11):4704-4719. doi:10.1021/acs.jmedchem.8b00164
- Blauvelt A, Kempers S, Forman S, Lain E, Bruce S. Tirbanibulin Ointment 1%, a Novel Inhibitor of Tubulin Polymerization and Src Kinase Signaling, for the Treatment of Actinic Keratosis (AK): Results from Two Pivotal Phase III Studies. J of Skin. 2020;4(5):s63-s63. doi:10.25251/skin.4.supp.62
- Moore AY, Moore S. Topical tirbanibulin eradication of periungual squamous cell carcinoma. JAAD Case Reports. 2021;14:101-103. doi:10.1016/j.jdcr.2021.06.013