# **BRIEF ARTICLE**

### **Eosinophilic Annular Erythema of Childhood: A Rare Case**

Mariana Perez, MD<sup>1</sup>, Benjamin M. Witkoff, DO<sup>2</sup>, Moises Lutwak, MD<sup>3</sup>, Michael L. Cohn, MD<sup>5</sup>, Eduardo Weiss, MD<sup>1-5</sup>

### **ABSTRACT**

Eosinophilic annular erythema (EAE) of childhood is a rare and recurrent skin condition, with only a few cases described in the literature. The etiology of EAE in children remains unclear. Clinical presentation shows a persistent, non-pruritic, urticarial annular lesions that enlarge in a centrifugal pattern. Biopsy is required for diagnosis which characteristically shows a perivascular eosinophilic infiltrate concentrated in the dermis. Although there is considerable overlap between EAE and Annular Erythema of Infancy (AEI), some proposed differences include age of onset, duration of lesions, presence of mucin deposition of histopathology, and time to resolution. This case report describes a rare case of EAE of childhood in a newborn with associated neonatal eosinophilic pustulosis and laboratory abnormalities.

#### INTRODUCTION

Eosinophilic annular erythema (EAE) of childhood is a rare and recurrent skin condition, with few cases described in the literature. The trunk and proximal extremities are mostly commonly affected. 1-3 EAE of childhood is characterized by non-pruritic, appearance of persistent, urticarial annular lesions that enlarge in a centrifugal pattern. 1,2,4,5 Histopathology is often required for diagnosis, with lesions exhibiting perivascular eosinophilic infiltrate concentrated in the dermis. 1-3 This case report describes a rare case of EAE of childhood in a newborn with associated neonatal eosinophilic pustulosis and laboratory abnormalities.

#### **CASE REPORT**

The patient is a three-week-old male who was seen in the hospital for a generalized eruption distributed on the trunk and extremities, which developed four days following birth. The lesions were initially described as bright red targetoid plagues. After a few days, the lesions improved for a short period before recurring. Due to worsening of the rash along with concomitant diarrhea with streaks of blood and concerns for dehydration, the patient admitted for further work-up and supportive care. Upon dermatologic exam, generalized patient had erythematous plagues with elevated borders and without scaling (Figure 1-2). The mother stated the lesions come and go and change

<sup>&</sup>lt;sup>1</sup>Florida International University, Miami, FL

<sup>&</sup>lt;sup>2</sup>Larkin Community Hospital Palm Springs Campus Dermatology Resident Program, Miami, FL

<sup>&</sup>lt;sup>3</sup>Larkin Community Hospital South Miami Campus Dermatology Resident Program, Miami, FL

<sup>&</sup>lt;sup>4</sup>Hollywood Dermatology & Cosmetic Specialists, Hollywood, FL

<sup>&</sup>lt;sup>5</sup>Department of Pathology, Memorial Healthcare System, Miami FL

in shape and distribution. In addition to the lesions on the trunk and extremities, multiple pustules over an eczematous base appeared on the bilateral cheeks and forehead. No lesions were noted on volar or mucosal surfaces. Per the mother, the patient did not appear irritable.

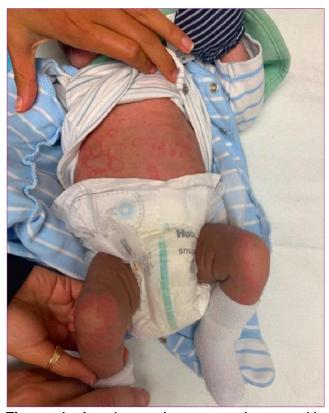

**Figure 1.** Annular erythematous plaques with elevated borders on the abdomen.

The pregnancy was full term without history of autoimmune disease. The patient's vitals remained stable throughout the hospital course. Laboratory work-up showed consistent hypereosinophilia, peaking at μl and 7.560 (36%) elevated Ε immunoglobulin (IgE). Subsequent allergic. immunologic, hematologic, gastrointestinal, and cardiac work-up was unremarkable.

The clinical differential for the lesions on the trunk and extremities included eosinophilic dermatosis, EAE of childhood, annular

erythema of infancy (AEI), neonatal eosinophilic pustulosis, erythema annularis centrifugum (EAC), and neonatal lupus. A 3-0 punch biopsy was performed on the right lower extremity. Histology showed mild without parakeratosis spongiosis and eosinophils interstitially and perivascularly in the dermis (Figure 3a-c). PAS stain was negative for fungi. There was no evidence of vasculitis or other significant inflammatory histological infiltrate. The differential included hypersensitivity reaction and allergic reaction.

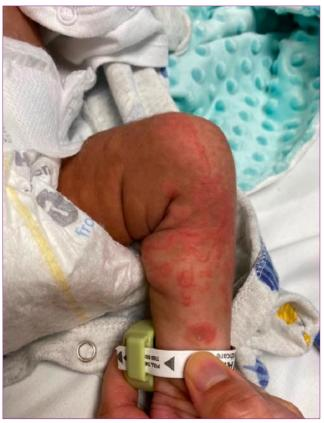

**Figure 2.** Annular erythematous plaques with elevated borders on the left lower extremity.

Based on clinical presentation and histologic description, the patient was diagnosed with EAE of childhood in addition to the clinical diagnosis of neonatal eosinophilic pustulosis. He was started on triamcinolone 0.1% cream twice daily for lesions on the trunk and extremities and topical

clindamycin 1% twice daily to pustular lesions on the face. At one-week outpatient follow-up, lesions on both the face and body had improved. Treatment was transitioned to hydrocortisone 2.5% cream twice daily to new lesions on the body.

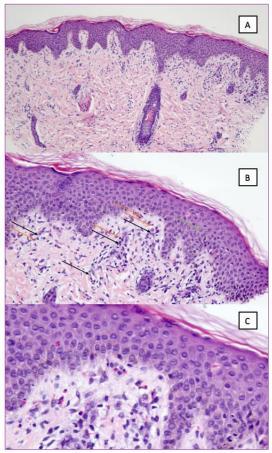

**Figure 3**. Punch biopsy of the right lower extremity (**3a** view at 100x, **3b** view at 200x, **3c** view at 400x). Mild spongiosis without parakeratosis is present. No interface dermatitis is identified. 3b highlight dermal interstitial and perivascular eosinophils (orange arrow) with some lymphohistiocytic infiltrate as well (black arrow).

### DISCUSSION

EAE of childhood is an extremely rare condition. There is considerable overlap between EAE of childhood and AEI, with

some reports using the term interchangeably in children younger than one year as well as others describing EAE as a variant of AEI.<sup>1,2,5</sup> Some proposed differences include age of onset, duration of lesions, presence of mucin deposition on histopathology, and time to resolution (**Table 1**).<sup>1,4–6</sup> Although there are features of AEI in our patient clinically, histopathology favored EAE. The biopsy demonstrated a predominant eosinophilic perivascular infiltrate, typical of EAE, vs. the perivascular interstitial lymphohistiocytic infiltrate with some eosinophils seen in AEI. Furthermore, while early documented cases of AEI were not typically associated with laboratory abnormalities, some cases of EAE have been found to be associated with peripheral eosinophilia, as in our patient.3,7

EAE has also been described as an annular variant of Well's Syndrome (WS), or eosinophilic cellulitis. WS, however, is thought to be histopathologically characterized by a diffuse inflammatory infiltrate rather than perivascular inflammatory infiltrate, eosinophilic degranulation, the presence of flame figures (deposits of major basic protein and degenerated collagen) with surrounding granulomatous reaction, and vasculitis. 1,2,4,5 Additionally, resolution of WS lesions is associated with hyperpigmentation and/or residual atrophy, which is not typical for EAE.<sup>1</sup> Neonatal lupus may also be included in the differential diagnosis, as it can present with subacute cutaneous lupus erythematosus-like annular erythematous plagues.8 However, these lesions are located in sun exposed areas (i.e. the face), have fine scaling, and are often associated with systemic findings such as congenital heart block, hepatobiliary involvement, and cytopenias. Additionally, histopathology would show vacuolar interface changes, which were not seen on biopsy in our

patient. Finally, EAC is another migratory annular erythema that can rarely occur in newborns, but prominent eosinophils are not noted on biopsy.<sup>4–6</sup>

The etiology of EAE is unclear. It has been previously suggested that EAE may be due to a hypersensitivity reaction, though no antigen has been identified. In children, EAE has been diagnosed in association with asthma, though often no evidence for underlying disease is found.<sup>1</sup> In early documented cases of AEI, associated intestinal candida colonization and oral candidiasis was also reported.<sup>7,9</sup>

Laboratory abnormalities can occur, though are not required for diagnosis. Peripheral eosinophilia has been reported in some cases:3 however, elevated IgE levels previously have not been reported. Interestingly. patients with neonatal eosinophilic pustolosis frequently present peripheral eosinophilia. 10 Further, infants with hyperimmunoglobulin E (hyper-IgE) syndrome can present with a crusting pustular eruption on the face and scalp similar to that of neonatal eosinophilic pustulosis, which would be associated with persistent elevated IgE levels and eosinophilia.11 However, our patient lacked

**Table 1.** Comparison of eosinophilic annular erythema (EAE), annular erythema of infancy (AEI), Well's Syndrome (WS), and erythema annularis centrifugum (EAC)

| Disease                 | EAE  | AEI  | ws   | EAC   |
|-------------------------|--|--|--|---|
| Entity Clinical Picture | -Persistent,<br>urticarial annular<br>lesions -Enlarge<br>centrifugally<br>pattern<br>-Predominantly<br>on trunk and<br>extremities<br>-Asymptomatic | -Slowly expanding annular urticarial plaques -Lesions can be on face, trunk, extremities -Asymptomatic | -Recurrent erythematous, indurated plaques resembling cellulitis -Painful or pruritic -MC on extremities -Malaise, +/- fever | -Firm pink<br>papule that<br>progresses to<br>erythematous<br>annular plaques<br>-Migrate<br>centrifugally<br>rapidly<br>-Trailing scale in<br>superficial<br>lesions vs<br>indurated border<br>in deep lesions |
| Age of Onset            | Any age  | <1 year of age   | Any age  | Any age with<br>peak in 5 <sup>th</sup><br>decade   |
| Duration                | -Lesions last<br>weeks to<br>months,<br>recurrence can<br>occur  | -Lesions last a<br>few days with<br>new lesions for a<br>several months                                | - Lesions last<br>1-2 months   | -Lesions last<br>days to months   |
| Laboratory<br>Findings  | -Eosinophilia  | -Normal  | -Eosinophilia  | -Malignancy<br>Screening Tests  |
| Histopathology<br>Keys  | -Perivascular<br>lymphohistiocytic<br>and eosinophilic<br>infiltrate in the<br>dermis<br>-Mucin often<br>present                                     | -Perivascular<br>lymphohistiocytic<br>infiltrate with<br>scarcer<br>eosinophils                        | - Diffuse<br>eosinophilic<br>and histiocytic<br>infiltrate in<br>interstitial<br>dermis<br>- Flame<br>figures                | -Superficial and<br>deep<br>perivascular<br>lymphohistiocytic<br>infiltrate or "coat-<br>sleeve infiltrate"   |

other findings of hyper-IgE syndrome, such as coarse facial features, recurrent skin and sinopulmonary infections, severe eczema, and mucocutaneous candidiasis.

EAE may resolve spontaneously, be treated in the case of persistent lesions, or be recalcitrant to several therapies.<sup>2</sup> Due to its rarity, there are no established treatment recommendations, and previous treatments are based on the limited case reports with varying levels of success. Previous reports have attempted topical and/or systemic steroids, hydroxychloroquine, chloroquine, indomethacin, cyclosporine, dapsone, tofacitinib. dupilumab. UVB.1-4 and Recurrence has been noted in several reports. In our patient, topical mid-potency steroids appeared to resolve the lesions.

To our knowledge, this is the earliest reported case of EAE in a newborn and among few cases of EAE reported in the pediatric population. Our case is significant for its association with neonatal eosinophilic pustulosis, peripheral eosinophilia, and elevated IgE. Overall, this report provides new information to the limited knowledge surrounding this rare condition.

Conflict of Interest Disclosures: None

Funding: None

#### **Corresponding Author:**

Edwardo Weiss, MD Hollywood Dermatology & Cosmetic Specialists 3850 Hollywood Blvd Suite 403 Hollywood, FL 33021

Phone: (954) 961-1200 Fax: 954.963.0378

Email: eweiss1401@gmail.com

#### References:

 Sempau L, Larralde M, Luna PC, Casas J, Staiger H. Eosinophilic annular erythema. Dermatology Online Journal. 2012;18(3). doi:10.5070/D33ZS95220

- Thomas L, Fatah S, Nagarajan S, Natarajan S. Eosinophilic annular erythema: successful response to ultraviolet B therapy. *Clinical and Experimental Dermatology*. 2015;40(8):883-886. doi:https://doi.org/10.1111/ced.12668
- 3. Gordon SC, Robinson SN, Abudu M, et al. Eosinophilic annular erythema treated with dupilumab. *Pediatric Dermatology*. 2018;35(4):e255-e256. doi:https://doi.org/10.1111/pde.13533
- 4. Rajput CD, Nikam BP, Hatkar NK.
  Eosinophilic annular erythema in childhood: A distinct entity. *Indian Journal of Paediatric Dermatology*. 2021;22(3):250-253. doi:10.4103/ijpd.IJPD\_98\_20
- 5. Toledo-Alberola F, Betlloch-Mas I. Annular Erythema of Infancy. *Actas Dermo-Sifiliográficas (English Edition)*. 2010;101(6):473-484. doi:10.1016/S1578-2190(10)70832-5
- 6. Palit A, Inamadar AC. Annular, erythematous skin lesions in a neonate. *Indian Dermatol Online J.* 2012;3(1):45-47. doi:10.4103/2229-5178.93504
- Hebert AA, Esterly NB. Annular erythema of infancy. *J Am Acad Dermatol*.
   1986;14(2):339-343. doi:10.1016/S0190-9622(86)70039-X
- 8. Derdulska JM, Rudnicka L, Szykut-Badaczewska A, et al. Neonatal lupus erythematosus practical guidelines. *Journal of Perinatal Medicine*. 2021;49(5):529-538. doi:doi:10.1515/jpm-2020-0543
- Stachowitz S, Abeck D, Schmidt T, Ring J. Persistent annular erythema of infancy associated with intestinal Candida colonization. *Clinical and Experimental Dermatology*. 2000;25(5):404-405. doi:https://doi.org/10.1046/j.1365-2230.2000.00675.x
- Hernández-Martín Á, Nuño-González A, Colmenero I, Torrelo A. Eosinophilic pustular folliculitis of infancy: A series of 15 cases and review of the literature. J Am Acad Dermatol. 2013;68(1):150-155. doi:10.1016/j.jaad.2012.05.025
- 11. Ladrigan MK, LeBoit PE, Frieden IJ. Neonatal Eosinophilic Pustulosis in a 2-Month Old. Pediatric Dermatology. 2008;25(1):52-55. doi:https://doi.org/10.1111/j.1525-1470.2007.00582.x