BRIEF ARTICLE

Case of Generalized Granuloma Annulare Treated with Low Dose Naltrexone + PUVA

Taylor E. Gladys, MD, MBA¹, Taehan Kim, MD, PhD², Colleen J. Beatty, MD², Sonal Choudhary, MD²

ABSTRACT

Granuloma annulare (GA) is a common, noninfectious granulomatous skin condition that usually presents in its localized form, characterized by flesh-colored to erythematous papules coalescing into annular plagues without scale, commonly on the dorsal hands. Lesions can be pruritic and often resolve without treatment in two years. However, the generalized form of GA has a lower incidence and presents with similar morphology, but with >10 lesions in a widespread distribution. Generalized GA is known to be more symptomatic, longer lasting, and recalcitrant to treatment. The diagnosis is made based on clinicopathological correlation with palisading granulomas around degenerated collagen in the dermis, mucin, and infiltrative lymphocytes and histiocytes. Treatment remains challenging as evidence is limited to case reports, case series, and a few retrospective studies. Here we present the case of a 59-yearold Caucasian female with pruritic rash that began on her abdomen and spread to her extremities over two months. Biopsy revealed superficial histiocytic infiltrates palisading around eosinophilic areas of altered collagen, multiple multinucleate giant cells with elastophagocytosis and lymphohistiocytic perivascular infiltrates, and mucin in the dermis on colloidal iron staining. Overall, this was consistent with generalized GA. The patient was started on a combination of low dose naltrexone (LDN) and psoralen and ultraviolet A (PUVA) therapy. At a five-month follow up visit, she demonstrated near complete resolution of symptoms without any serious adverse effects.

INTRODUCTION

Granuloma annulare (GA) is a common, noninfectious granulomatous skin condition presenting more frequently in women.^{1.2} Although the etiology is unclear, histologic features suggest it may be related to a delayed hypersensitivity reaction. GA typically presents in its localized form. characterized flesh-colored by to erythematous papules coalescing into

annular plaques without scale. commonly on the dorsal hands. 1-3 Lesions can be pruritic and often resolve without treatment in two years. 1-3 Generalized GA presents with similar morphology, but with >10 lesions or in a widespread distribution affecting the head, neck, trunk, and limbs. 1-3 Representing about 8-15% cases, it is known to be more symptomatic, longer-lasting, and recalcitrant to treatment. 1-3 The diagnosis is clinicopathological made based on correlation with palisading

¹ University Hospitals Cleveland Medical Center Department of Dermatology, Cleveland, OH

² University of Pittsburgh Medical Center Department of Dermatology, Pittsburgh, PA

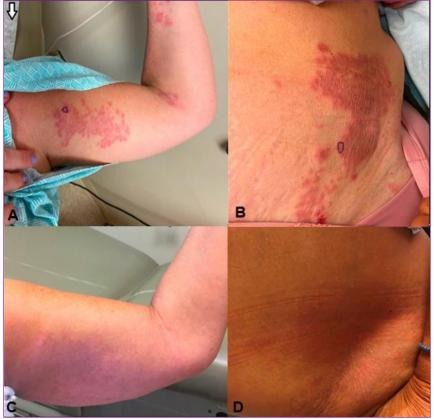

Figure 1. Generalized granuloma annulare presenting as erythematous papules coalescing on medial aspect of left arm (**A**) and left abdomen (**B**). Granuloma annulare status post five months of treatment of LDN + PUVA showing light pink patches on the medial aspect of the left arm (**C**) and left abdomen (**D**).

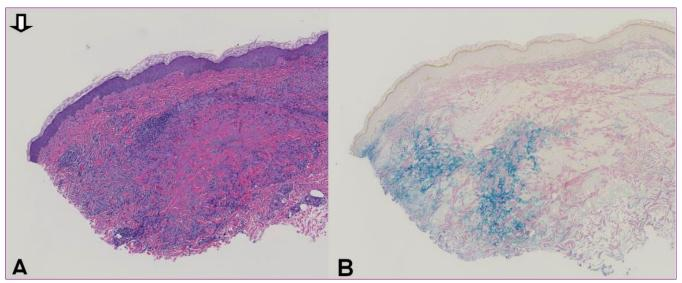

Figure 2. Biopsy of granuloma annulare (**A**) demonstrating superficial histiocytic infiltrates with palisading surrounding eosinophilic areas of altered collagen (hematoxylin-eosin stain; original magnification: X4) and (**B**) colloidal iron stain revealing mucin in the dermis.

SKIN

granulomas around degenerated collagen in the dermis. mucin, and infiltrative lymphocytes and histiocytes. 1,2 Suggested controversial disease associations dyslipidemia, include diabetes mellitus. malignancy, thyroid disease and infections including human immunodeficiency, hepatitis B, and hepatitis C viruses. 1,2

Treatment remains challenging as evidence is limited to case reports, case series, and a few retrospective studies.¹⁻³ Several treatments have been proposed, including topical or intralesional steroids, cryosurgery, photodynamic therapy, narrowband UVB light therapy, and fumaric acid (not available in the US), but none have been proven to be consistently effective.^{1,2}

CASE REPORT

A 59-year-old Caucasian female presented with a pruritic rash that began on her left lower abdomen and spread to her extremities over two months. Physical exam revealed erythematous papules numerous plaques, coalescing into annular distributions over the trunk and arms without scale (Figure 1A-B). A biopsy demonstrated superficial histiocytic infiltrates palisading eosinophilic areas of altered collagen, and multiple multinucleate giant cells with elastophagocytosis and lymphohistiocytic perivascular infiltrates (Figure 2A). A colloidal iron stain showed mucin in the dermis (Figure 2B). Overall, this was most consistent with generalized GA.

Treatment was started with topical clobetasol 0.05% with a plan to start hydroxychloroquine. Unfortunately, the patient was found to have latent tuberculosis and started on a two-month course of rifampin instead. During this time, she

continued to suffer with pruritis and dyspigmentation from topical steroid use.

The patient was then trialed on low dose naltrexone (LDN), 1 mg daily for two weeks, escalated to 2.5 mg daily for two weeks, and then held continuously at 4.5 mg daily. Once on the dose of LDN at 4.5 mg, she began PUVA treatments, twice weekly. At the fivemonth follow-up visit after 16 sessions of PUVA, her GA lesions had radically improved and her associated pruritis had completely resolved (**Figure 1C-D**). Her only side effect was occasional vivid dreams.

DISCUSSION

Naltrexone is a non-selective competitive opioid receptor antagonist used to treat substance use disorders at a 50 mg-100 mg dose.⁴⁻⁶ At this dose, naltrexone completely blocks opioid receptors leading to a proinflammatory response. However, at doses of LDN (1-5 mg), naltrexone causes only a blockade. partial leading to receptor upregulation and release of anti-inflammatory molecules, such as β-endorphin enkephalin.⁵ Secondarily, naltrexone acts as an antagonist at toll-like receptor 4, reducing alial and macrophage inflammatory release of cytokines.4-6

Several cells of the skin express opioid keratinocytes. receptors includina melanocytes, fibroblasts and some adnexal structures.6 There have also been increasing reports of LDN's ability to reduce pruritis in other dermatologic conditions, perhaps due to inhibition of basophilic histamine release.6 Studies have found success in Hailey-Hailey systemic sclerosis, disease. auttate psoriasis, and lichen planopilaris, as well as a host of diseases affecting other body systems.^{5,6} Side effects include vivid dreams, insomnia, headache, and anxiety. To date,

SKIN

however, no serious adverse effects have been reported. 4-6

In addition to LDN, this patient received PUVA therapy. Studies have demonstrated mixed results on the efficacy of PUVA on GA.^{3,7} In a retrospective study, Browne et al determined that PUVA was successful in clearance or at least improvement in 66% of 44 cases of generalized GA.7 Cunningham and colleagues supported this finding with a small cohort of 8 out of 12 patients experiencing total or near total clearance of generalized GA.3 Adverse effects of PUVA include phototoxicity, nail damage, nausea, and reactivation of HSV in the short-term, while long-term treatment has associated with development of lentiqines and keratoses, increased risk of squamous cell carcinoma, and altered immune function.8

CONCLUSION

LDN plus PUVA should be considered an alternative treatment for generalized GA. This case demonstrates that although the mechanism is unclear, the combined therapy led to improvements in cutaneous manifestations and associated pruritis with few side effects. A further investigation in larger cohorts is needed to explore the therapeutic potential of LDN plus PUVA in this treatment-refractory condition.

Conflict of Interest Disclosures: None

Funding: None

Corresponding Author:
Sonal Choudhary, MD
University of Pittsburgh Medical Center
3708 Fifth Avenue
Pittsburgh, PA 15213
Email: choudharys@upmc.edu

References:

- Thornsberry LA, English JC 3rd. Etiology, diagnosis, and therapeutic management of granuloma annulare: an update. Am J Clin Dermatol. 2013 Aug;14(4):279-90. doi: 10.1007/s40257-013-0029-5. PMID: 23696233.
- Nordmann TM, Kim JR, Dummer R, Anzengruber F. A monocentric, retrospective analysis of 61 patients with generalized granuloma annulare. Dermatology. 2020 May; 236(4): 369-74. Doi: 10.1159/000507247. PMID: 32403113.
- Cunningham L, Kirby B, Lally A, Collins P. The efficacy of PUVA and narrowband UVB phototherapy in the management of generalized granuloma annulare. J Dermatolog Treat. 2016 Mar; 27(2): 136-39. Doi: 10.3109/09546634.2015.1087461
- Toljan K, Vrooman B. Low-Dose Naltrexone (LDN) – Review of Therapeutic Utilization. Med Sci (Basel). 2018 Dec; 6(4): 82. Doi: 10.3390/medsci6040082. PMID: 30248938
- 5. Jaros J, Lio P. Low Dose Naltrexone in Dermatology. J Drugs Dermatol. 2019 Mar; 18(3):235-238. PMID: 30909326.
- Ekelem C, Juhasz M, Khera P, Mesinkovska NA. Utility of Naltrexone Treatment for Chronic Inflammatory Dermatologic Conditions. JAMA Dermatol. 2019 Feb; 155(2):229-236. Doi: 10.1001/jamadermatol.2018.4093
- 7. Browne F, Turner D, Goulden V. Psoralen and ultraviolet A in the treatment of granuloma annulare. 2011 Apr; 27(2): 81-84. Doi: 10.1111/j.1600-0781.2011.00574.x
- 8. Rathod DG, Muneer H, Masood S. Phototherapy. 2021 Jul 20. In: StatPearls [Internet]. Treasure Island (FL): StatPearls Publishing; 2021 Jan; PMID: 33085287.