ACCEPTED 19TH SEP 13

ONLINE CASE REPORT

Pregnancy in the Rudimentary Uterine Horn

Case report of an unusual presentation

*Qamariya Ambusaidi and Chitra Jha

عرض لحالة نادرة لحمل في قرن رحم غير مكتمل النمو

قمرية أمبو سعيدية و شتراحها

الملخص: يعد الرحم أحادي القرن والرحم ذو القرن غير المكتمل من حالات تشوهات الرحم الخلقية التي تحدث نتيجة النمو غير المكتمل لقنوات مولر. إن الحمل في قرن الرحم غير مكتمل النمو من الحالات النادرة التي إذا لم يتم تشخيصها في الوقت المناسب فإنها قد تؤدي إلى نتائج وخيمة تؤثر على حياة المريضة عند انفجارها و تمزقها. معدل حدوث الحمل في الرحم أحادي القرن والرحم ذي القرن غير المكتمل يقدر ب 1 في كل 100,000 إلى 140,000 حمل. العلاج الشائع هو الاستنصال الجراحي للقرن. في هذا المقال تعرض حالة لمريضة في الأسبوع الثالث و العشرين من حملها الثاني جاءت للمستشفى بعد وفاة الجنين. فشل إجراءات تحريض المخاض أثار الشك في إمكانية وجود الحمل في مكان غير طبيعي و هو ما أكده التصوير بالرنين المغناطيسي. لقد خضعت المريضة لعملية جراحية لإزالة قرن الرحم غير المكتمل النمو. هذه الحالة تسلط الضوء عل أهمية الفحص الدقيق بأشعة الموجات الصوتية في بدايات الحمل للكشف المبكر عن حالات تشوهات الرحم.

مفتاح الكلمات: تشوهات الرحم الخلقية؛ الحمل؛ أشعة الموجات فوق الصوتية؛ التصوير بالرنين المغناطيسي؛ فتح البطن؛ عرض حالة؛ عمان.

ABSTRACT: A unicornuate uterus with a rudimentary horn is a uterine anomaly resulting from the incomplete development of one of the Müllerian ducts and an incomplete fusion with the contralateral side. Pregnancy in a rudimentary horn of the uterus is a rare clinical condition with a reported incidence of 1 in 100,000 to 140,000 pregnancies. Usually the diagnosis is missed and may present as an emergency with haemoperitoneum. The standard treatment is the surgical excision of the horn. A gravida 2, para 1 patient presented at 23 weeks' gestation with fetal demise. Repeated failed attempts at induction of labour raised the suspicion of an abnormally located pregnancy which was confirmed by magnetic resonance imaging. She underwent a laparotomy with right rudimentary horn excision. The final diagnosis of a non-communicating rudimentary horn pregnancy was made intraoperatively and was confirmed by histopathology. This case highlights the importance of an early ultrasound in detecting uterine anomalies and the need for high clinical suspicion.

Keywords: Uterus, abnormalities; Pregnancy; Ultrasonography; Magnetic Resonance Imaging; Laparotomy; Case Report; Oman.

Pregnancy in a rudimentary uterine horn is a rare condition that can lead to a catastrophic outcome when it ruptures. The majority of cases are diagnosed late, after the rupture has occurred. The use of ultrasonography helps clinicians to diagnose uterine malformations earlier, which can then be confirmed by a magnetic resonance image (MRI) or a laparoscopy. The standard treatment for a rudimentary horn pregnancy is surgical excision to prevent complications and recurrence. 1

Case Report

A 24-year-old Omani female presented at 23 weeks' gestation and was referred to the Royal Hospital, Muscat, with a diagnosis of intrauterine

fetal demise, which had been detected on a routine antenatal ultrasound. She reported an absence of fetal movements for the previous two days. There was no history of abdominal pain or vaginal blood loss at any time.

The patient was gravida 2, para 1, with one previous vaginal delivery at term approximately 16 months previously. The third stage had been complicated by a retained placenta which was removed manually under general anaesthesia. There was no significant past medical or surgical history. She had had normal menstrual periods with no history of dysmenorrhoea. Her current second pregnancy had previously been uneventful, with a normal fetal anomaly scan at 20 weeks' gestation.

At admission, the patient's general condition was good and her vital signs were normal. A physical

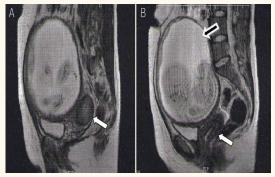

Figure 1 A & B: Magnetic resonance images showing (A) a normal uterus (white arrows) with the pregnancy above and to the right side, and (B) with a thin myometrium all around the pregnancy (black arrow).

examination of the abdomen revealed a relaxed, non-tender uterus palpable to the level of the umbilicus. A transabdominal ultrasound showed a single, non-viable, intrauterine fetus with fetal parameters corresponding to 22 weeks' gestation. The amniotic fluid was normal and the placenta was posterior in the upper segment. She was diagnosed with an intrauterine fetal death and the decision was made to induce labour. A complete blood count and coagulation profile were normal. Her blood group was B positive with negative antibody screening. She was screened for TORCH infections (toxoplasmosis, other [syphilis, varicella-zoster and parvovirus B19], rubella, cytomegalovirus and herpes) and was negative for immunoglobulin M antibodies.

A medical induction of labour with misoprostol was attempted. There was no response to the full course of 400 µg of misoprostol given vaginally every four hours for a maximum of five doses. The patient experienced uterine irritability, with minimal vaginal spotting but no cervical changes. A second course of misoprostol was repeated after 48 hours, but with no success. An abdominal ultrasound was repeated and a transvaginal ultrasound was also done. This showed a normal cervix leading to a small, normal, empty uterus just above it. The non-viable pregnancy was seen above and on the right of the uterus. Pregnancy in a rudimentary horn of the uterus was suspected with a differential diagnosis of an abdominal pregnancy. An MRI of the pelvis confirmed the diagnosis of pregnancy in the rudimentary horn of the uterus, as normal myometrial tissue was seen around the fetus; however, pregnancy in one horn of a bicornuate uterus could not be definitively excluded [Figure 1].

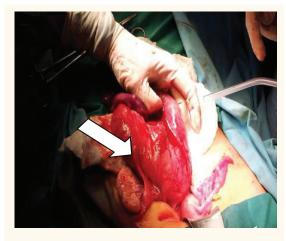

Figure 2: The uterus was exteriorised after the delivery of the fetus. The image shows the right pregnant rudimentary uterine horn (white arrow). As this image was taken after delivering the fetus, the umbilical cord can be seen emerging from the incision.

The patient underwent a laparotomy through a midline infra-umbilical incision. The findings included a normal uterus with a normal ovary and fallopian tube on the left side. The pregnancy was in a rudimentary horn on the right side, with a normal ovary and fallopian tube attached to it.

The horn was connected to the uterus just above the cervix by a thick fibrous band. A small incision was made over the pregnant horn and a dead female fetus weighing 450 g was delivered. The horn was then excised, along with the right fallopian tube. The patient lost 200 ml of blood [Figures 2 and 3].

The post-operative period was uneventful and the patient was discharged on the fourth day. A histopathology examination confirmed the diagnosis. There was no infiltration of the chorionic

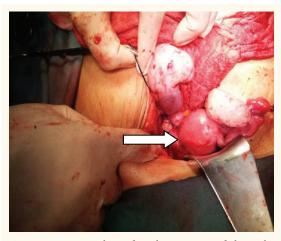

Figure 3: Image taken after the excision of the right rudimentary horn, which was linked by a fibrous band to the uterus (white arrow).

Table 1: Embryological-clinical classification for female genito-urinary malformations

1. Unilateral genito-urinary agenesis or hypoplasia

Cases of unicornuate uterus with contralateral renal agenesis due to agenesis or hypoplasia of an entire urogential ridge.

2. Uterine duplicity (bicornuate or didelphys uterus) with a blind hemivagina (or unilateral cervico-vaginal atresia) and ipsilateral renal agenesis

This includes the Herlyn-Werner-Wunderlich syndrome and there can also be cases of resorption partial of the intervaginal septum.

3. Isolated or common uterine or utero-vaginal

This include the anomalies in the Müllerian development processes (also included in the classification of the American Fertility Society) without other associated anomalies; and also the transverse vaginal septum.

4. Accessory uterine masses with an otherwise normal uterus, and other possible gubernaculum dysfunctions

5. Anomalies of the urogenital sinus

These include cases of imperforated hymen, vesico-vaginal fistulas, persistent urogenital sinus, cloacal anomalies and other external gastrointestinal or urinary anomalies.

6. Malformative combinations

Acién et al., 2011.3 Reproduced with the authors' permission.

villi into the myometrium. An intravenous urogram was done which showed an absent right kidney.

Discussion

Uterine anomalies result from the failure of complete fusion of the Müllerian ducts during embryogenesis. The incidence in the general population is estimated to be 4.3%.1 A unicornuate uterus with a rudimentary horn is the rarest anomaly and results from the failure of one of the Müllerian ducts to develop completely and an incomplete fusion with the contralateral side.²

The incidence of this anomaly is approximately 0.4%. In the majority (83%) of cases, the rudimentary horn is non-communicating.2 The anatomical variations of a rudimentary horn serve as the basis for the classification of a unicornuate uterus by the American Society of Reproductive Medicine (ASRM). Acién et al. performed a systematic review to analyse the classification systems for uterine anomalies and concluded that an embryological clinical classification system seemed to be the most appropriate.3 This paper presents a case from class 1, and would be classified as class IIB according to

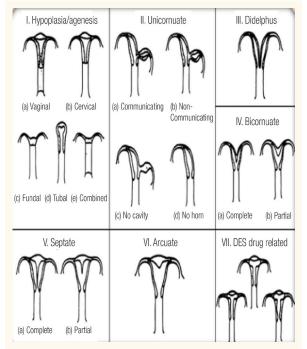

Figure 4: American Society of Reproductive Medicine (ASR) classification of uterine Müllerian anomalies.4 DES = diethylstilbestrol. Reproduced with permission.

the ASRM [Table 1 and Figure 4].

Pregnancy in a rudimentary horn was first described by Mauriceau and Vassal in 1669.5 The reported incidence is 1 in 100,000 to 140,000 pregnancies.⁶ The most accepted explanation is the transperitoneal migration of the sperm cells or a fertilised ovum.^{1,2,6} This explanation was supported by the observation of the corpus luteum in the contralateral ovary. It is extremely uncommon for such cases to result in a viable baby. These cases usually result in the rupture of the horn in the second or third trimester, typically between the 10th and 20th week of gestation, although a rupture has been reported at 34 weeks. 7,8 Only 10% of cases such as these reach term, and the fetal salvage rate is only 2%.6

occurs because rupture of underdevelopment of the myometrium and a dysfunctional endometrium.6 A rudimentary horn pregnancy can be further complicated by placenta percreta due to the poorly developed musculature and the small size of the horn; the reported incidence is 11.9%.6 Placenta percreta can be confirmed by a histopathology examination from as early as seven weeks.9

The key for diagnosis prior to the rupture is a high index of clinical suspicion. A history

of severe dysmenorrhoea may be a clue for diagnosis. However, the rudimentary horn may be underdeveloped and its endometrium nonfunctional, so dysmenorrhoea may be absent. A careful pelvic examination in the first trimester showing a deviated uterus with a palpable adnexal mass should provoke suspicion of a Müllerian anomaly. It can be confirmed by an ultrasound or MRI. Tsafrir et al. suggested the following criteria for diagnosing a pregnancy in the rudimentary horn: (1) a pseudo pattern of asymmetrical bicornuate uterus; (2) absent visual continuity between the cervical canal and the lumen of the pregnant horn, and (3) the presence of myometrial tissue surrounding the gestational sac.^{1,2,10} Ultrasound sensitivity remains only 26%.6 The enlarging horn with the thinned myometrium can obscure the adjacent anatomical structures and the sensitivity further decreases as the gestation progresses. MRI has proven to be a very useful diagnostic tool.

Approximately 38% of patients have coexisting renal abnormalities. Unilateral renal agenesis is most commonly found; this is always ipsilateral with the rudimentary horn. The differential diagnosis includes a tubal, corneal or intrauterine pregnancy in a bicornuate uterus. Ultrasonographical features may help to reach diagnosis, as in the following examples. A tubal pregnancy will not show a ring of the myometrium surrounding the gestational sac. A variation in the thickness of the myometrium in two horns and a marked distance between them favour the diagnosis of a rudimentary horn pregnancy. The continuity between the endometrium lining the gestational sac and the other uterine horn is typical for a pregnancy in a bicornuate uterus. The

In this case, despite the patient's earlier ultrasound, the diagnosis was initially missed probably due to the advanced gestational age and a lack of clinical suspicion. It was only when the patient failed to respond to repeated attempts to induce labour that an abnormal pregnancy was suspected. The use of misoprostol to terminate a pregnancy in such a case can lead to the rupture of the horn. The MRI was helpful in making the diagnosis of a uterine malformation, although the exact diagnosis and type of attachment was established only by a laparotomy.

Immediate surgery is recommended whenever a diagnosis of a pregnancy in the rudimentary horn is made. The traditional treatment is a laparotomy and the surgical removal of the pregnant horn to prevent rupture and recurrent rudimentary horn pregnancies. In recent years, several cases have been treated successfully by laparoscopies using various techniques. Some authors have described systemic methotrexate administration or feticide with intracardiac potassium chloride as alternatives or adjuncts to surgery in early gestation. Conservative management, until viability is established, has been advocated in selected cases with large myometrial masses. Emergency surgery can be performed at any time. In all such cases, the patient should be informed of the risks of the condition as well as their management options.

Conclusion

Despite advances in ultrasound technology, the antenatal diagnosis of a rudimentary horn pregnancy remains difficult for inexperienced physicians. A high index of clinical suspicion for uterine malformations early in the gestation can reduce the mortality rate, along with early intervention. When a rudimentary horn pregnancy is diagnosed, the excision of the horn with ipsilateral salpingectomy is the recommended surgical treatment for the best prognosis. This case highlights the need for high clinical suspicion of this rare condition.

DECLARATION

Written informed consent was obtained from the patient and her husband for the publication of this report, along with the MRI images and photographs.

References

- Buntugu K, Ntumy M, Ameh E, Obed S. Rudimentary horn pregnancy: Pre-rupture diagnosis and management. Ghana Med J 2008; 42:92–4.
- Okonta PI, Abedi H, Ajuyah C, Omo-Aghoja L. Pregnancy in a noncommunicating rudimentary horn of a unicornuate uterus: A case report. Cases J 2009; 2:6624.
- Acién P, Acién MI. The history of female genital tract malformation classifications and proposal of an updated system. Hum Reprod Update 2011: 17:693–705.
- American Fertility Society. The American Fertility Society classifications of adnexal adhesions, distal tubal occlusion, tubal occlusion secondary to tubal ligation, tubal pregnancies, müllerian anomalies and intrauterine adhesions. Fertil Steril 1988; 49:944–55.
- Latto D, Norman R. Pregnancy in a rudimentary horn of a bicoruate uterus. Br Med J 1950; 2:926–7.

- Jain R, Gami N, Puri M, Trivedi SS. A rare case of intact rudimentary horn pregnancy presenting as hemoperitoneum. J Hum Reprod Sci 2010; 3:113-5.
- Sönmezer M, Taskin S, Atabekoğlu C, Güngör R, Unlü C. Laparoscopic management of rudimentary uterine horn pregnancy: Case report and literature review. JSLS 2006; 10:396-9.
- Açmaz G, Tayyar A, Öner G, Tayyar M. Live birth in an unruptured communicating rudimentary horn pregnancy at 32 weeks: Case report. Med J Bakirköy 2008; 4:170–2.
- Henriet E, Roman H, Zanati J, Lebreton B, Sabourin JC, Loic M. Pregnant noncommunicating rudimentary uterine horn with placenta percreta. JSLS 2008; 12:101-3.
- Tsafrir A, Rojansky N, Sela HY, Gomori JM. Rudimentary horn pregnancy: First trimester prerupture sonographic diagnosis and confirmation by magnetic resonance imaging. J Ultrasound Med 2005; 24:219-23.
- 11. Park JK, Dominguez CE. Combined medical and surgical management of rudimentary uterine horn pregnancy. JSLS 2007; 11:119-22.